Axial Image



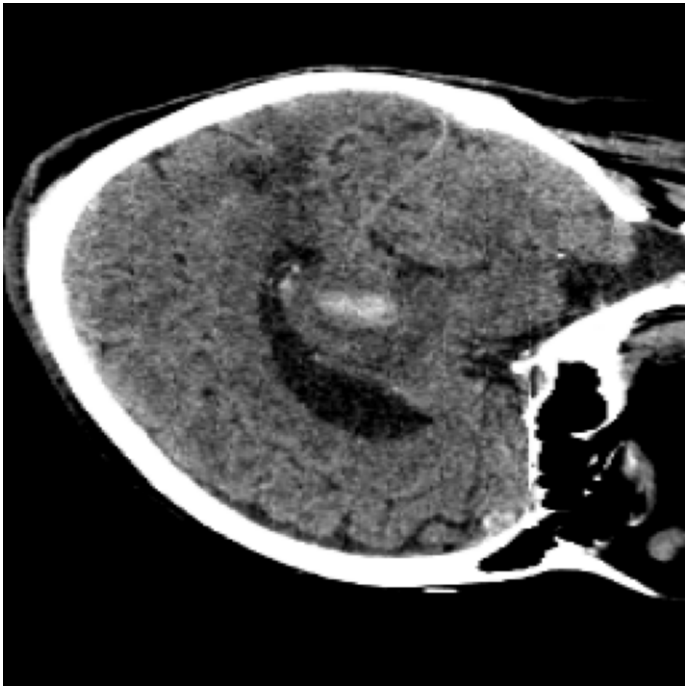

Axial Ground Truth



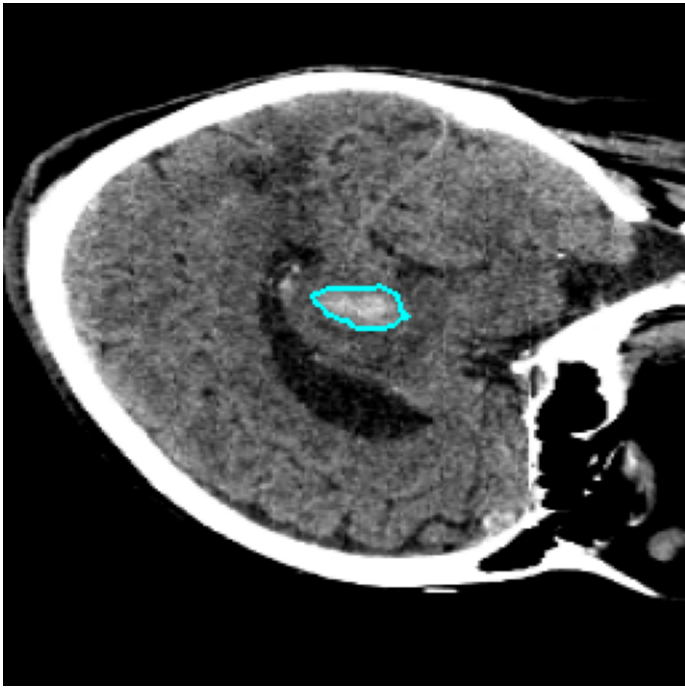

Axial Eval Composite

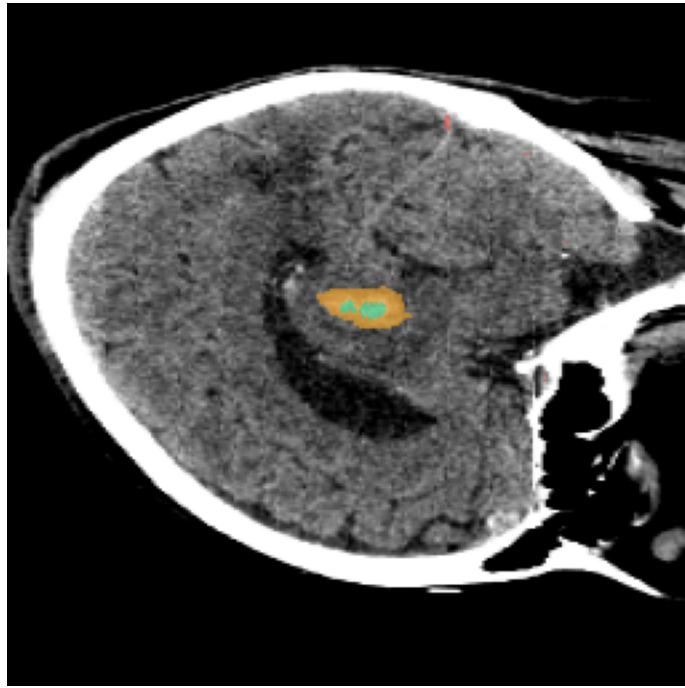

Patient: CQ500_0001
Dice: 0.1532 | IoU: 0.0829
Prec: 0.3875 | Rec: 0.0954 | Spec: 0.9999
TP: 155 | FP: 245 | FN: 1469 | TN: 4192435
GT Vol: 1624 | Pred Vol: 400
Over-seg: +15.1% | Under-seg: -90.5%

Diagnosis:
Severe under-segmentation; missed significant
hemorrhage portions.

True Positive (TP)
False Positive (FP)
False Negative (FN)
Ground Truth

Coronal Image



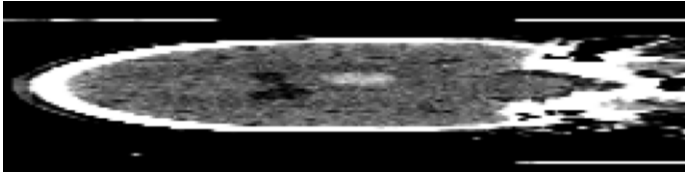

Coronal Ground Truth



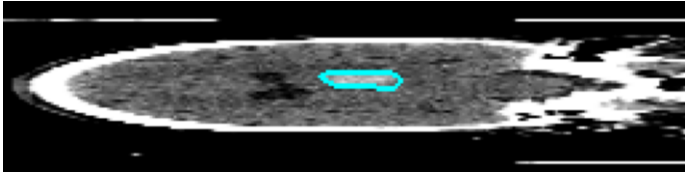

Coronal Eval Composite



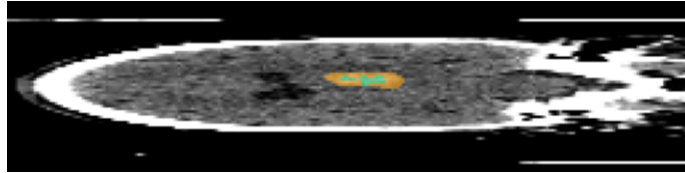

Sagittal Image



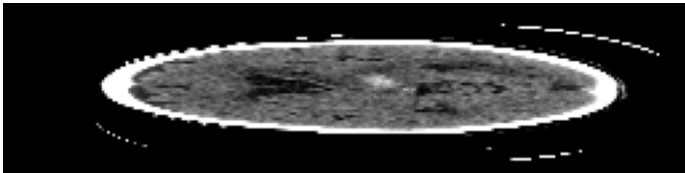

Sagittal Ground Truth



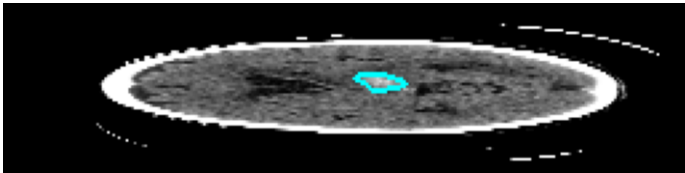

Sagittal Eval Composite

