

Axial Image



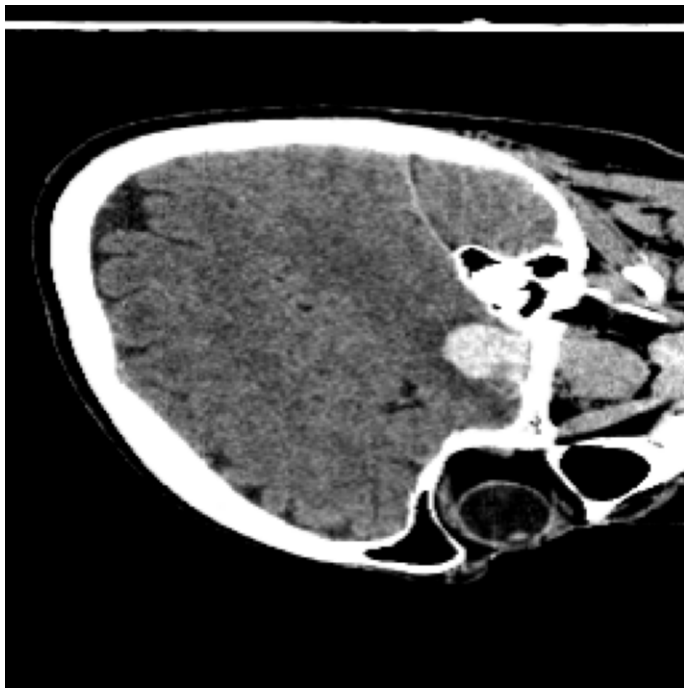

Axial Ground Truth



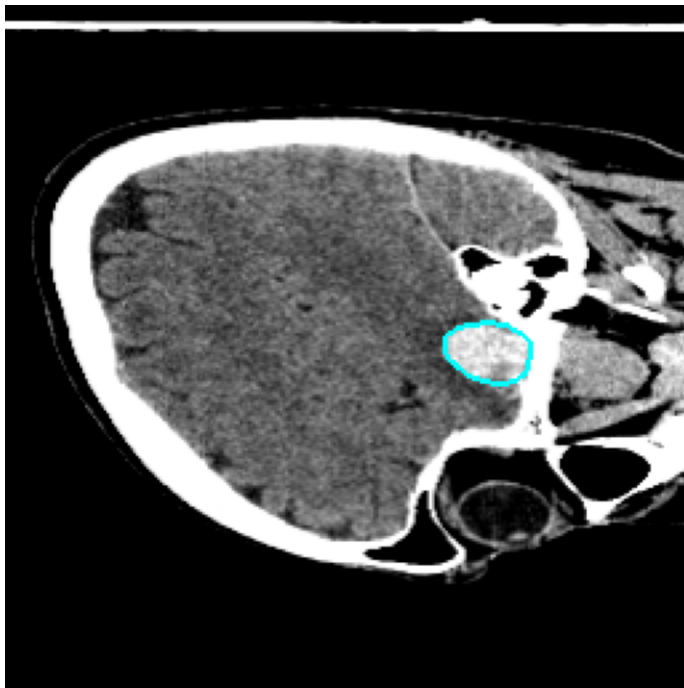

Axial Eval Composite



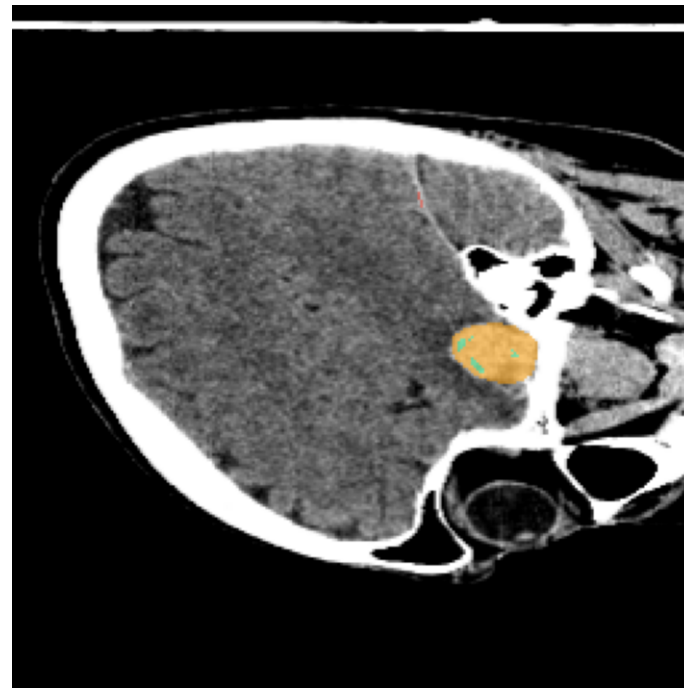

Patient: CQ500_0003

Dice: 0.0309 | IoU: 0.0157

Prec: 0.0631 | Rec: 0.0205 | Spec: 0.9999

TP: 39 | FP: 579 | FN: 1868 | TN: 4191818

GT Vol: 1907 | Pred Vol: 618

Over-seg: +30.4% | Under-seg: -98.0%

Diagnosis:

Severe under-segmentation; missed significant hemorrhage portions.

True Positive (TP)
False Positive (FP)
False Negative (FN)
Ground Truth

Coronal Image



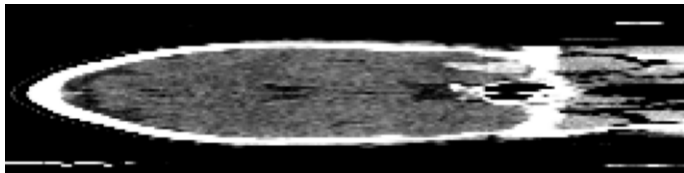

Coronal Ground Truth



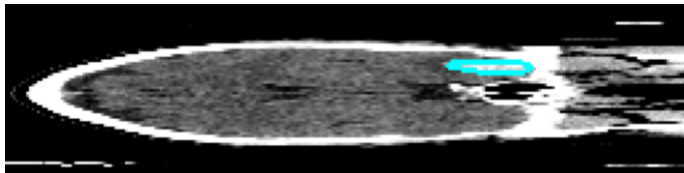

Coronal Eval Composite



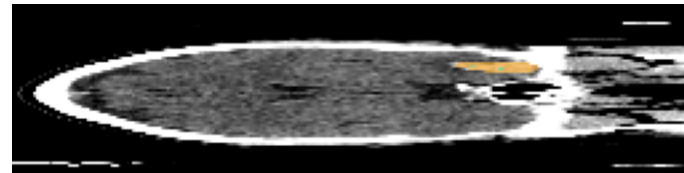

Sagittal Image



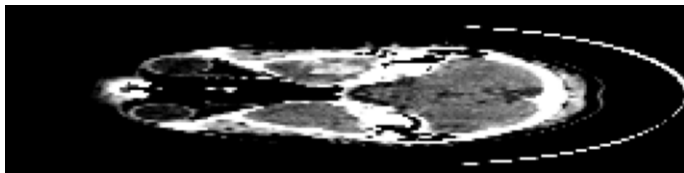

Sagittal Ground Truth



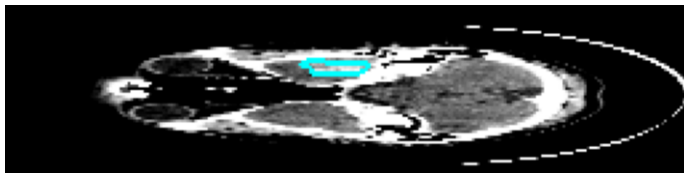

Sagittal Eval Composite

