Axial Image



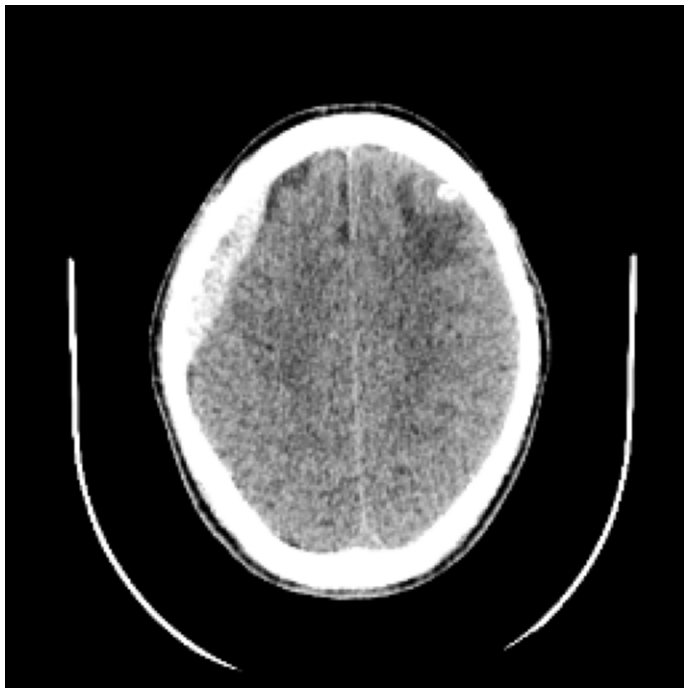

Axial Ground Truth



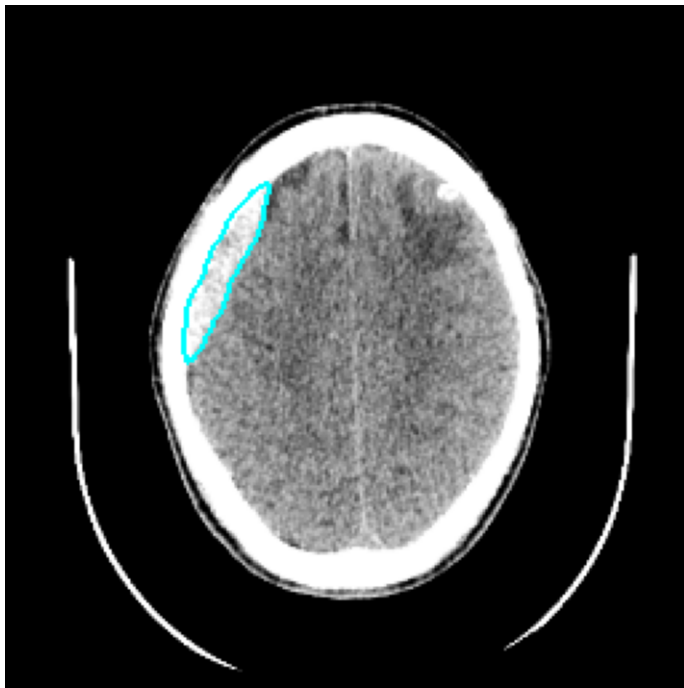

Axial Eval Composite



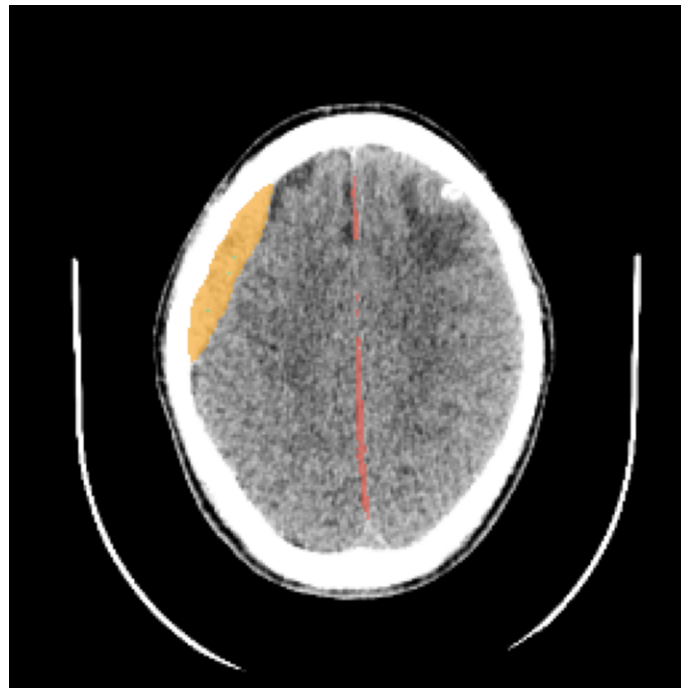

Patient: CQ500_0006
Dice: 0.0757 | IoU: 0.0393
Prec: 0.0809 | Rec: 0.0711 | Spec: 0.9988
TP: 432 | FP: 4907 | FN: 5643 | TN: 4183322
GT Vol: 6075 | Pred Vol: 5339
Over-seg: +80.8% | Under-seg: -92.9%

Diagnosis:
Severe under-segmentation; missed significant
hemorrhage portions.

True Positive (TP)
False Positive (FP)
False Negative (FN)
Ground Truth

Coronal Image



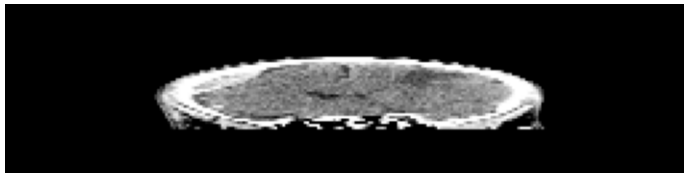

Coronal Ground Truth



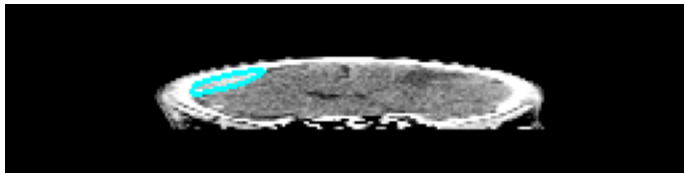

Coronal Eval Composite



Sagittal Image



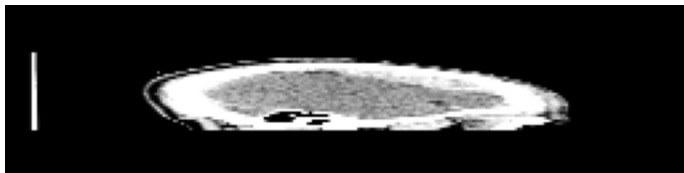

Sagittal Ground Truth



Sagittal Eval Composite

