Axial Image



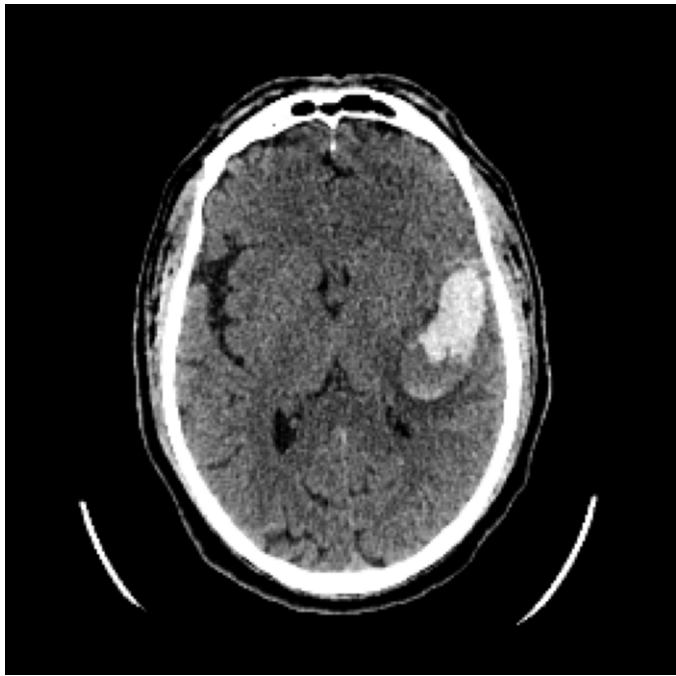

Axial Ground Truth



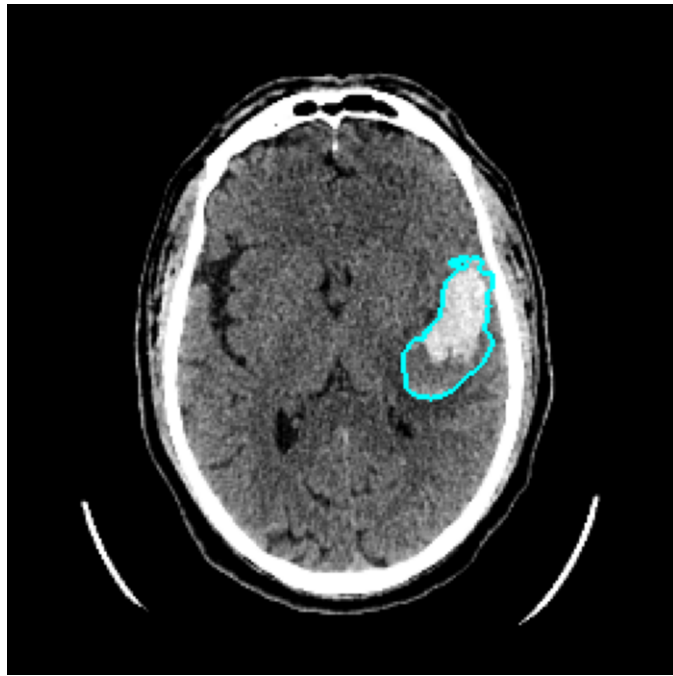

Axial Eval Composite

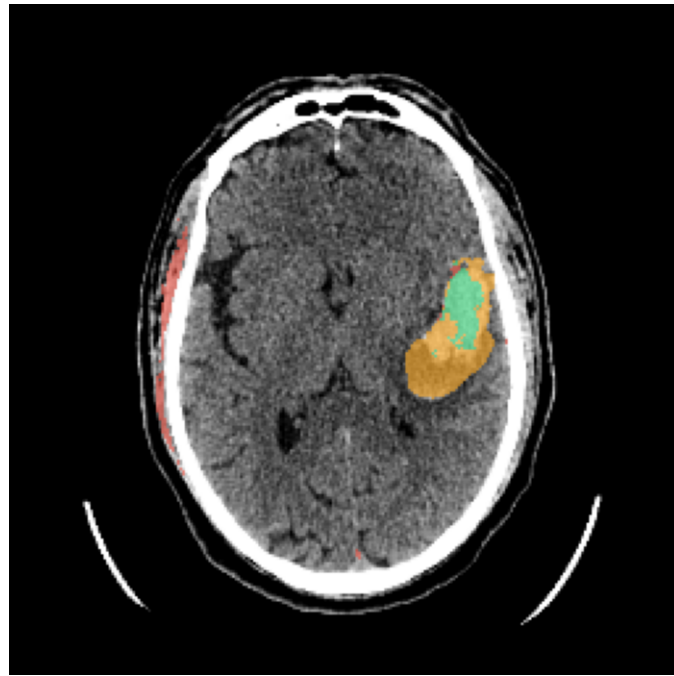

Patient: CQ500_0009
Dice: 0.2155 | $\bar{IoU}$: 0.1208
Prec: 0.1703 | Rec: 0.2935 | Spec: 0.9985
TP: 1247 | FP: 6076 | FN: 3002 | TN: 4183979
GT Vol: 4249 | Pred Vol: 7323
Over-seg: +143.0% | Under-seg: -70.7%

Diagnosis:
Severe over-segmentation; spurious false-positive clusters present.

True Positive (TP)
False Positive (FP)
False Negative (FN)
Ground Truth

Coronal Image



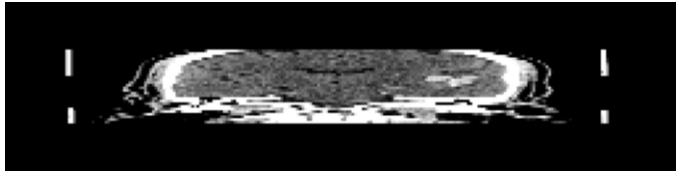

Coronal Ground Truth



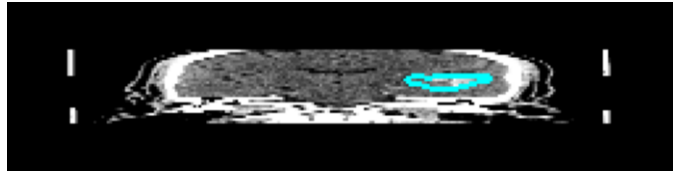

Coronal Eval Composite



Sagittal Image



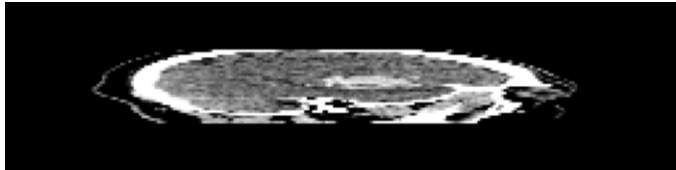

Sagittal Ground Truth



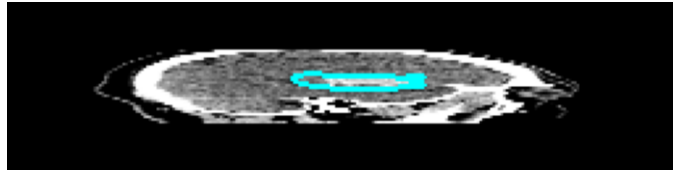

Sagittal Eval Composite

