

Axial Image



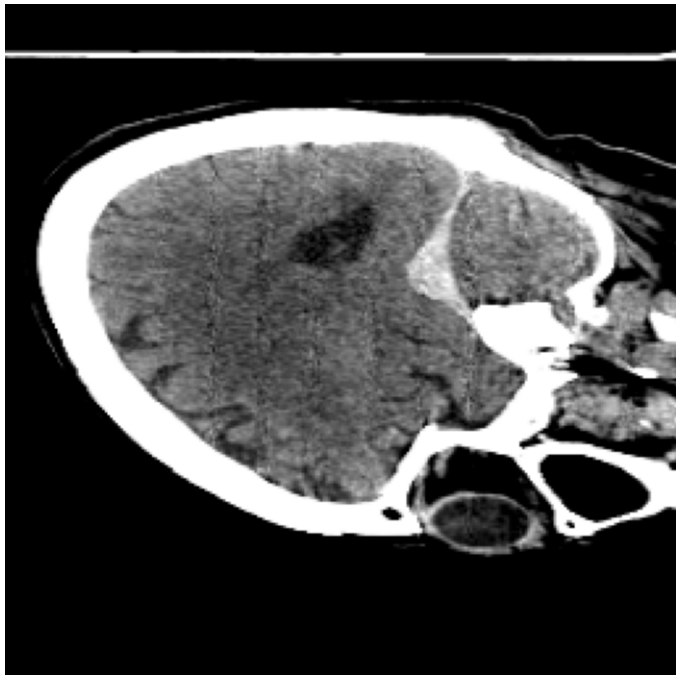

Axial Ground Truth



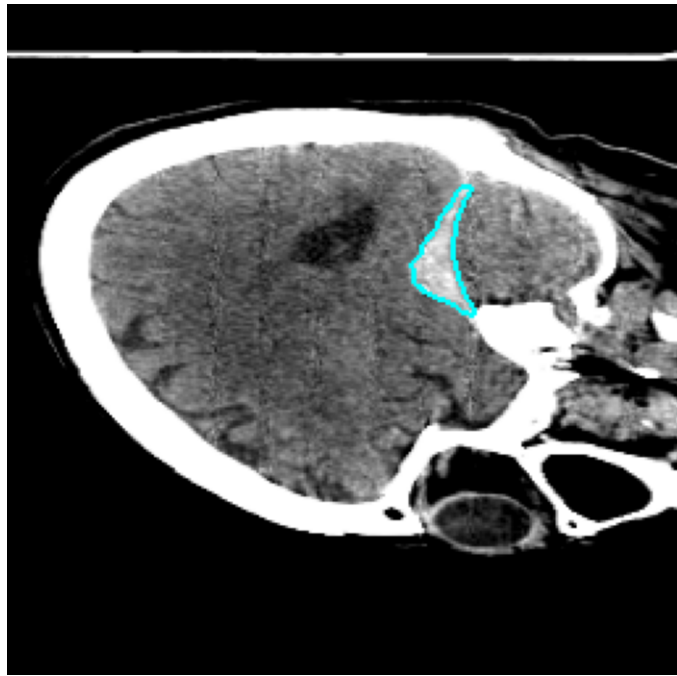

Axial Eval Composite

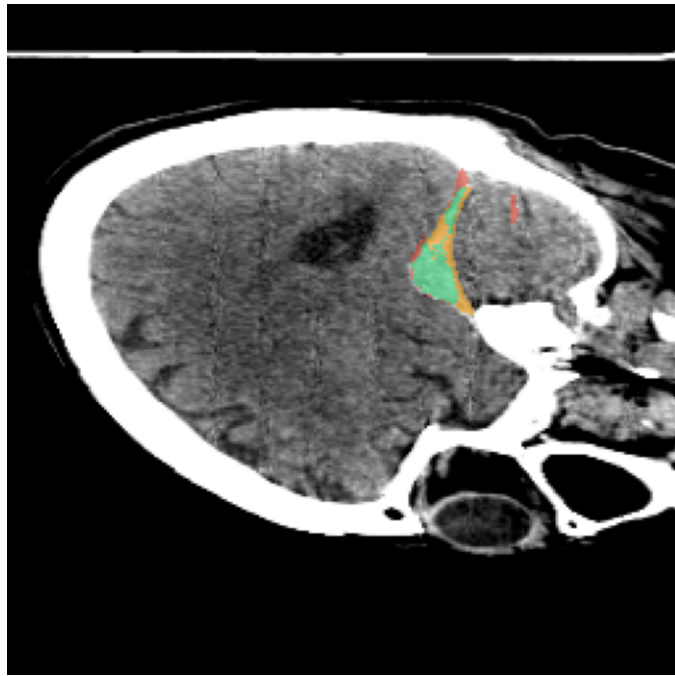

Patient: CQ500_0010
Dice: 0.4235 | $\bar{\text{IoU}}$: 0.2687
Prec: 0.3764 | Rec: 0.4843 | Spec: 0.9995
TP: 1184 | FP: 1962 | FN: 1261 | TN: 4189897
GT Vol: 2445 | Pred Vol: 3146
Over-seg: +80.2% | Under-seg: -51.6%

Diagnosis:
Severe over-segmentation; spurious false-positive clusters present.

True Positive (TP)
False Positive (FP)
False Negative (FN)
Ground Truth

Coronal Image



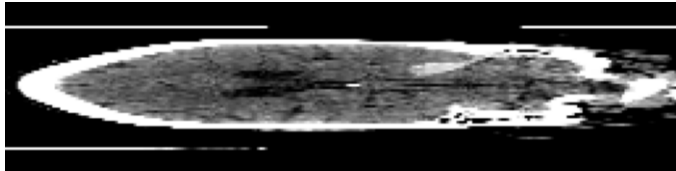

Coronal Ground Truth



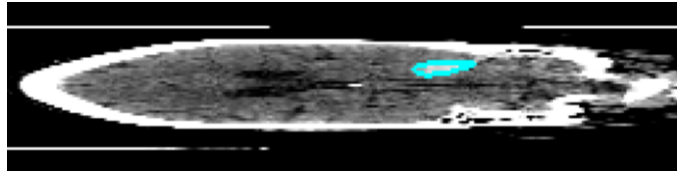

Coronal Eval Composite



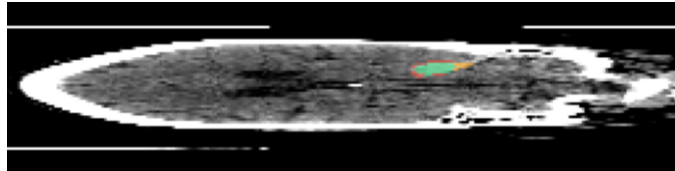

Sagittal Image



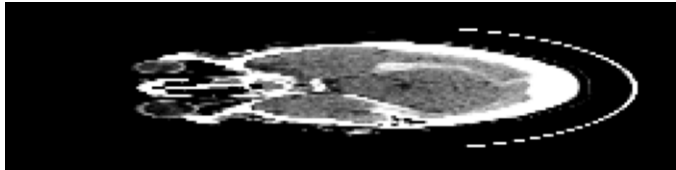

Sagittal Ground Truth



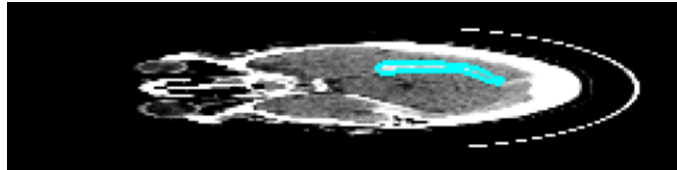

Sagittal Eval Composite

