Axial Image



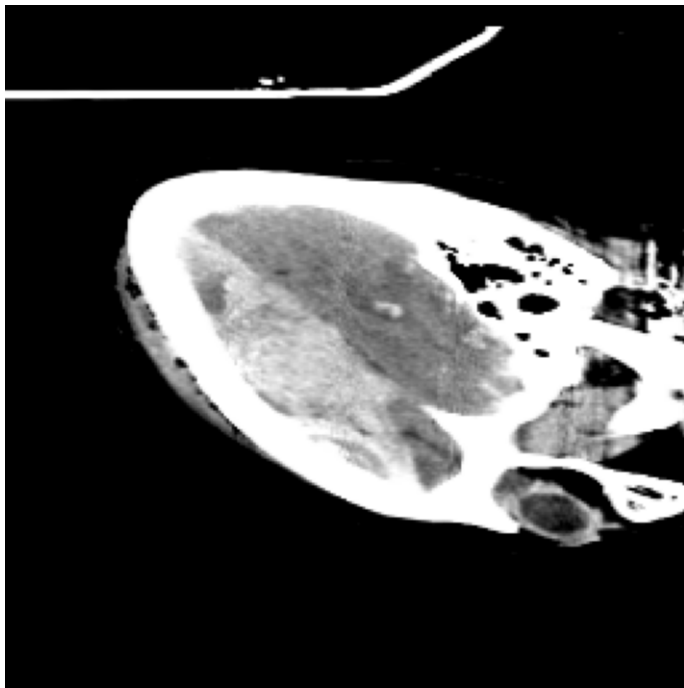

Axial Ground Truth



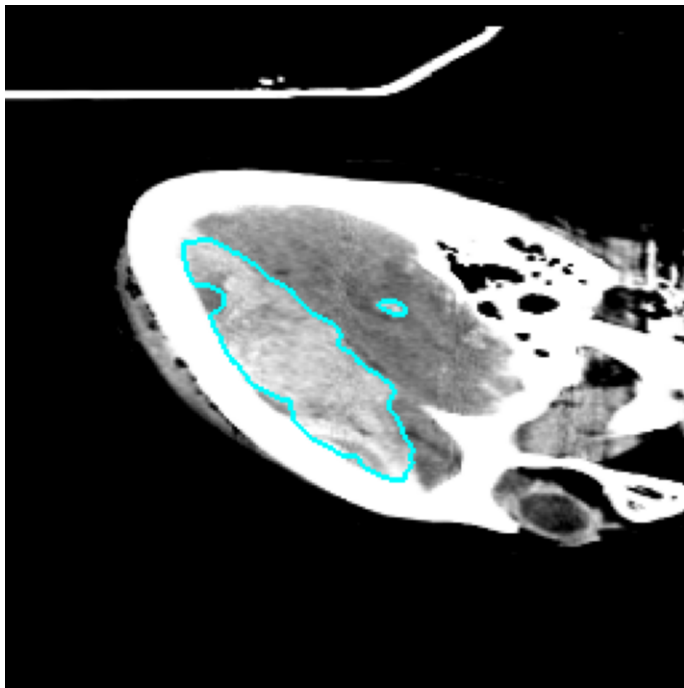

Axial Eval Composite

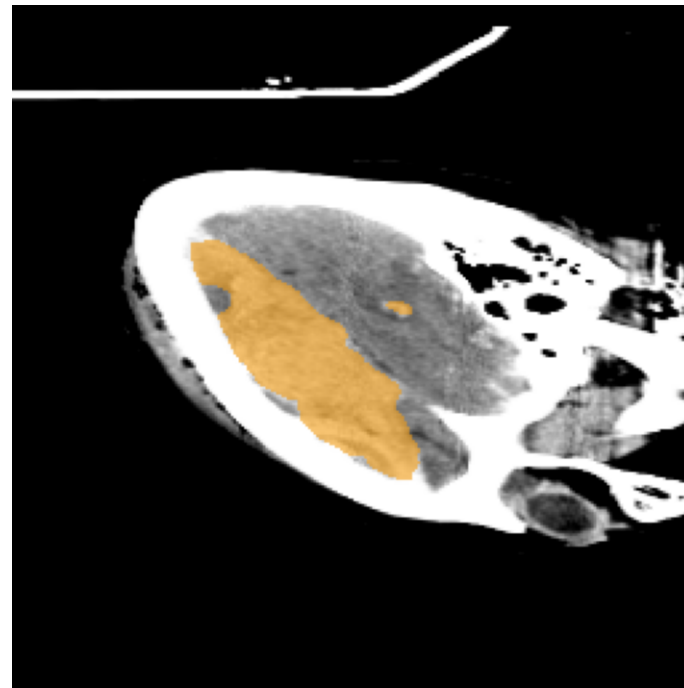

Patient: CQ500_0012
Dice: 0.0000 | IoU: 0.0000
Prec: 0.0000 | Rec: 0.0000 | Spec: 0.9988
TP: 0 | FP: 4816 | FN: 15829 | TN: 4173659
GT Vol: 15829 | Pred Vol: 4816
Over-seg: +30.4% | Under-seg: -100.0%

Diagnosis:
Severe under-segmentation; missed significant
hemorrhage portions.

True Positive (TP)
False Positive (FP)
False Negative (FN)
Ground Truth

Coronal Image



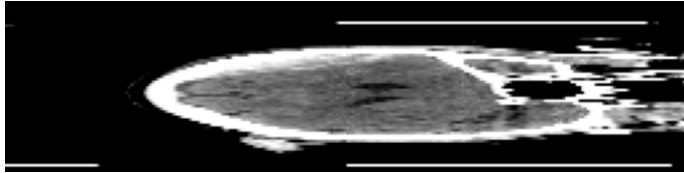

Coronal Ground Truth



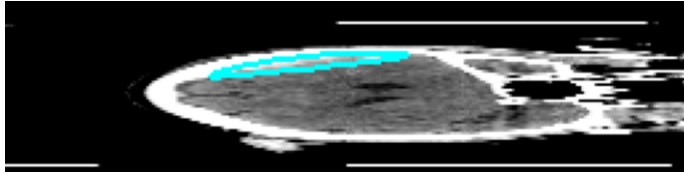

Coronal Eval Composite



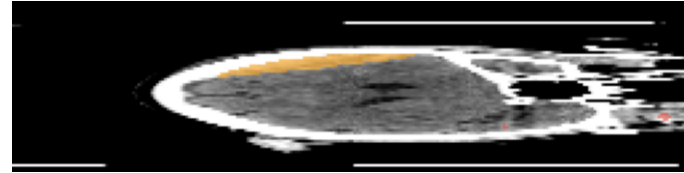

Sagittal Image



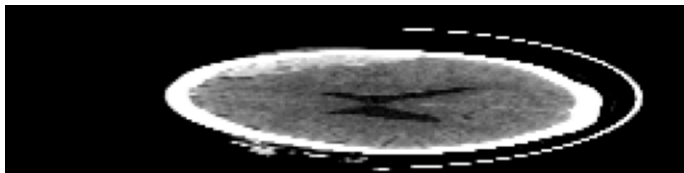

Sagittal Ground Truth



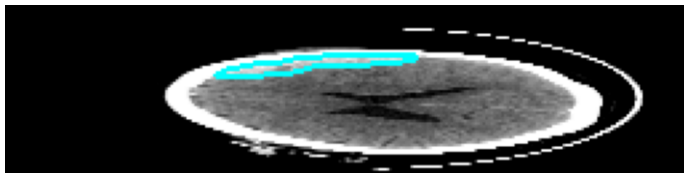

Sagittal Eval Composite

