Axial Image



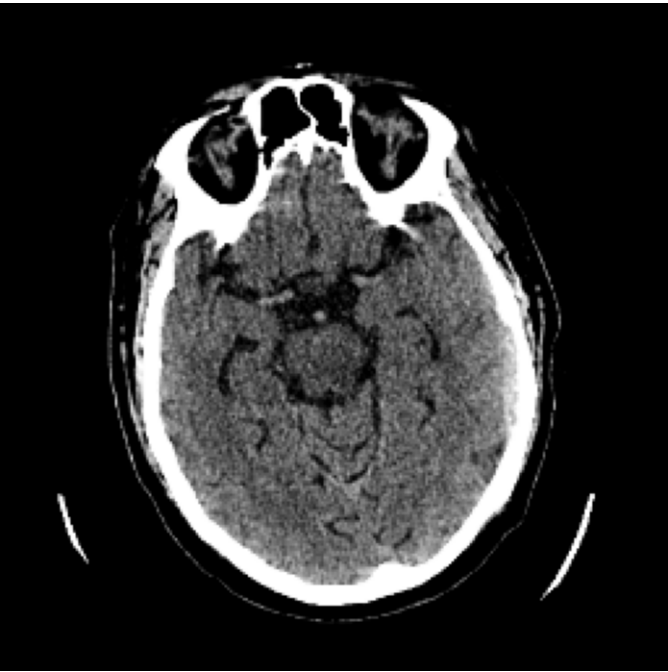

Axial Ground Truth



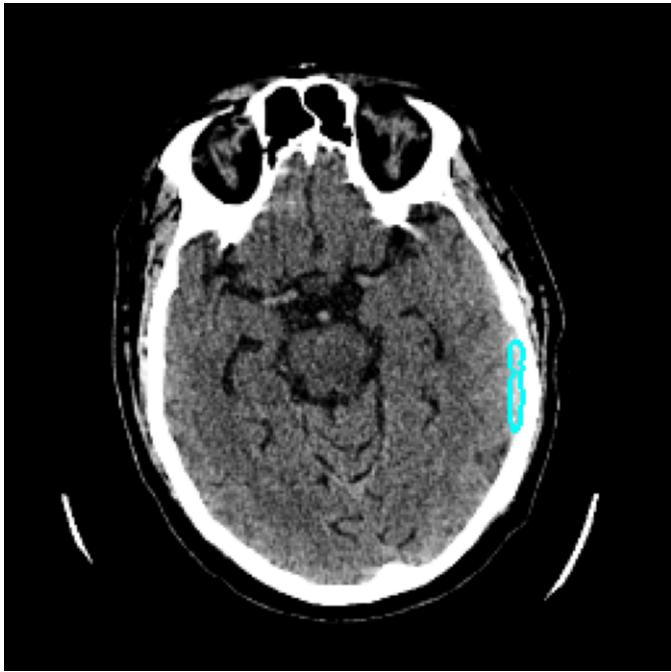

Axial Eval Composite



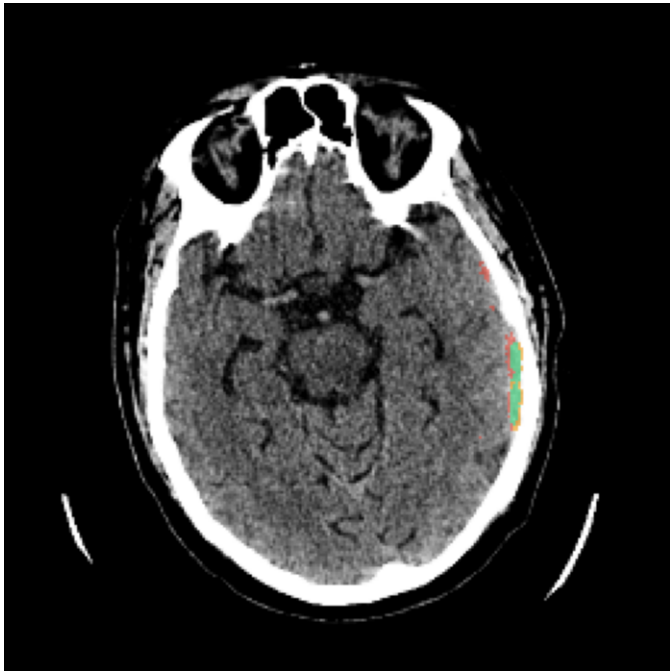

Patient: CQ500_0015
Dice: 0.1524 | IoU: 0.0825
Prec: 0.0869 | Rec: 0.6210 | Spec: 0.9992
TP: 313 | FP: 3290 | FN: 191 | TN: 4190510
GT Vol: 504 | Pred Vol: 3603
Over-seg: +652.8% | Under-seg: -37.9%

Diagnosis:
Model struggled to segment small lesion structure.

- True Positive (TP)
- False Positive (FP)
- False Negative (FN)
- Ground Truth

Coronal Image



Coronal Ground Truth



Coronal Eval Composite



Sagittal Image



Sagittal Ground Truth



Sagittal Eval Composite

