Axial Image



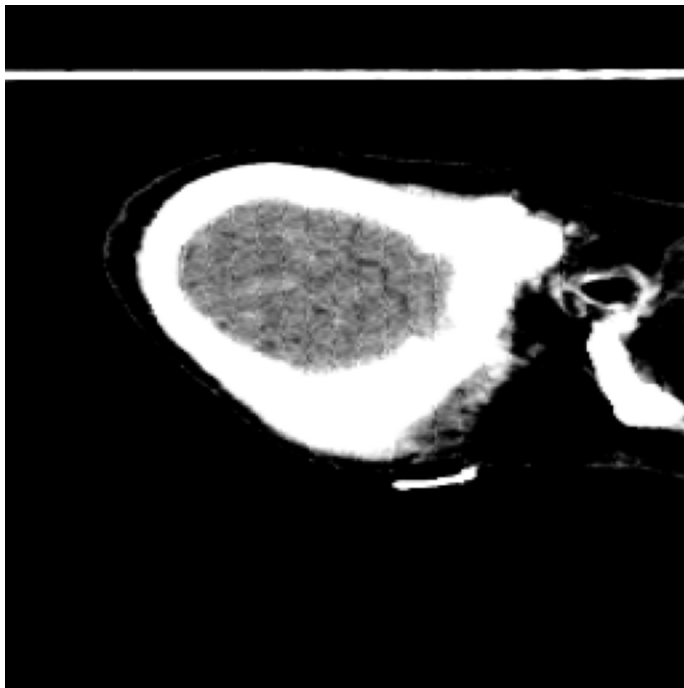

Axial Ground Truth



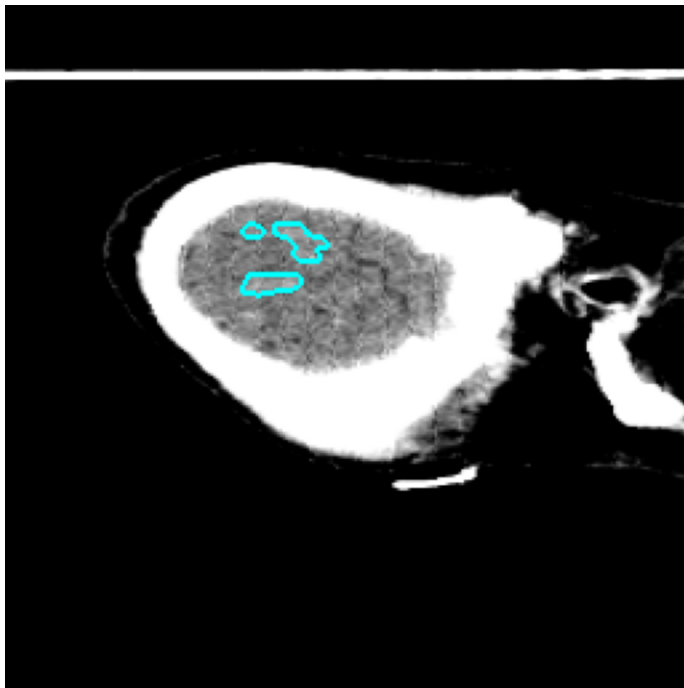

Axial Eval Composite

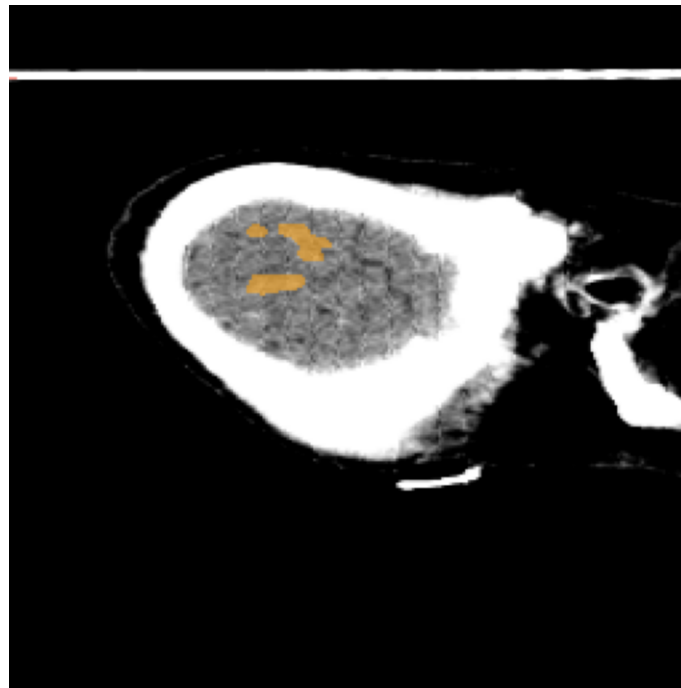

Patient: CQ500_0018
Dice: 0.0016 | IoU: 0.0008
Prec: 0.0045 | Rec: 0.0010 | Spec: 0.9998
TP: 3 | FP: 657 | FN: 3006 | TN: 4190638
GT Vol: 3009 | Pred Vol: 660
Over-seg: +21.8% | Under-seg: -99.9%

Diagnosis:
Severe under-segmentation; missed significant
hemorrhage portions.

True Positive (TP)
False Positive (FP)
False Negative (FN)
Ground Truth

Coronal Image



Coronal Ground Truth



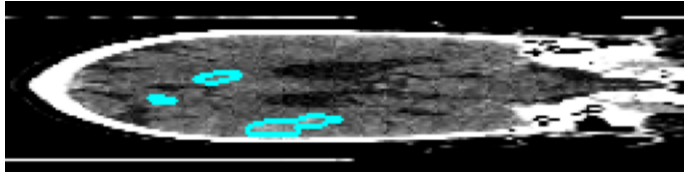

Coronal Eval Composite



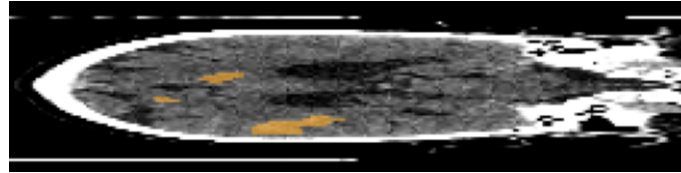

Sagittal Image



Sagittal Ground Truth



Sagittal Eval Composite

