Axial Image



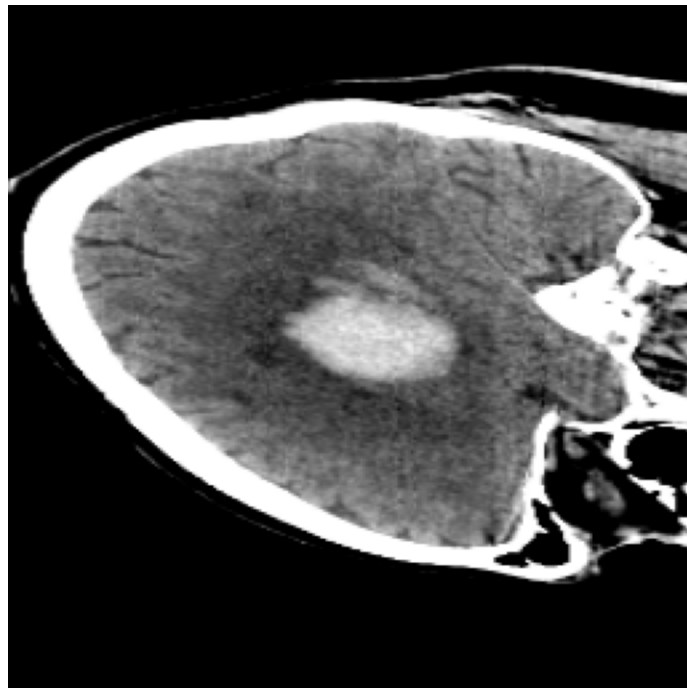

Axial Ground Truth



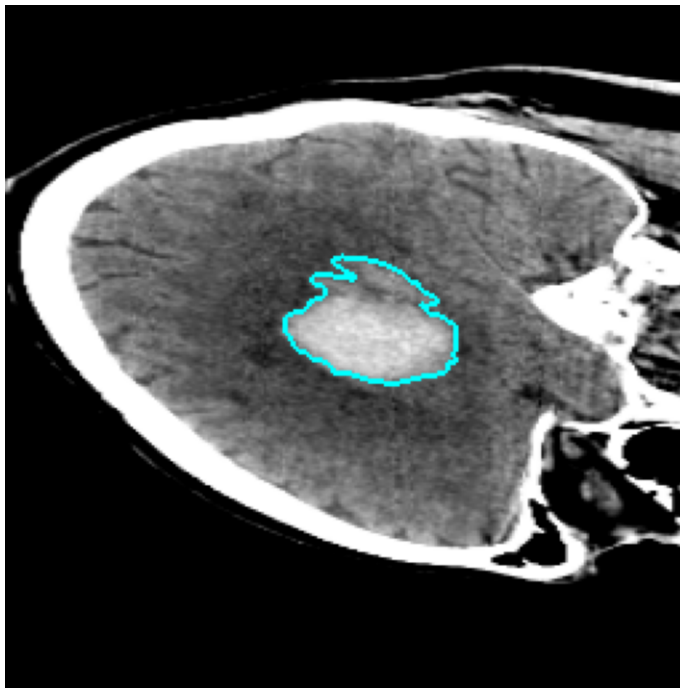

Axial Eval Composite

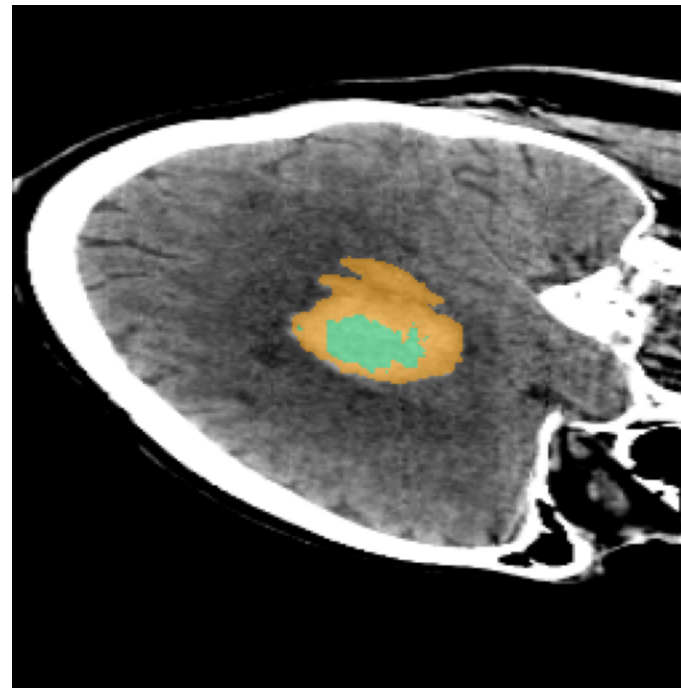

Patient: CQ500_0024
Dice: 0.3333 | IoU: 0.2000
Prec: 0.9742 | Rec: 0.2010 | Spec: 1.0000
TP: 2043 | FP: 54 | FN: 8120 | TN: 4184087
GT Vol: 10163 | Pred Vol: 2097
Over-seg: +0.5% | Under-seg: -79.9%

Diagnosis:
Severe under-segmentation; missed significant hemorrhage portions.

True Positive (TP)
False Positive (FP)
False Negative (FN)
Ground Truth

Coronal Image



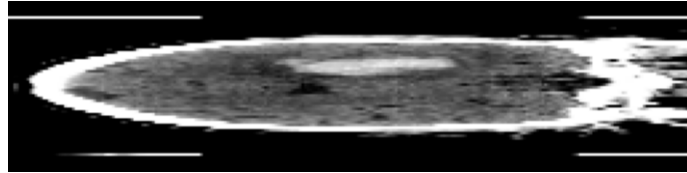

Coronal Ground Truth



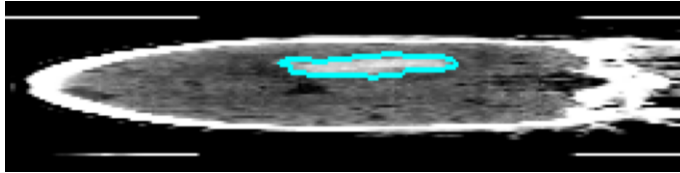

Coronal Eval Composite



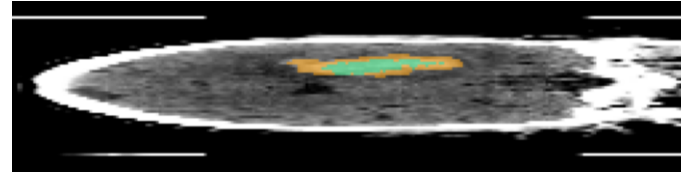

Sagittal Image



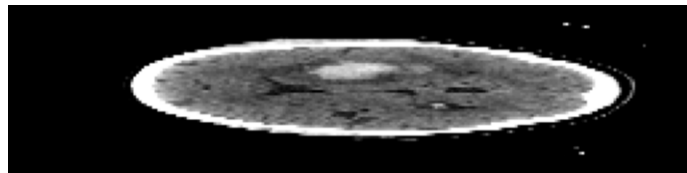

Sagittal Ground Truth



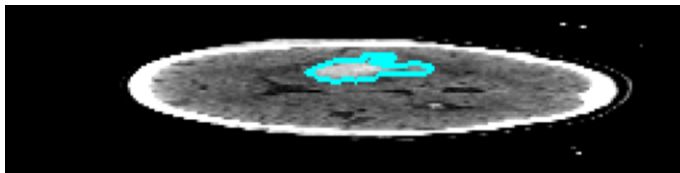

Sagittal Eval Composite

