Axial Image



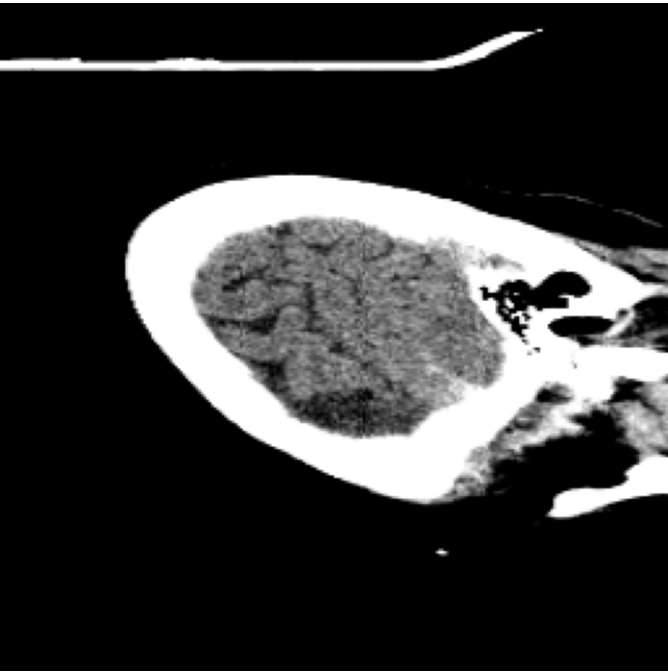

Axial Ground Truth



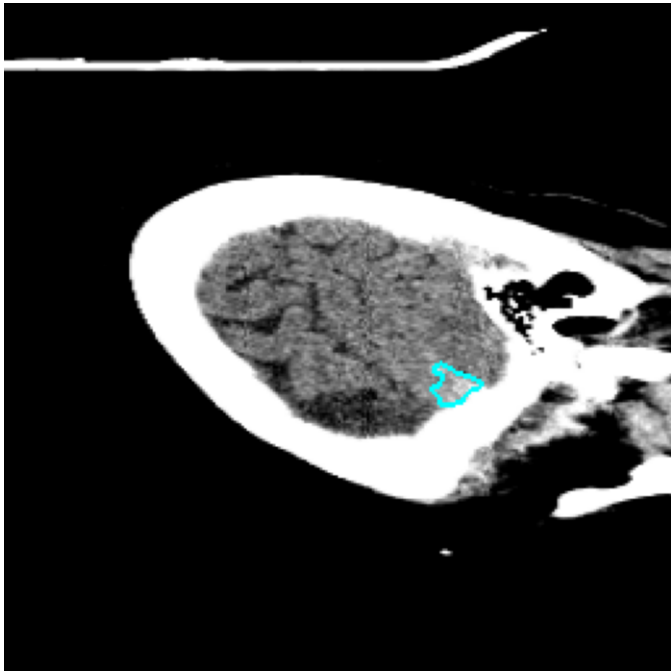

Axial Eval Composite

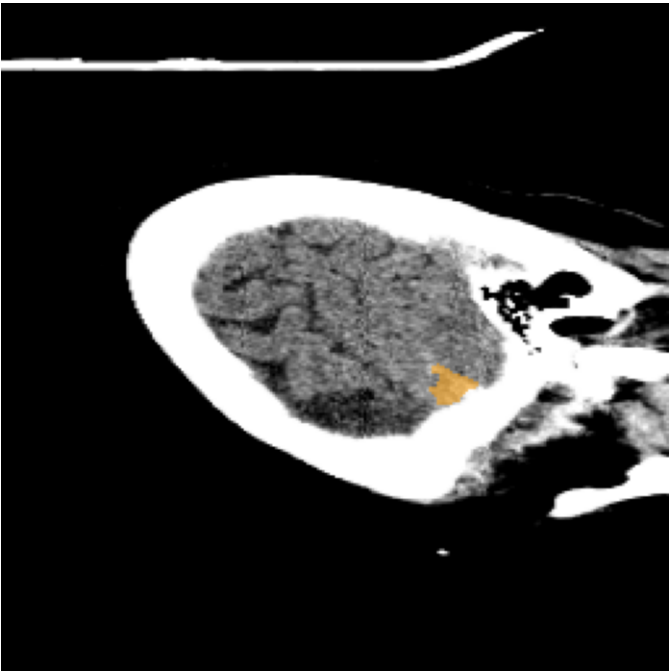

Patient: CQ500_0031
Dice: 0.0000 | $\bar{\text{IoU}}$: 0.0000
Prec: 0.0000 | Rec: 0.0000 | Spec: 1.0000
TP: 0 | FP: 114 | FN: 306 | TN: 4193884
GT Vol: 306 | Pred Vol: 114
Over-seg: +37.3% | Under-seg: -100.0%

Diagnosis:
Model struggled to segment small lesion structure.

- True Positive (TP)
- False Positive (FP)
- False Negative (FN)
- Ground Truth

Coronal Image



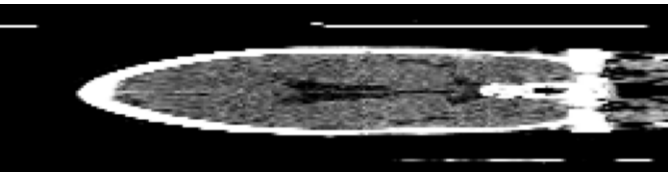

Coronal Ground Truth



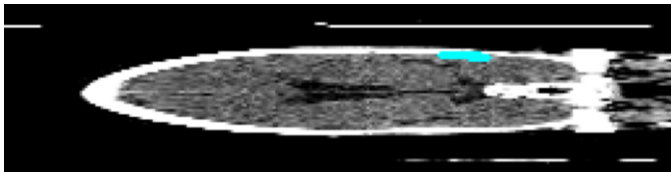

Coronal Eval Composite



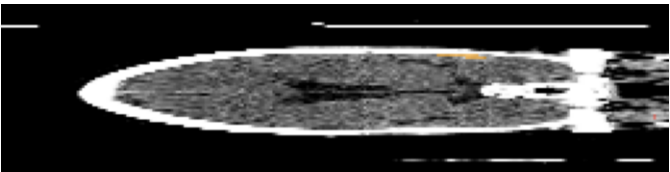

Sagittal Image



Sagittal Ground Truth



Sagittal Eval Composite

