

Axial Image



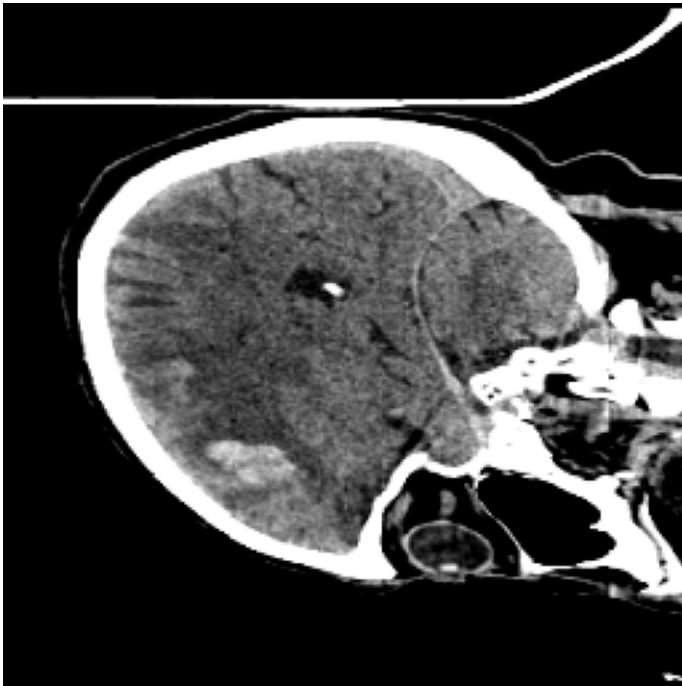

Axial Ground Truth



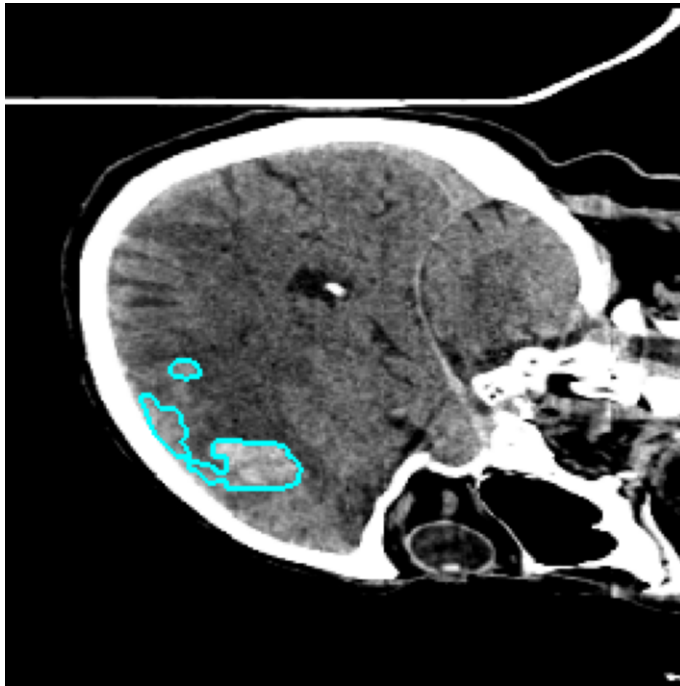

Axial Eval Composite



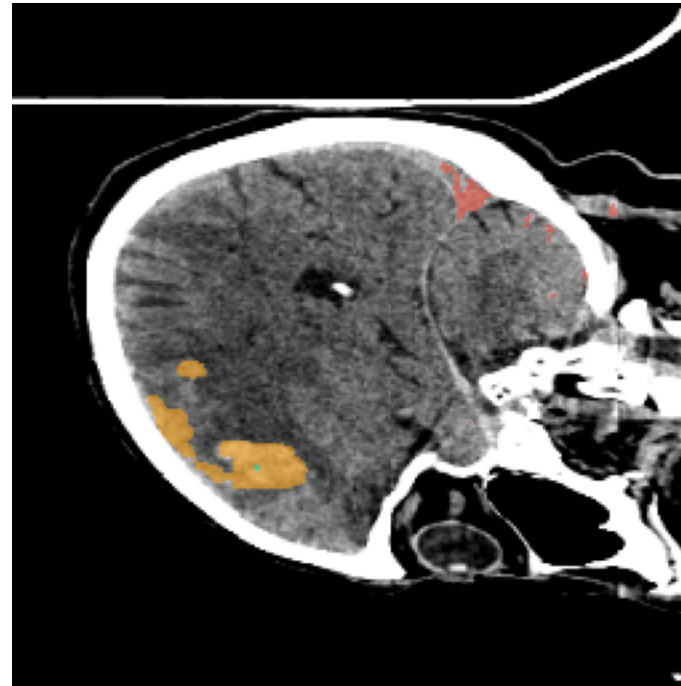

Patient: CQ500_0035
Dice: 0.0129 | IoU: 0.0065
Prec: 0.0191 | Rec: 0.0098 | Spec: 0.9993
TP: 55 | FP: 2832 | FN: 5567 | TN: 4185850
GT Vol: 5622 | Pred Vol: 2887
Over-seg: +50.4% | Under-seg: -99.0%

Diagnosis:
Severe under-segmentation; missed significant
hemorrhage portions.

True Positive (TP)
False Positive (FP)
False Negative (FN)
Ground Truth

Coronal Image



Coronal Ground Truth



Coronal Eval Composite



Sagittal Image



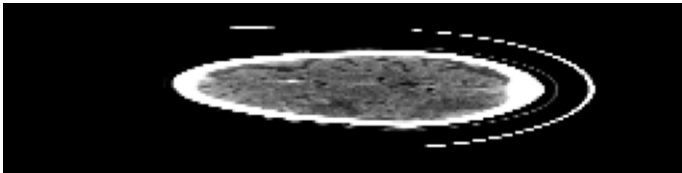

Sagittal Ground Truth



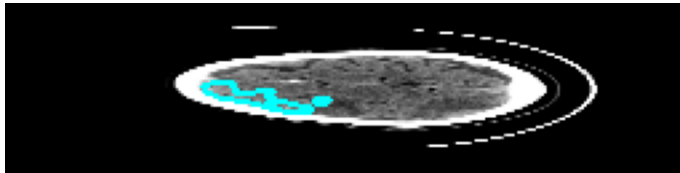

Sagittal Eval Composite

