Axial Image



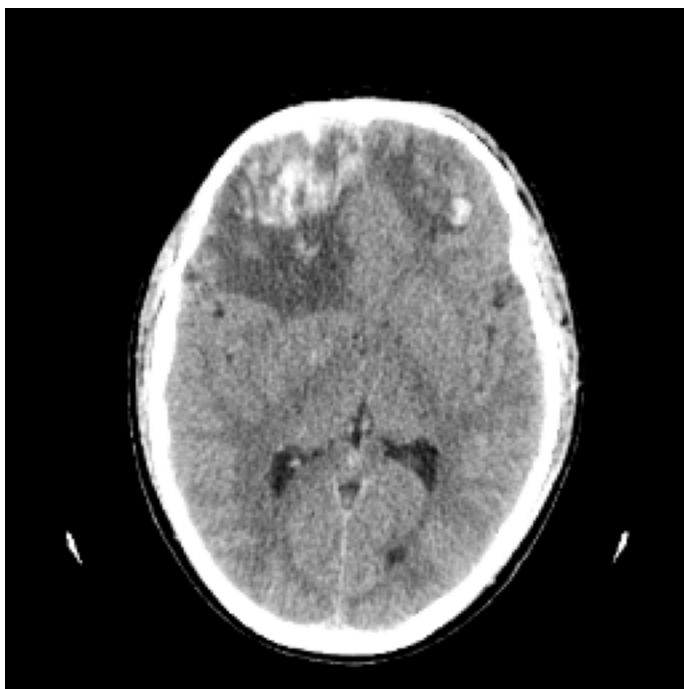

Axial Ground Truth



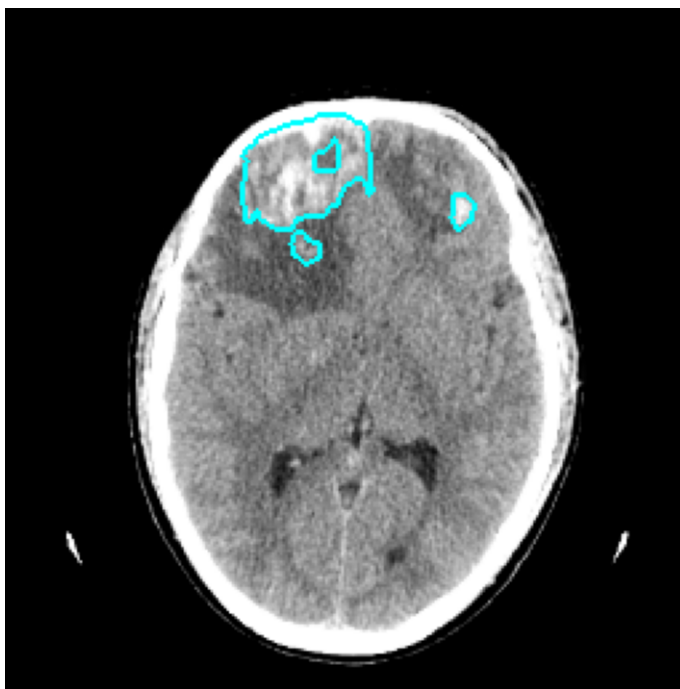

Axial Eval Composite

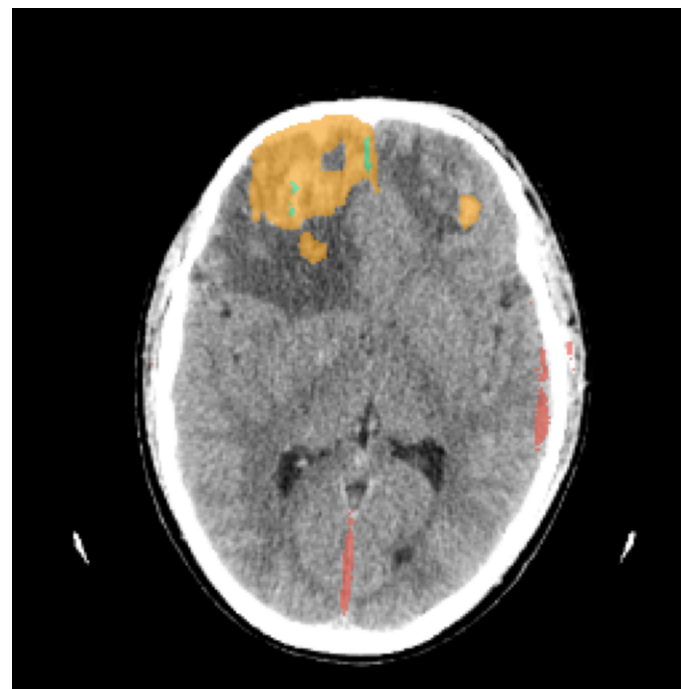

Patient: CQ500_0036
 Dice: 0.0194 | IoU: 0.0098
 Prec: 0.0300 | Rec: 0.0143 | Spec: 0.9989
 TP: 144 | FP: 4655 | FN: 9899 | TN: 4179606
 GT Vol: 10043 | Pred Vol: 4799
 Over-seg: +46.4% | Under-seg: -98.6%

Diagnosis:
 Severe under-segmentation; missed significant hemorrhage portions.

True Positive (TP)
 False Positive (FP)
 False Negative (FN)
 Ground Truth

Coronal Image



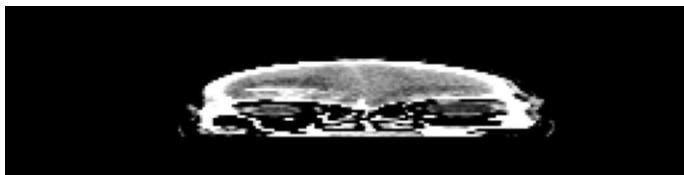

Coronal Ground Truth



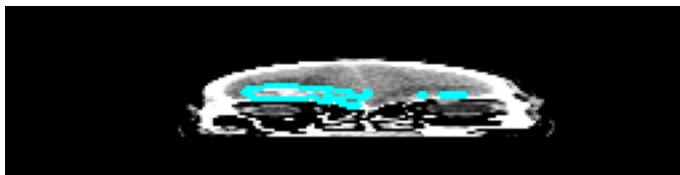

Coronal Eval Composite



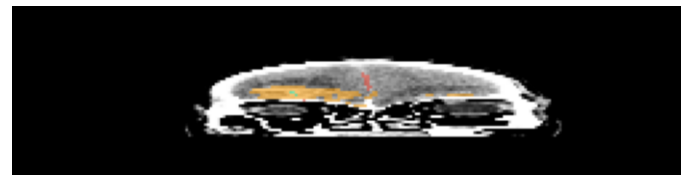

Sagittal Image



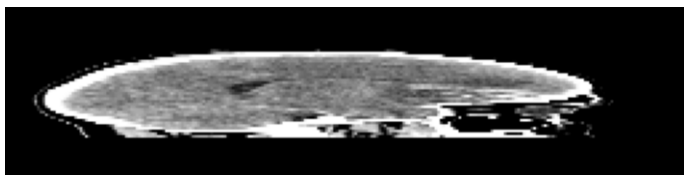

Sagittal Ground Truth



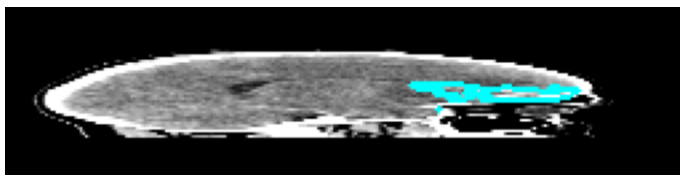

Sagittal Eval Composite

