

Axial Image



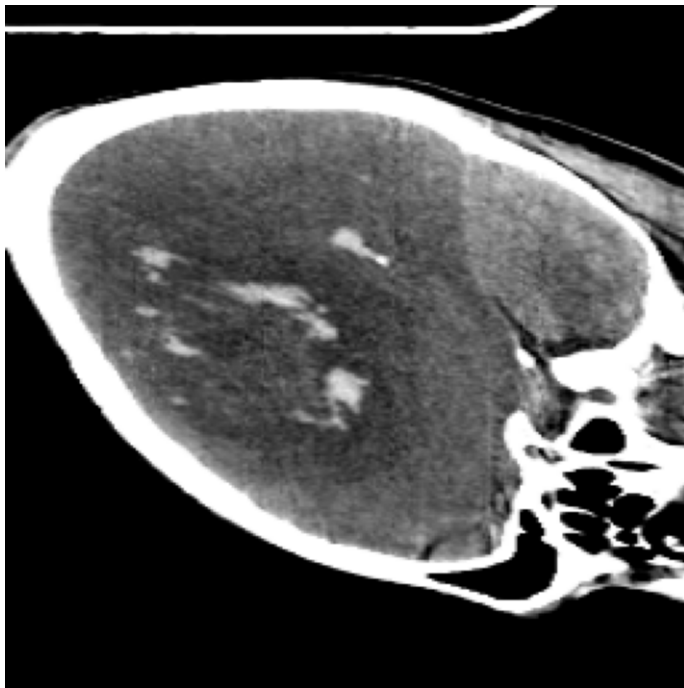

Axial Ground Truth



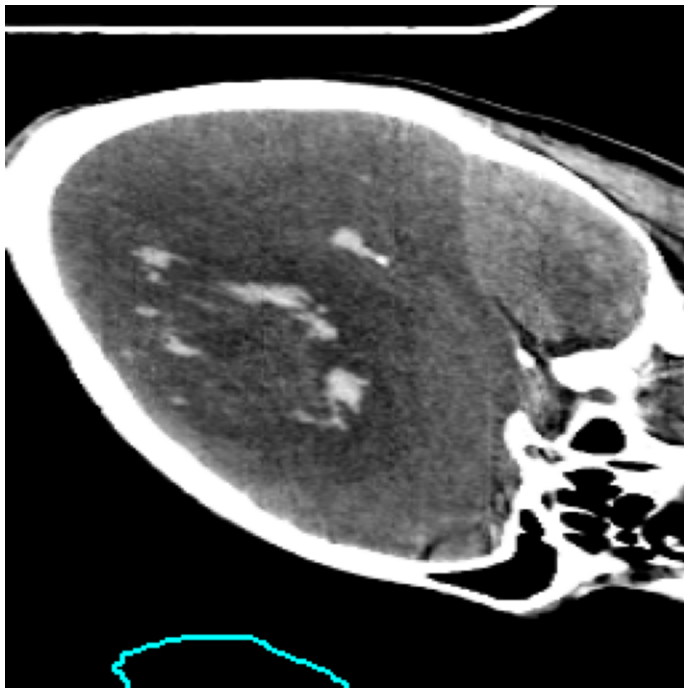

Axial Eval Composite



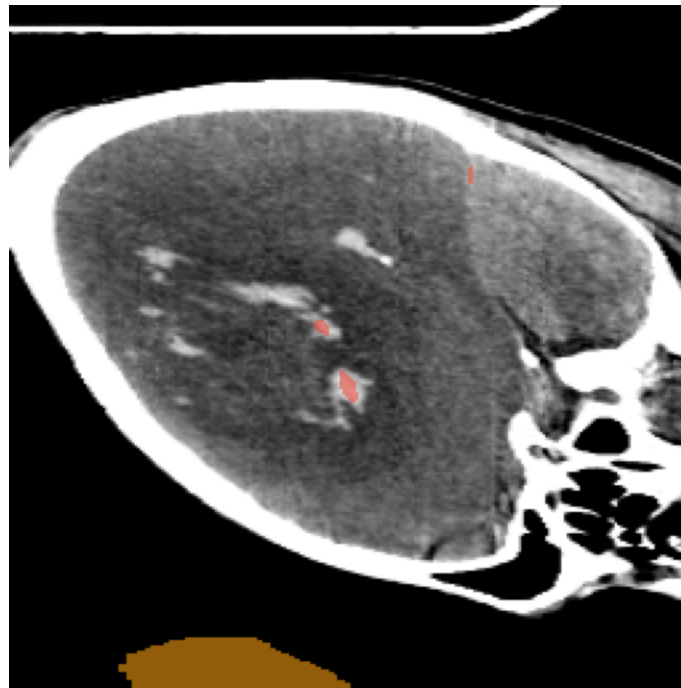

Patient: CQ500_0039
Dice: 0.0000 | IoU: 0.0000
Prec: 0.0000 | Rec: 0.0000 | Spec: 0.9992
TP: 0 | FP: 3539 | FN: 4914 | TN: 4185851
GT Vol: 4914 | Pred Vol: 3539
Over-seg: +72.0% | Under-seg: -100.0%

Diagnosis:
Severe under-segmentation; missed significant
hemorrhage portions.

True Positive (TP)
False Positive (FP)
False Negative (FN)
Ground Truth

Coronal Image



Coronal Ground Truth



Coronal Eval Composite



Sagittal Image



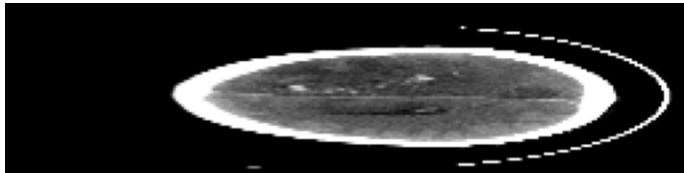

Sagittal Ground Truth



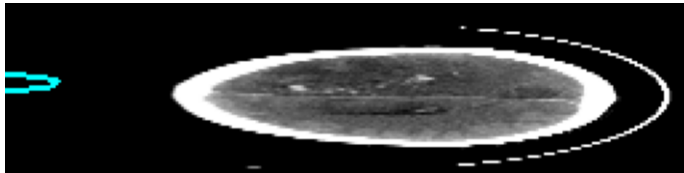

Sagittal Eval Composite

