Axial Image



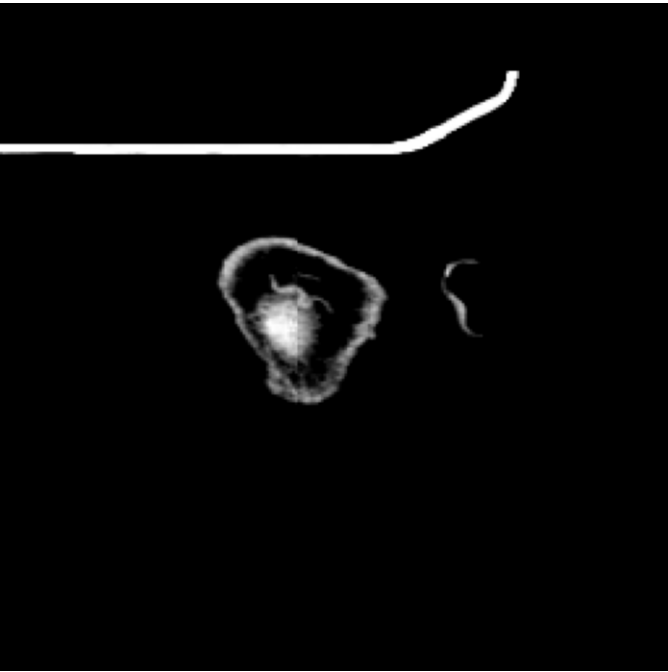

Axial Ground Truth



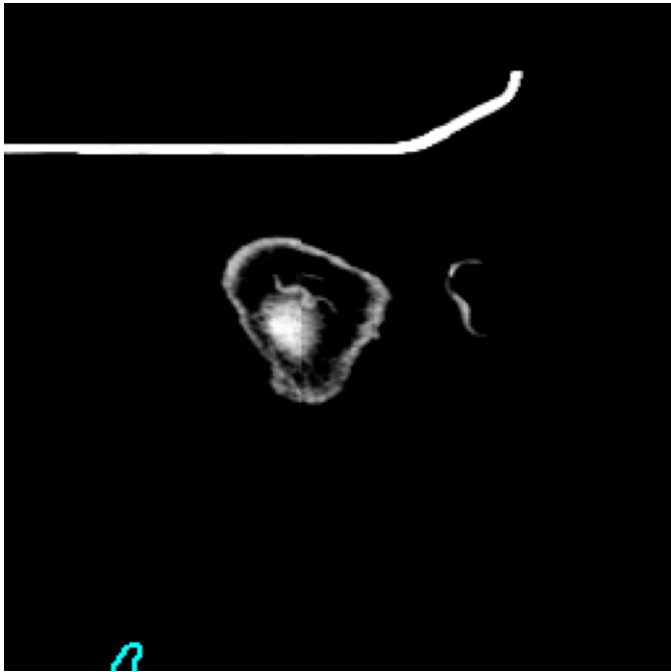

Axial Eval Composite

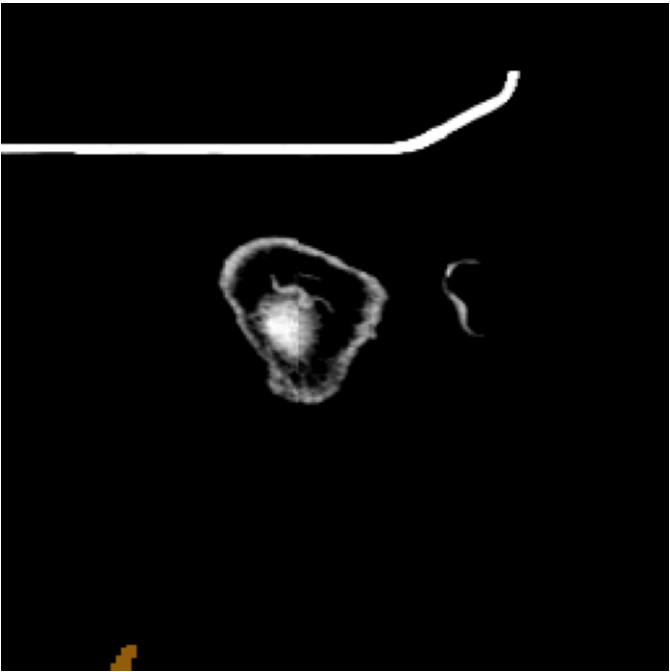

Patient: CQ500_0040
Dice: 0.0000 | $\bar{\text{IoU}}$: 0.0000
Prec: 0.0000 | Rec: 0.0000 | Spec: 0.9976
TP: 0 | FP: 10265 | FN: 66 | TN: 4183973
GT Vol: 66 | Pred Vol: 10265
Over-seg: +15553.0% | Under-seg: -100.0%

Diagnosis:
Model struggled to segment small lesion structure.

- True Positive (TP)
- False Positive (FP)
- False Negative (FN)
- Ground Truth

Coronal Image



Coronal Ground Truth



Coronal Eval Composite



Sagittal Image



Sagittal Ground Truth



Sagittal Eval Composite

