Axial Image



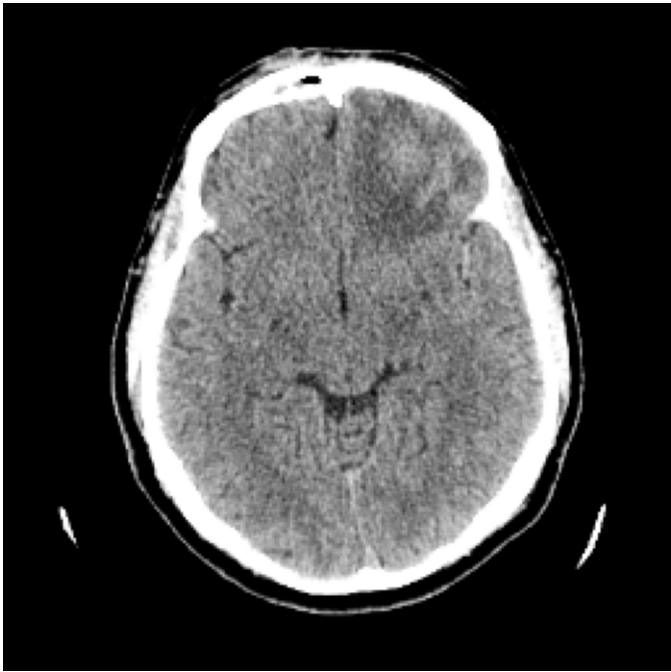

Axial Ground Truth



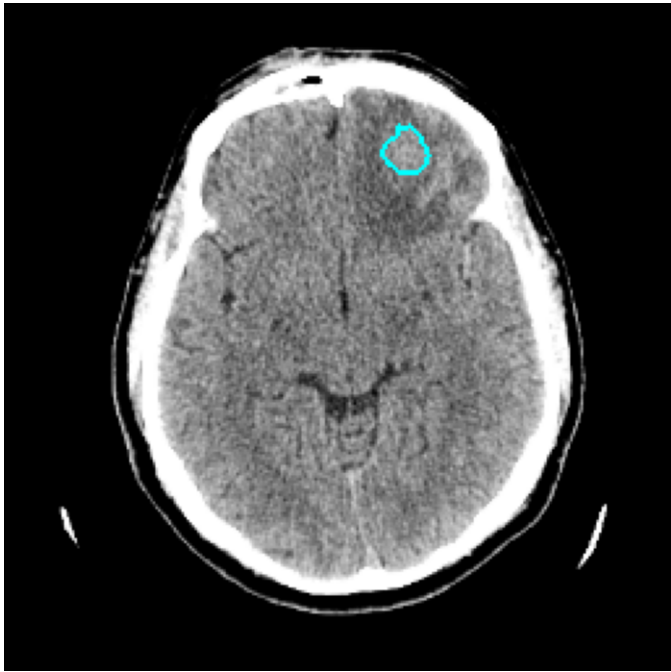

Axial Eval Composite



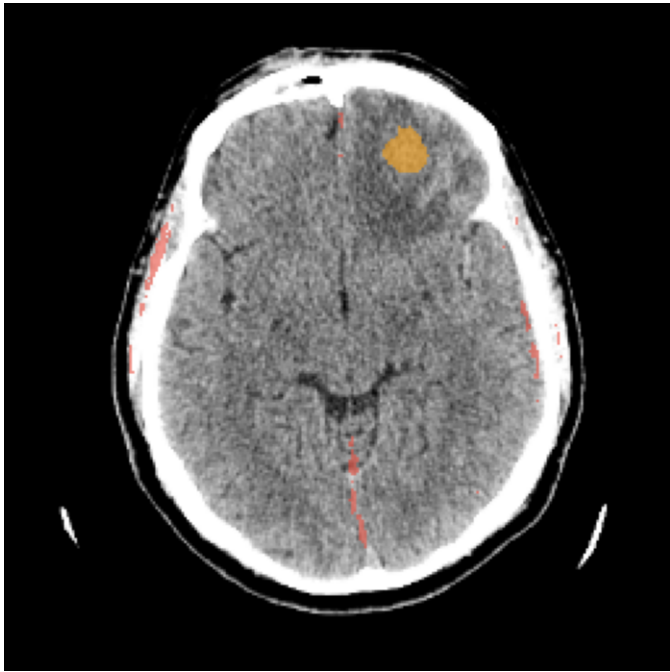

Patient: CQ500_0041
Dice: 0.0000 | $\bar{\text{IoU}}$: 0.0000
Prec: 0.0000 | Rec: 0.0000 | Spec: 0.9994
TP: 0 | FP: 2350 | FN: 354 | TN: 4191600
GT Vol: 354 | Pred Vol: 2350
Over-seg: +663.8% | Under-seg: -100.0%

Diagnosis:
Model struggled to segment small lesion structure.

- True Positive (TP)
- False Positive (FP)
- False Negative (FN)
- Ground Truth

Coronal Image



Coronal Ground Truth



Coronal Eval Composite



Sagittal Image



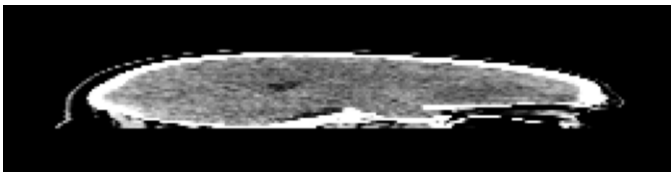

Sagittal Ground Truth



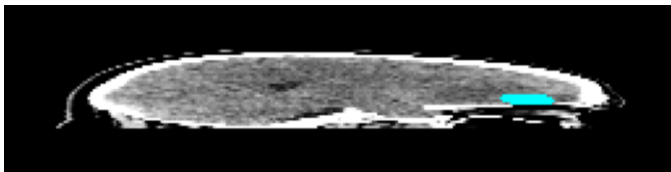

Sagittal Eval Composite

