Axial Image



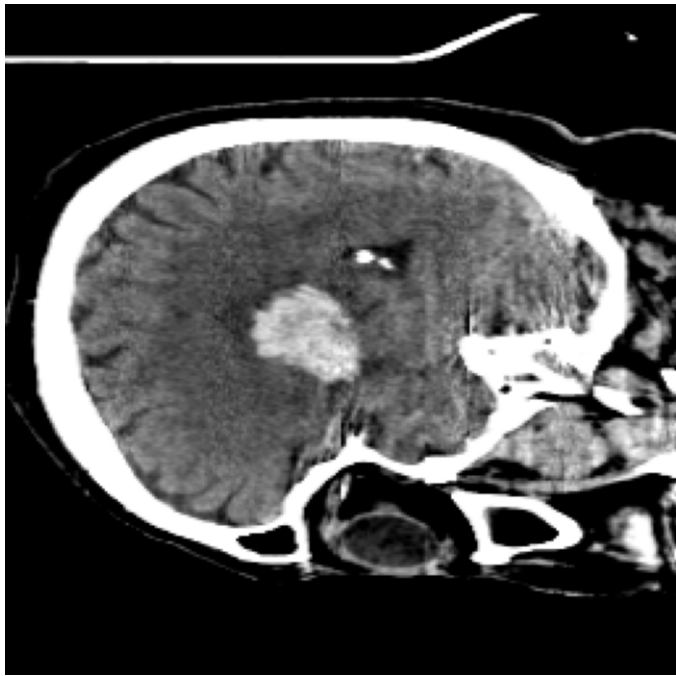

Axial Ground Truth



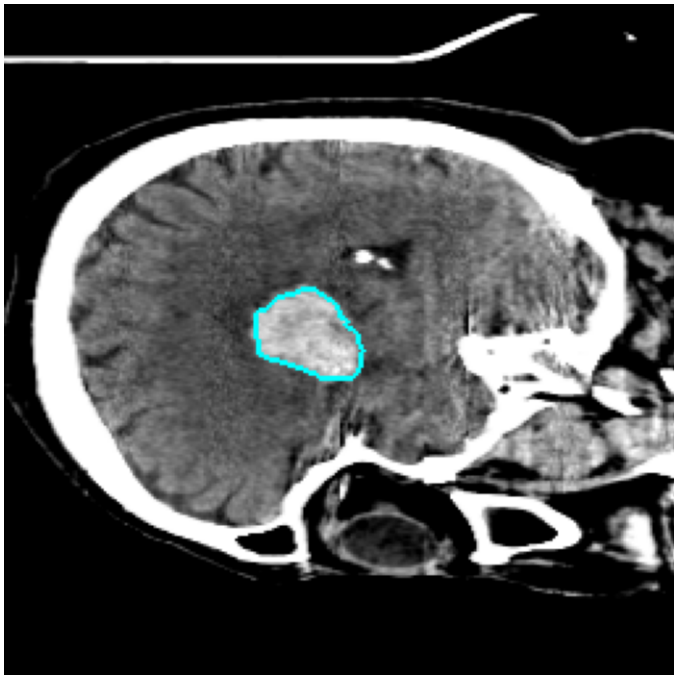

Axial Eval Composite

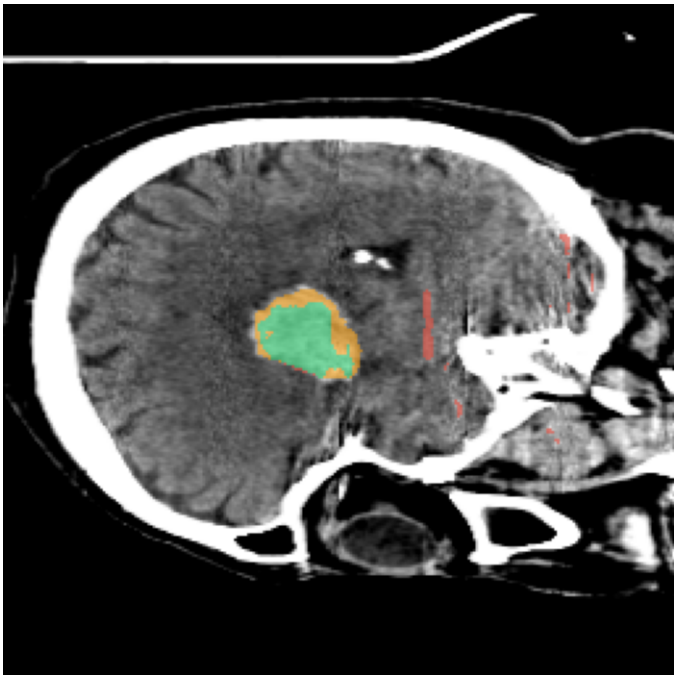

Patient: CQ500_0044
Dice: 0.4549 | IoU: 0.2944
Prec: 0.3732 | Rec: 0.5826 | Spec: 0.9989
TP: 2673 | FP: 4490 | FN: 1915 | TN: 4185226
GT Vol: 4588 | Pred Vol: 7163
Over-seg: +97.9% | Under-seg: -41.7%

Diagnosis:
Severe over-segmentation; spurious false-positive clusters present.

- True Positive (TP)
- False Positive (FP)
- False Negative (FN)
- Ground Truth

Coronal Image



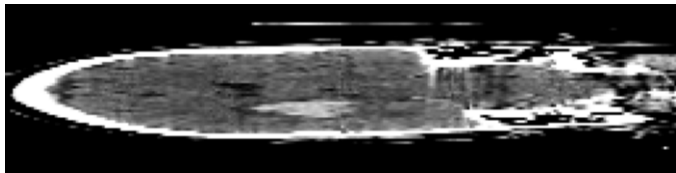

Coronal Ground Truth



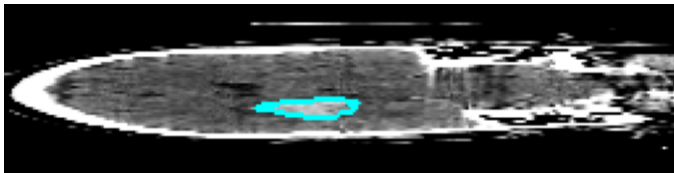

Coronal Eval Composite



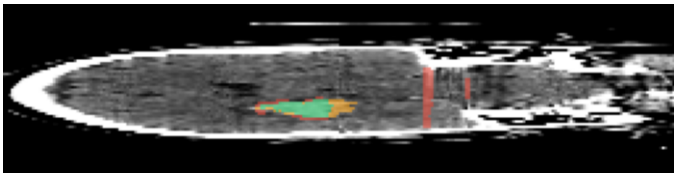

Sagittal Image



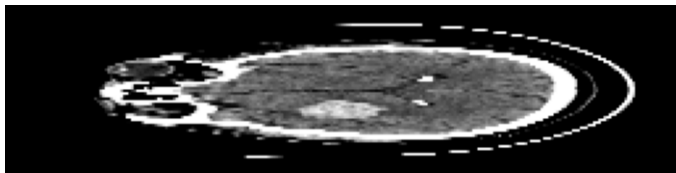

Sagittal Ground Truth



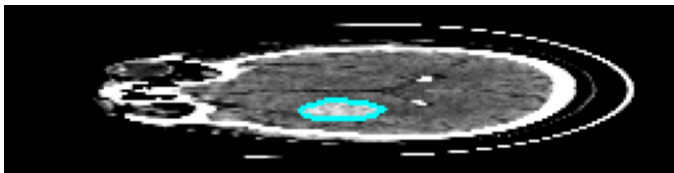

Sagittal Eval Composite

