Axial Image



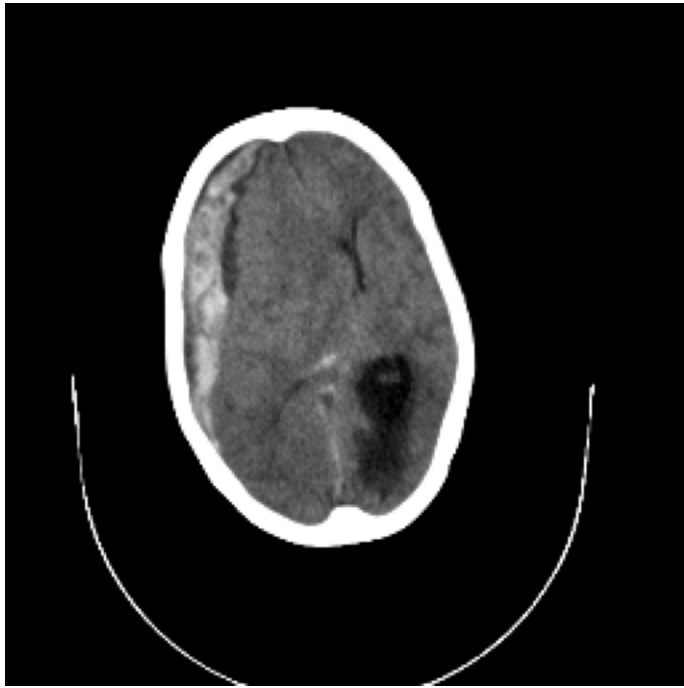

Axial Ground Truth



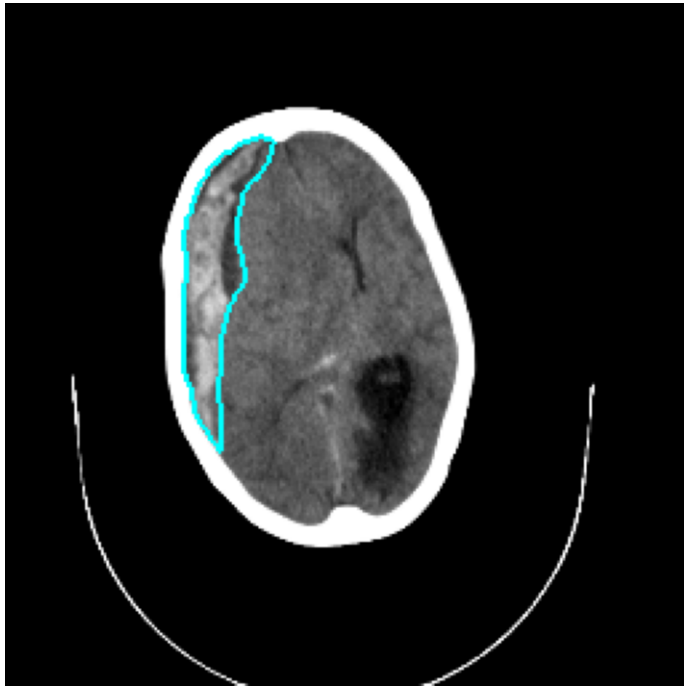

Axial Eval Composite

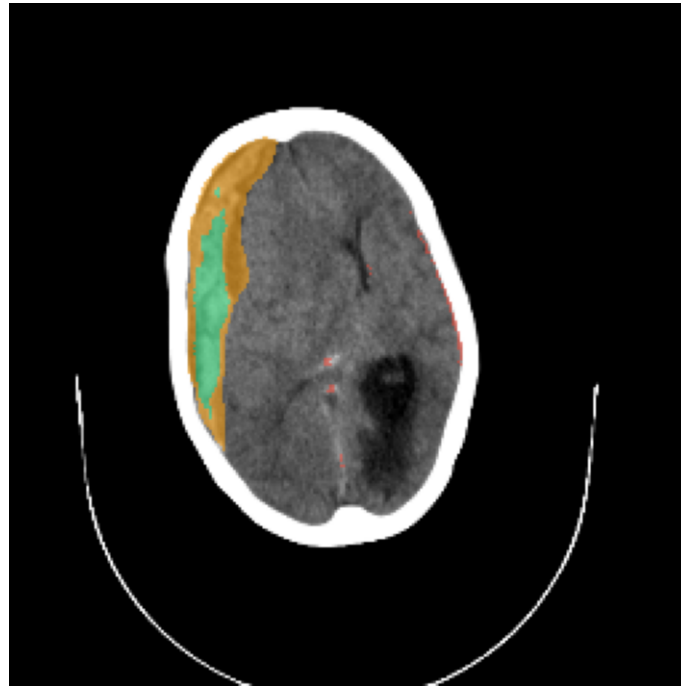

Patient: CQ500_0046
Dice: 0.4066 | IoU: 0.2551
Prec: 0.8919 | Rec: 0.2633 | Spec: 0.9998
TP: 5321 | FP: 645 | FN: 14889 | TN: 4173449
GT Vol: 20210 | Pred Vol: 5966
Over-seg: +3.2% | Under-seg: -73.7%

Diagnosis:
Severe under-segmentation; missed significant hemorrhage portions.

True Positive (TP)
False Positive (FP)
False Negative (FN)
Ground Truth

Coronal Image



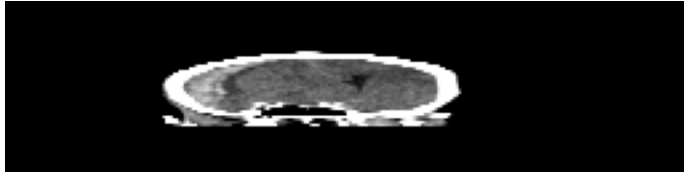

Coronal Ground Truth



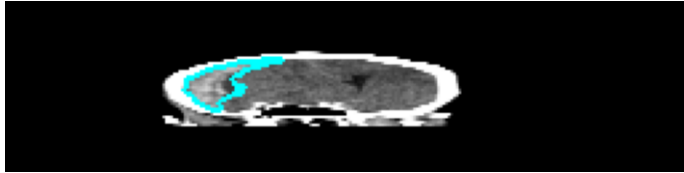

Coronal Eval Composite



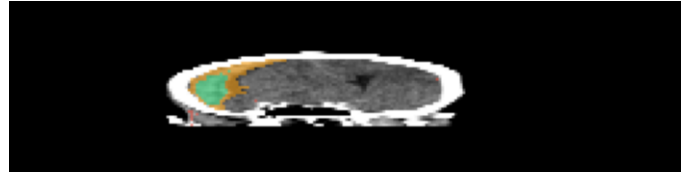

Sagittal Image



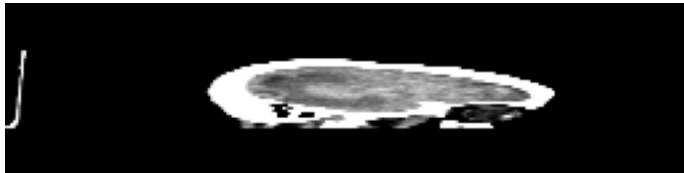

Sagittal Ground Truth



Sagittal Eval Composite

