Axial Image



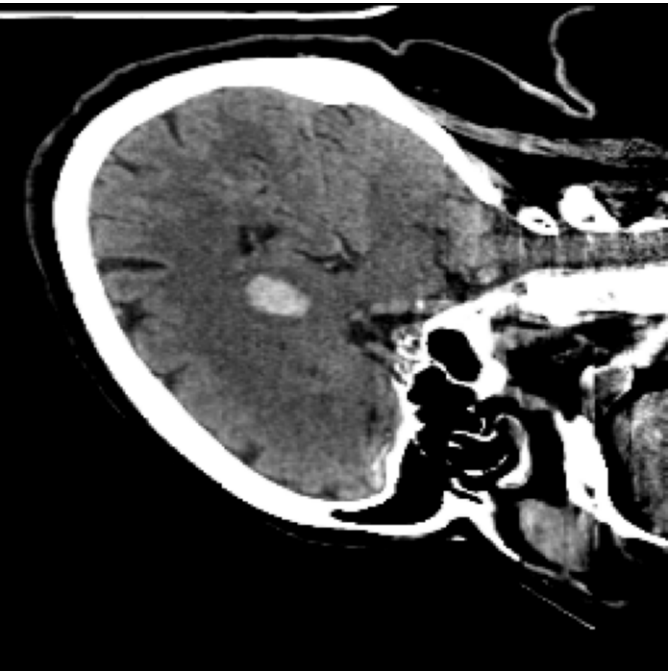

Axial Ground Truth



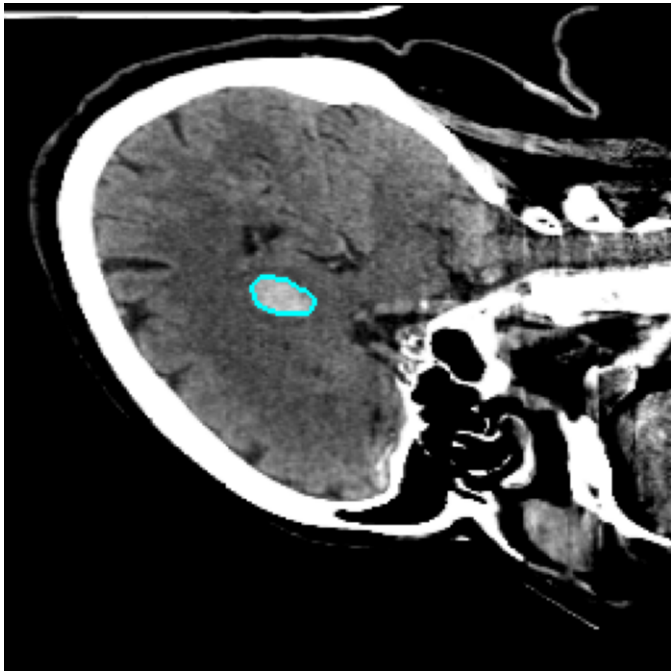

Axial Eval Composite

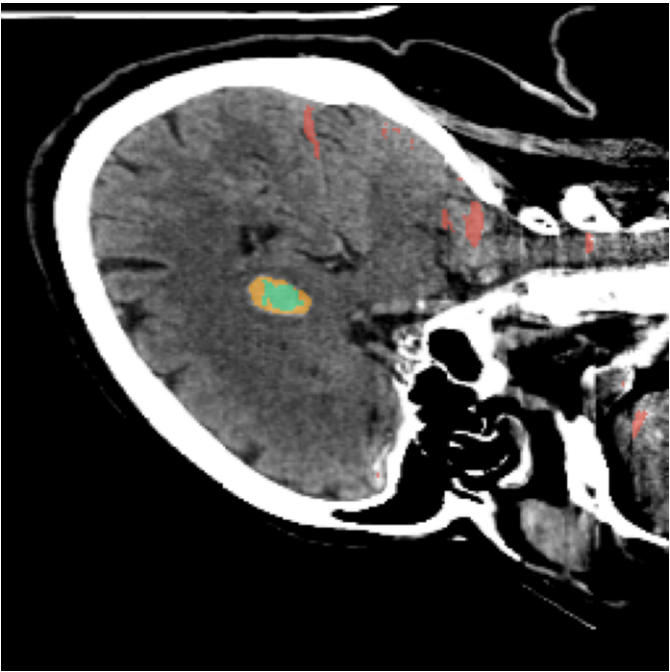

Patient: CQ500_0050
Dice: 0.1391 | $\bar{\text{IoU}}$: 0.0747
Prec: 0.0796 | Rec: 0.5518 | Spec: 0.9991
TP: 330 | FP: 3818 | FN: 268 | TN: 4189888
GT Vol: 598 | Pred Vol: 4148
Over-seg: +638.5% | Under-seg: -44.8%

Diagnosis:
Model struggled to segment small lesion structure.

- True Positive (TP)
- False Positive (FP)
- False Negative (FN)
- Ground Truth

Coronal Image



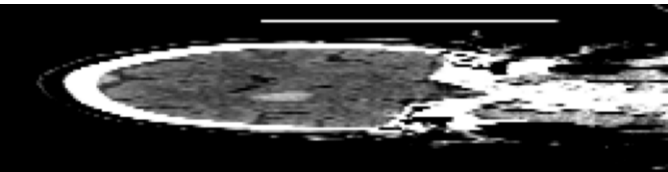

Coronal Ground Truth



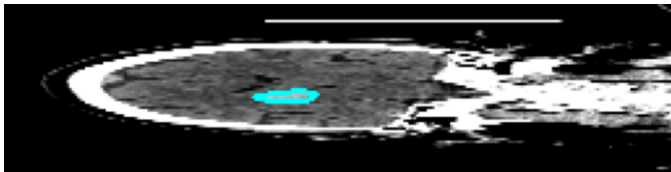

Coronal Eval Composite



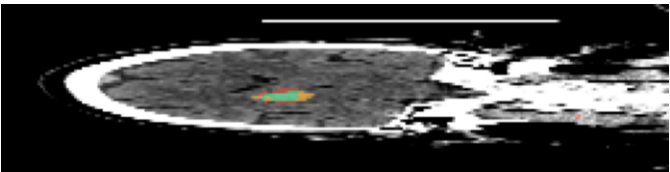

Sagittal Image



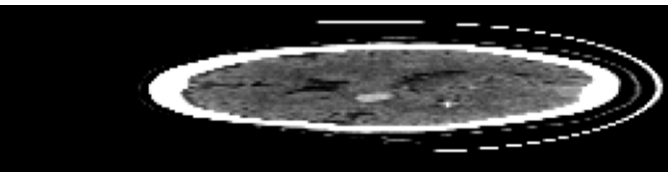

Sagittal Ground Truth



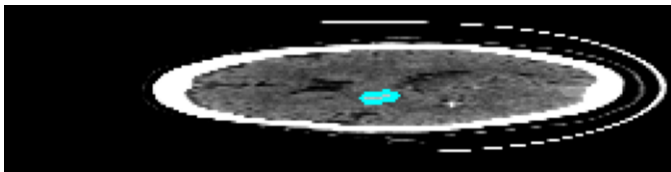

Sagittal Eval Composite

