Axial Image



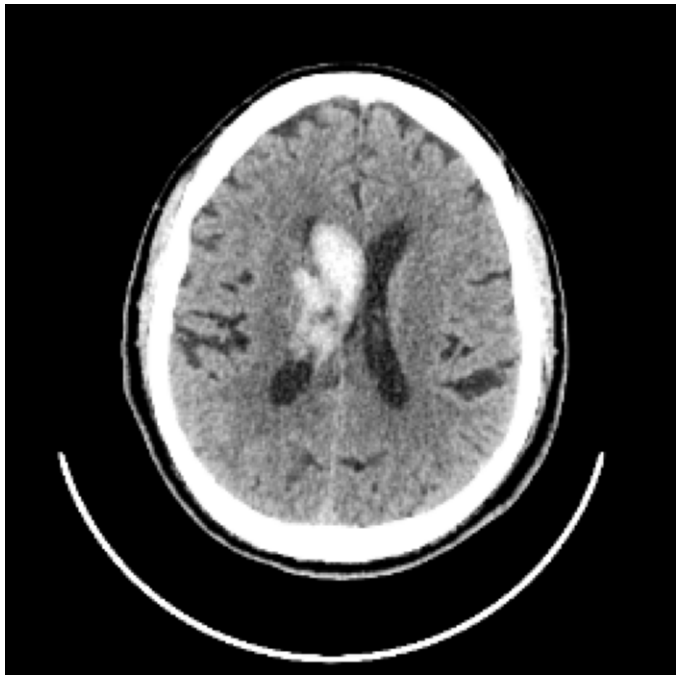

Axial Ground Truth



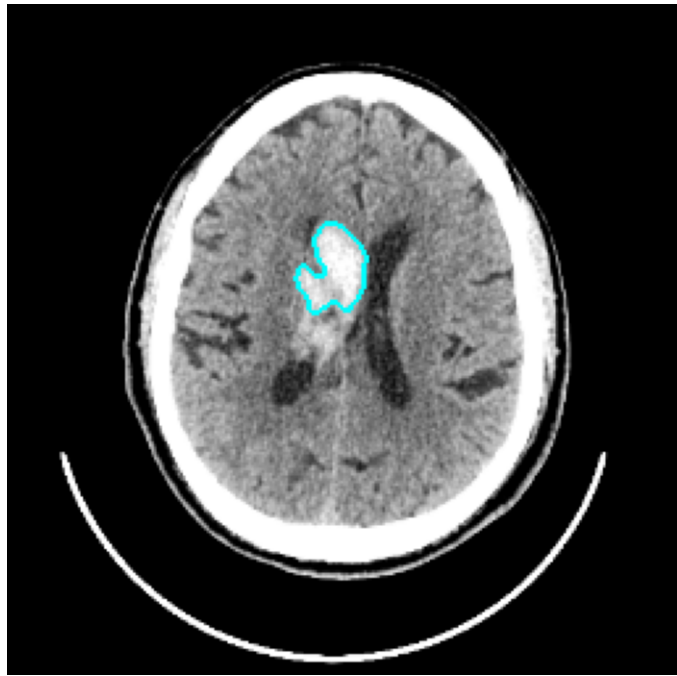

Axial Eval Composite

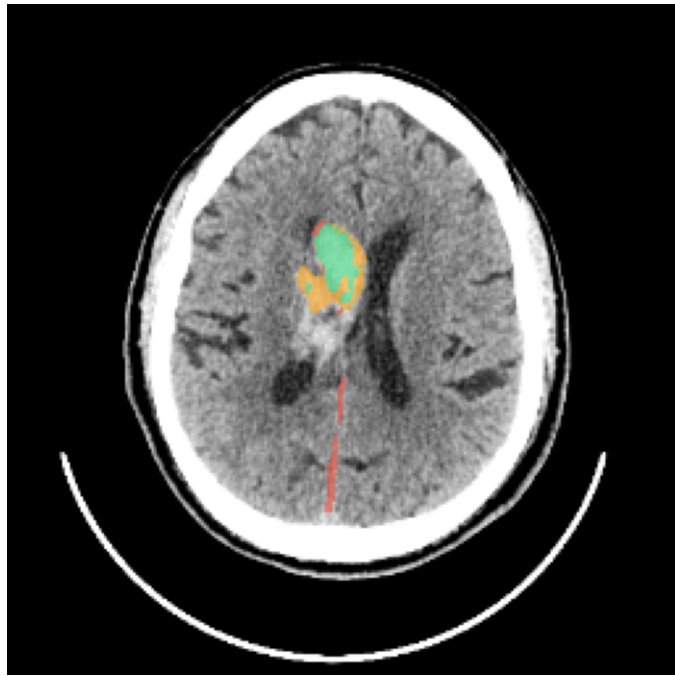

Patient: CQ500_0051
Dice: 0.3494 | $\bar{\text{IoU}}$: 0.2117
Prec: 0.2385 | Rec: 0.6531 | Spec: 0.9989
TP: 1423 | FP: 4544 | FN: 756 | TN: 4187581
GT Vol: 2179 | Pred Vol: 5967
Over-seg: +208.5% | Under-seg: -34.7%

Diagnosis:
Severe over-segmentation; spurious false-positive clusters present.

True Positive (TP)
False Positive (FP)
False Negative (FN)
Ground Truth

Coronal Image



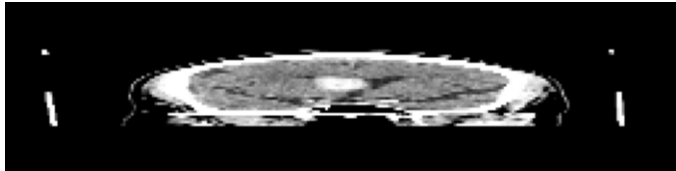

Coronal Ground Truth



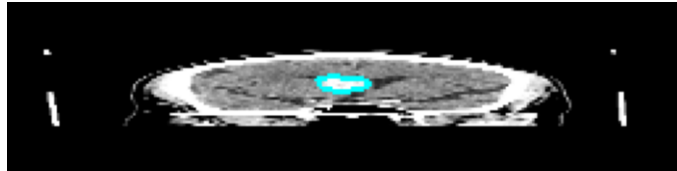

Coronal Eval Composite



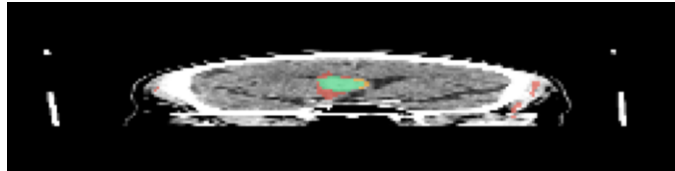

Sagittal Image



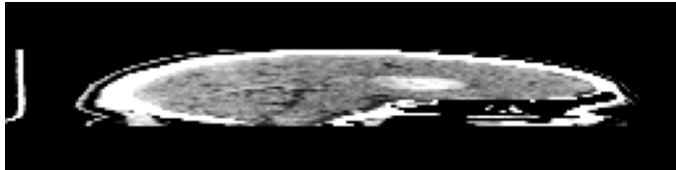

Sagittal Ground Truth



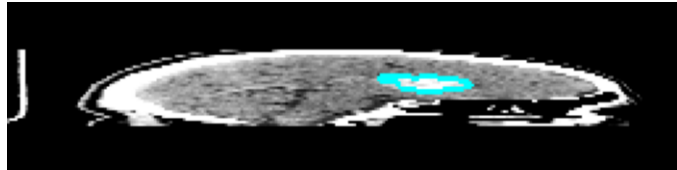

Sagittal Eval Composite

