Axial Image



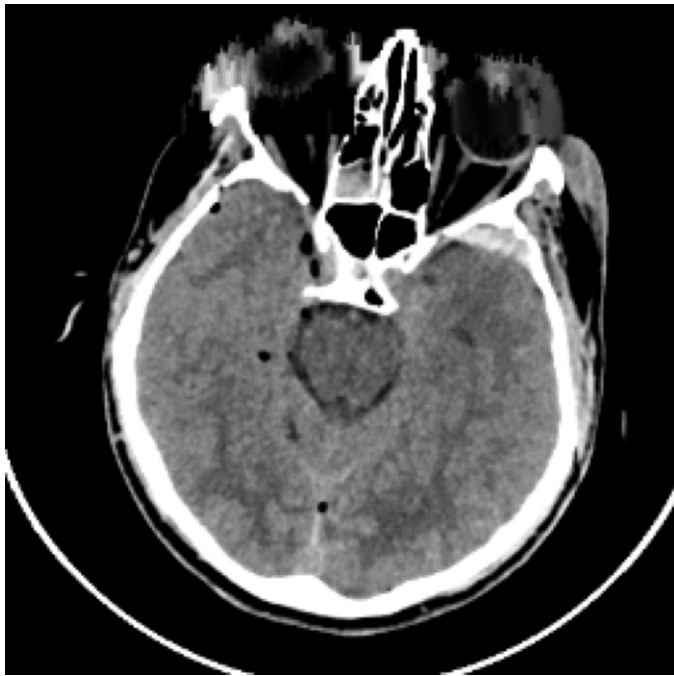

Axial Ground Truth



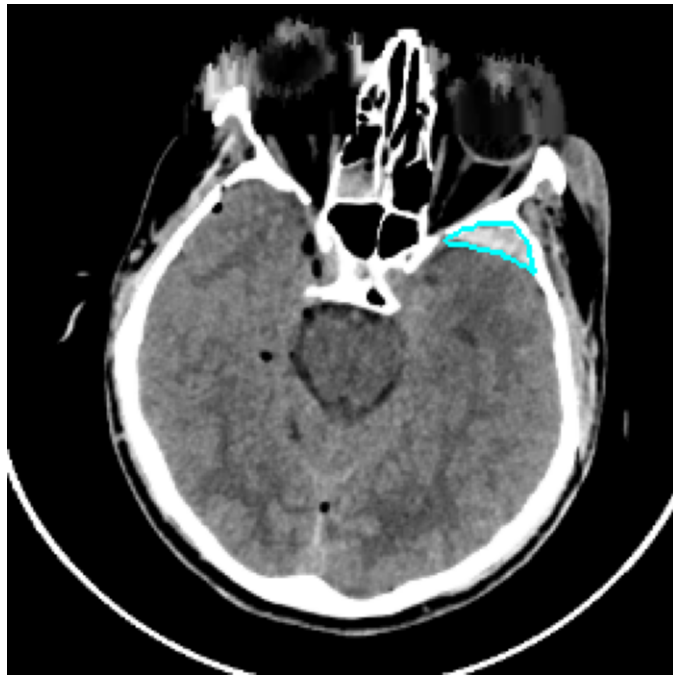

Axial Eval Composite

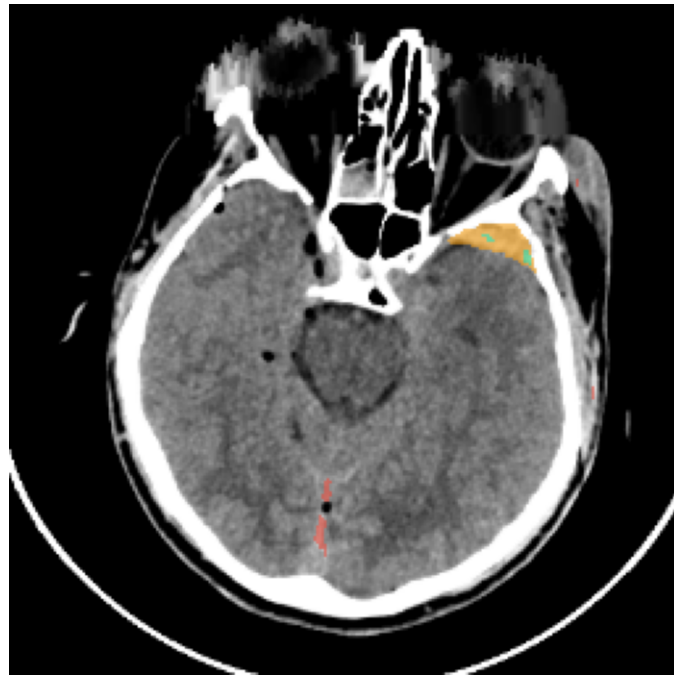

Patient: PHYSIO_0001
Dice: 0.0172 | IoU: 0.0087
Prec: 0.0099 | Rec: 0.0654 | Spec: 0.9976
TP: 100 | FP: 9988 | FN: 1429 | TN: 4182787
GT Vol: 1529 | Pred Vol: 10088
Over-seg: +653.2% | Under-seg: -93.5%

Diagnosis:
Severe over-segmentation; spurious false-positive clusters present.

True Positive (TP)
False Positive (FP)
False Negative (FN)
Ground Truth

Coronal Image



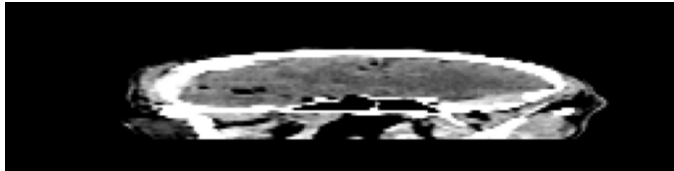

Coronal Ground Truth



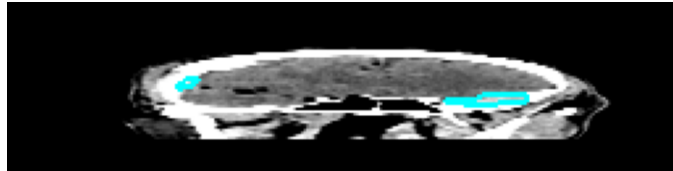

Coronal Eval Composite



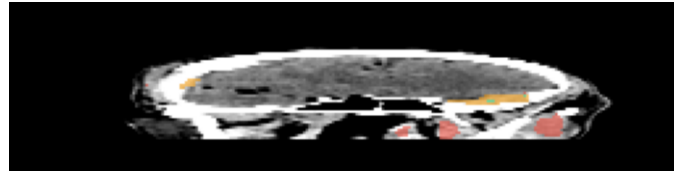

Sagittal Image



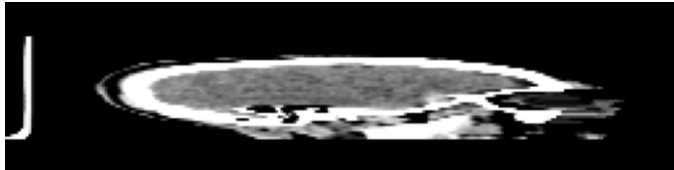

Sagittal Ground Truth



Sagittal Eval Composite

