Axial Image



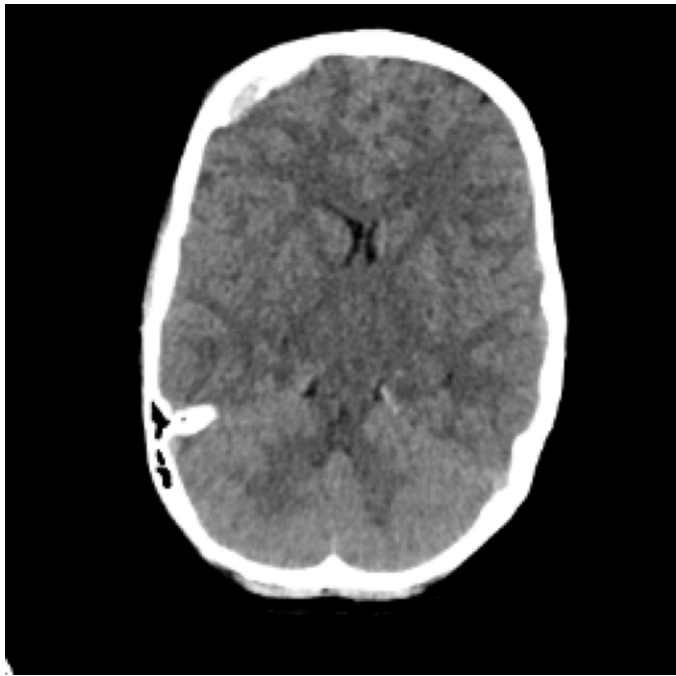

Axial Ground Truth



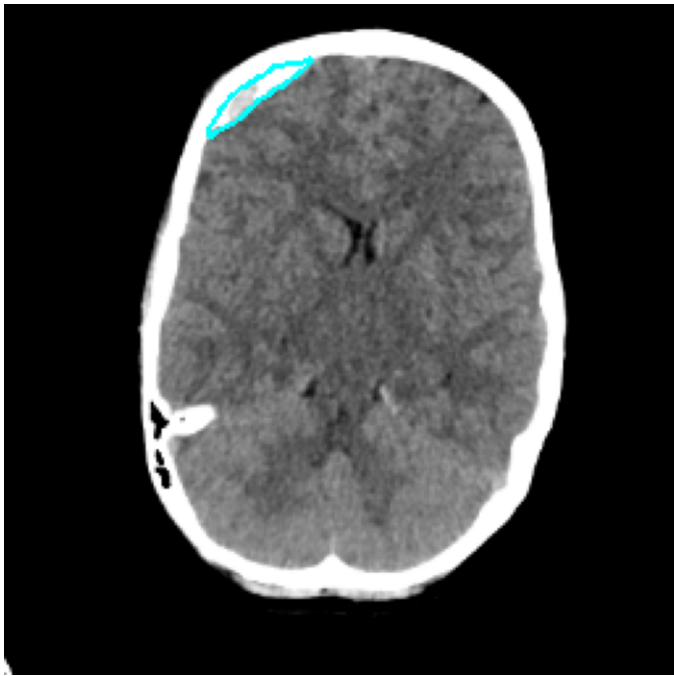

Axial Eval Composite



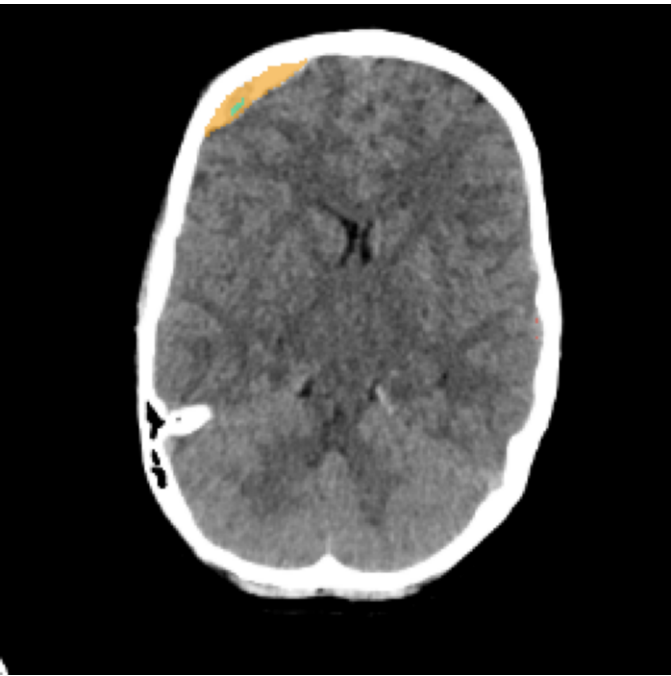

Patient: PHYSIO_0004
Dice: 0.0092 | IoU: 0.0046
Prec: 0.0057 | Rec: 0.0249 | Spec: 0.9982
TP: 42 | FP: 7378 | FN: 1648 | TN: 4185236
GT Vol: 1690 | Pred Vol: 7420
Over-seg: +436.6% | Under-seg: -97.5%

Diagnosis:
Severe over-segmentation; spurious false-positive clusters present.

- True Positive (TP)
- False Positive (FP)
- False Negative (FN)
- Ground Truth

Coronal Image



Coronal Ground Truth



Coronal Eval Composite



Sagittal Image



Sagittal Ground Truth



Sagittal Eval Composite

