Axial Image



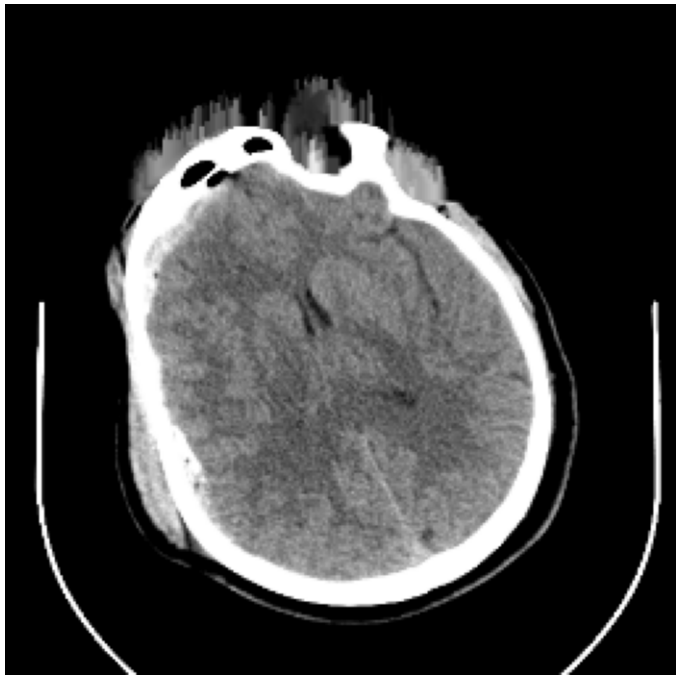

Axial Ground Truth



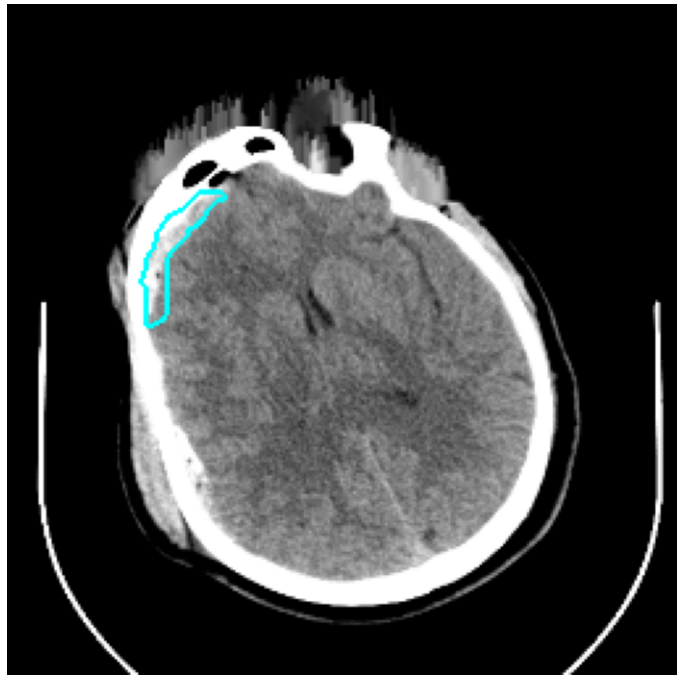

Axial Eval Composite

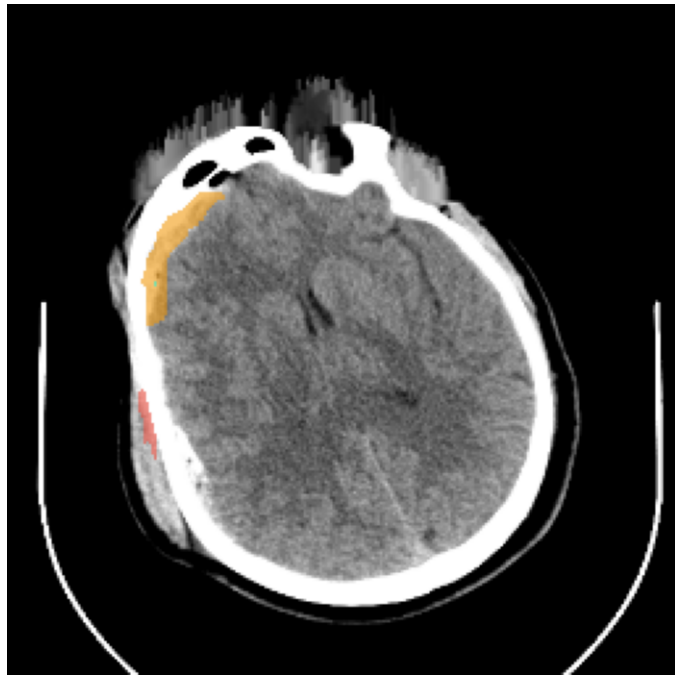

Patient: PHYSIO_0005
Dice: 0.0015 | IoU: 0.0007
Prec: 0.0009 | Rec: 0.0057 | Spec: 0.9972
TP: 10 | FP: 11723 | FN: 1747 | TN: 4180824
GT Vol: 1757 | Pred Vol: 11733
Over-seg: +667.2% | Under-seg: -99.4%

Diagnosis:
Severe over-segmentation; spurious false-positive clusters present.

True Positive (TP)
False Positive (FP)
False Negative (FN)
Ground Truth

Coronal Image



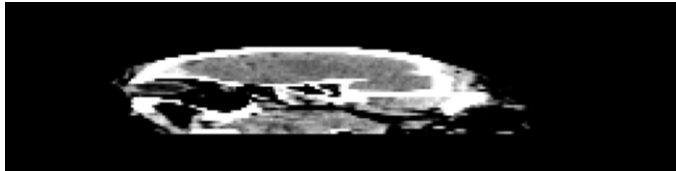

Coronal Ground Truth



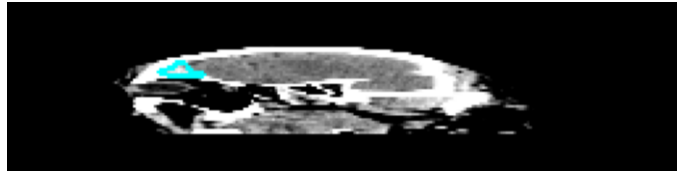

Coronal Eval Composite



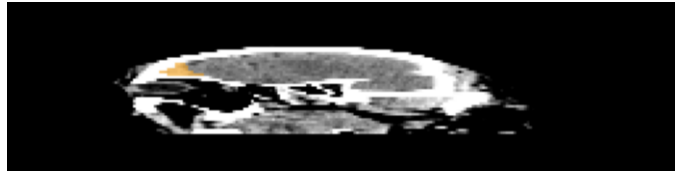

Sagittal Image



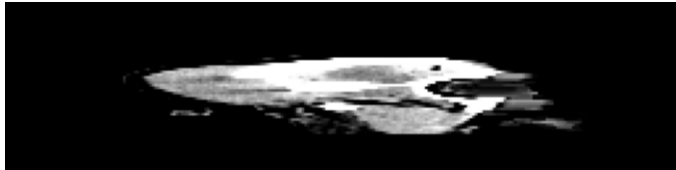

Sagittal Ground Truth



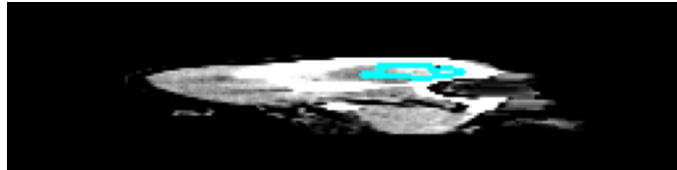

Sagittal Eval Composite

