

Axial Image



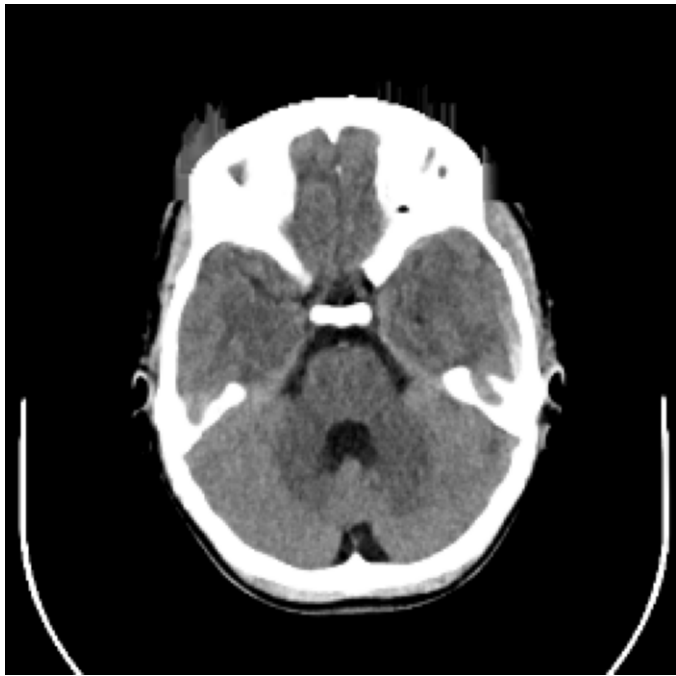

Axial Ground Truth



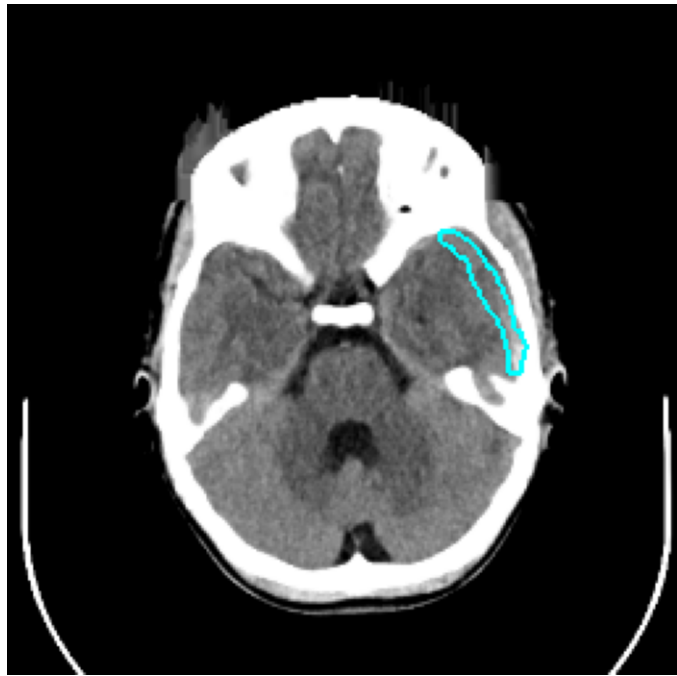

Axial Eval Composite

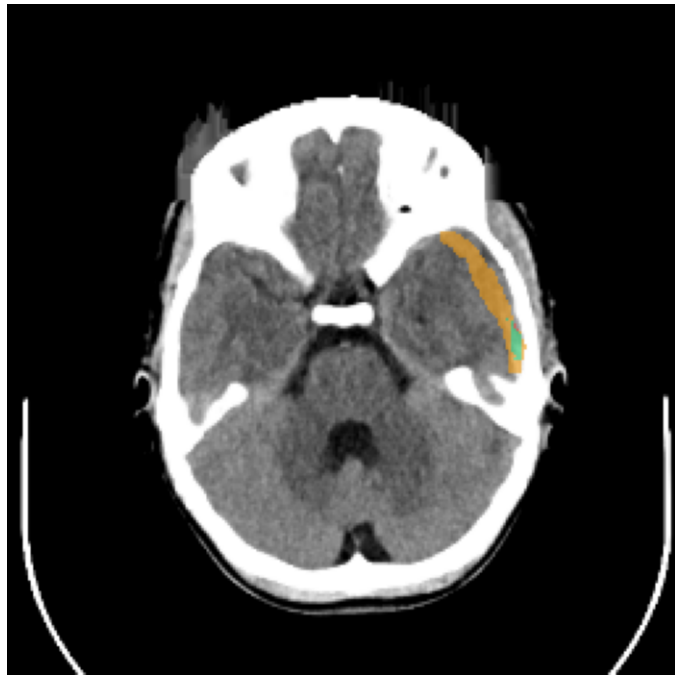

Patient: PHYSIO_0019
Dice: 0.0995 | IoU: 0.0524
Prec: 0.0592 | Rec: 0.3122 | Spec: 0.9978
TP: 571 | FP: 9077 | FN: 1258 | TN: 4183398
GT Vol: 1829 | Pred Vol: 9648
Over-seg: +496.3% | Under-seg: -68.8%

Diagnosis:
Severe over-segmentation; spurious false-positive clusters present.

True Positive (TP)
False Positive (FP)
False Negative (FN)
Ground Truth

Coronal Image



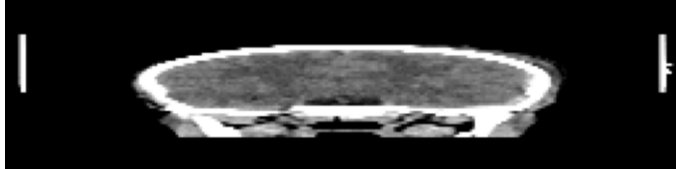

Coronal Ground Truth



Coronal Eval Composite



Sagittal Image



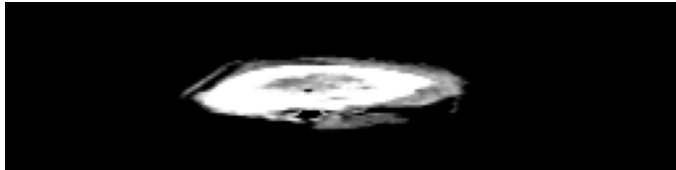

Sagittal Ground Truth



Sagittal Eval Composite

