Axial Image



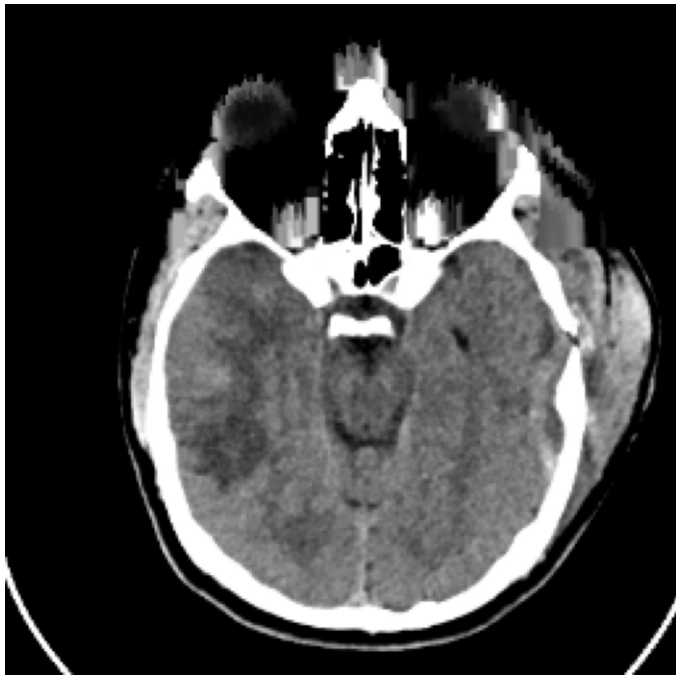

Axial Ground Truth



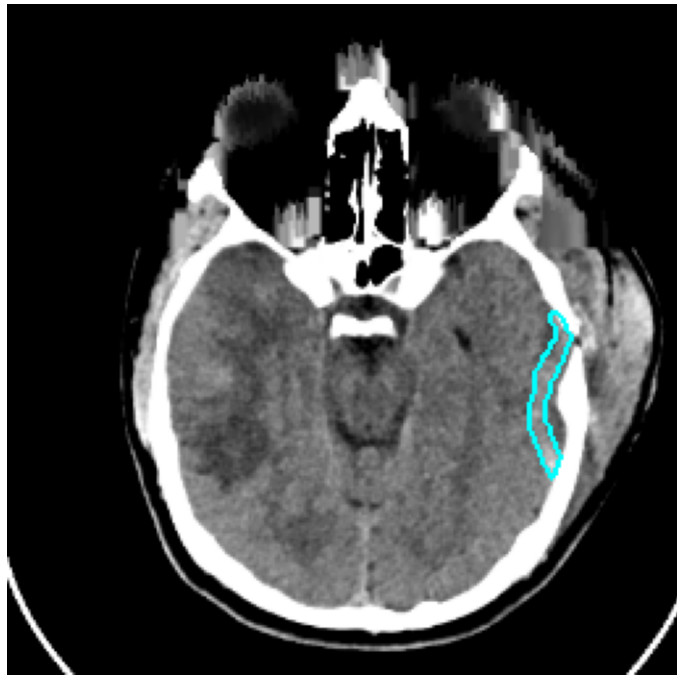

Axial Eval Composite

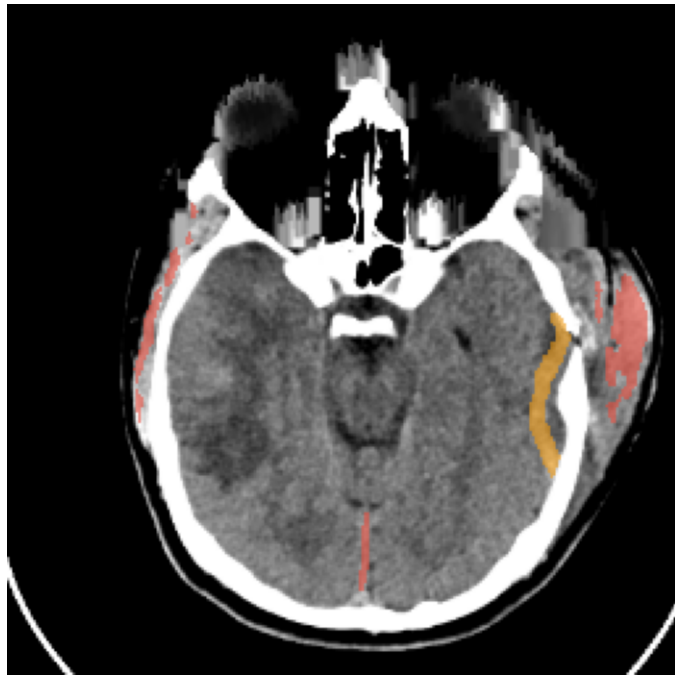

Patient: PHYSIO_0023
Dice: 0.0010 | IoU: 0.0005
Prec: 0.0006 | Rec: 0.0047 | Spec: 0.9967
TP: 8 | FP: 13759 | FN: 1680 | TN: 4178857
GT Vol: 1688 | Pred Vol: 13767
Over-seg: +815.1% | Under-seg: -99.5%

Diagnosis:
Severe over-segmentation; spurious false-positive clusters present.

True Positive (TP)
False Positive (FP)
False Negative (FN)
Ground Truth

Coronal Image



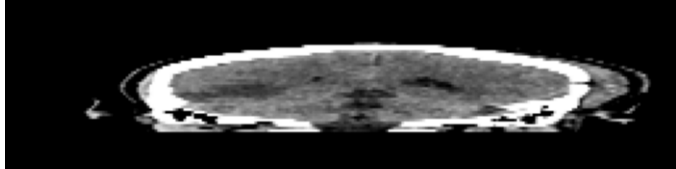

Coronal Ground Truth



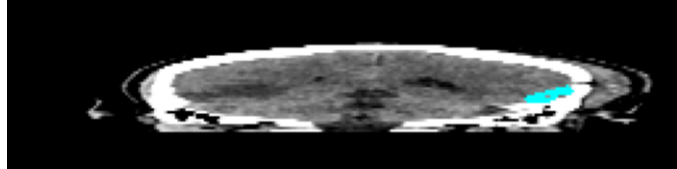

Coronal Eval Composite



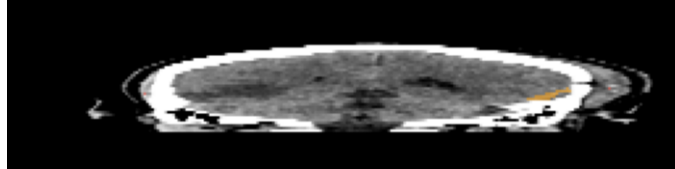

Sagittal Image



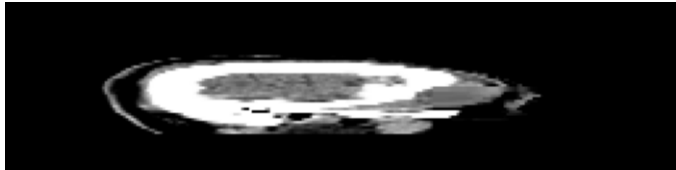

Sagittal Ground Truth



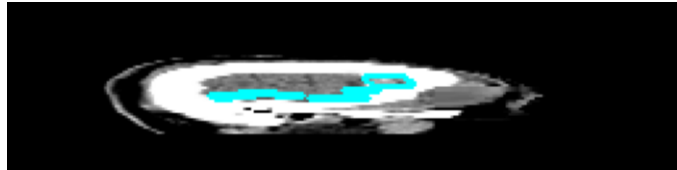

Sagittal Eval Composite

