Axial Image



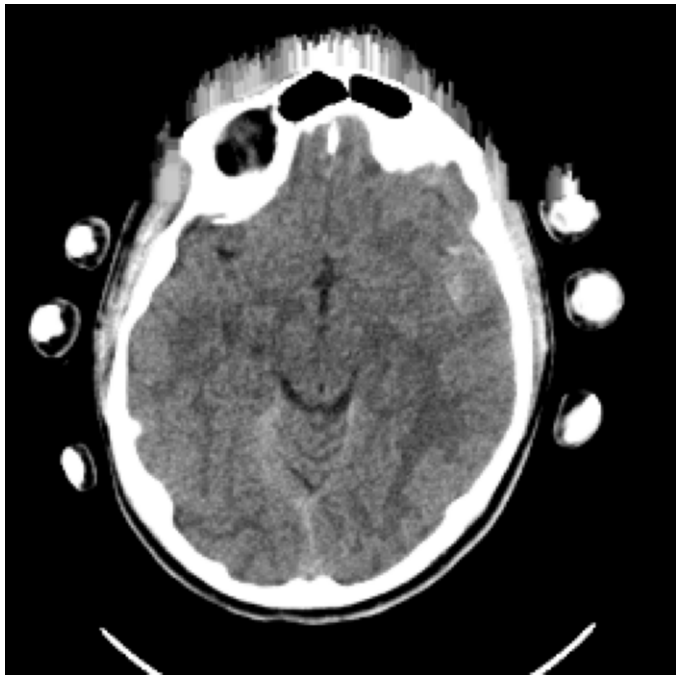

Axial Ground Truth



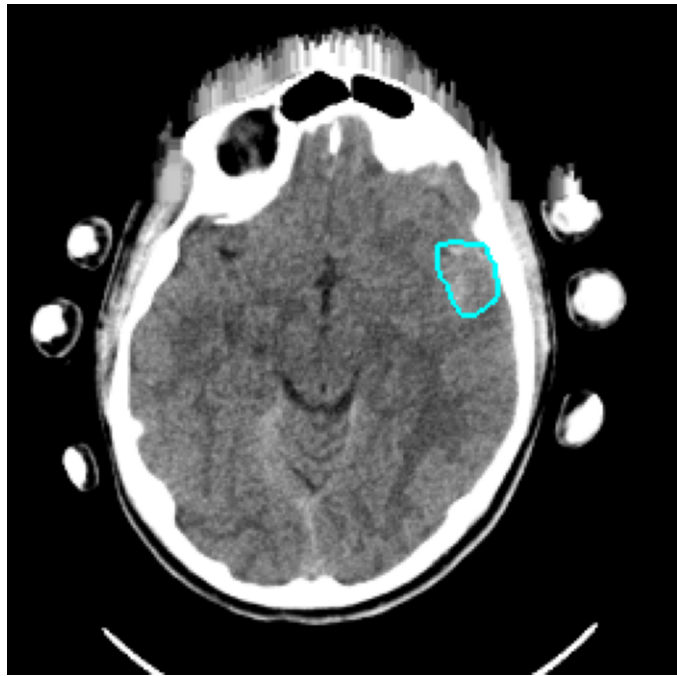

Axial Eval Composite

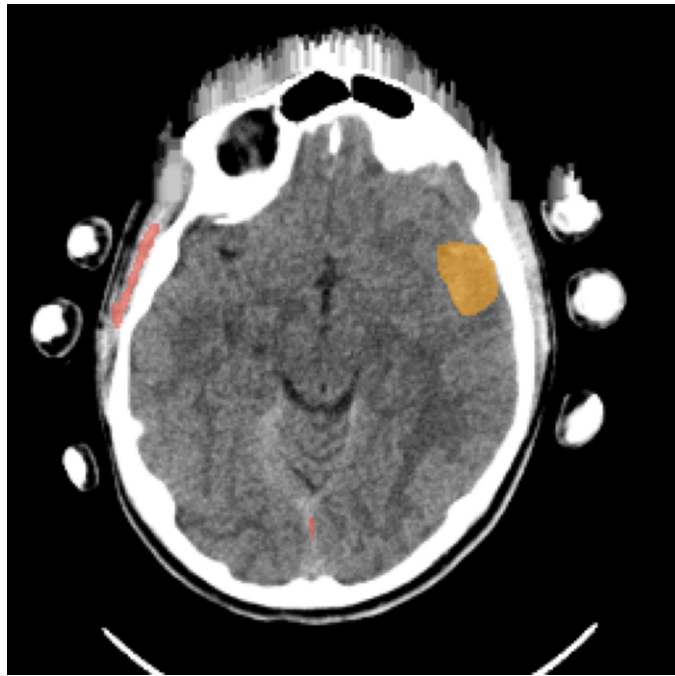

Patient: PHYSIO_0029
Dice: 0.0000 | IoU: 0.0000
Prec: 0.0000 | Rec: 0.0000 | Spec: 0.9930
TP: 0 | FP: 29171 | FN: 1004 | TN: 4164129
GT Vol: 1004 | Pred Vol: 29171
Over-seg: +2905.5% | Under-seg: -100.0%

Diagnosis:
Severe over-segmentation; spurious false-positive clusters present.

- True Positive (TP)
- False Positive (FP)
- False Negative (FN)
- Ground Truth

Coronal Image



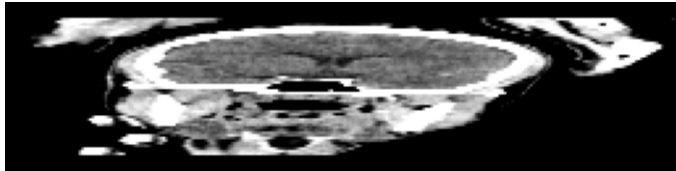

Coronal Ground Truth



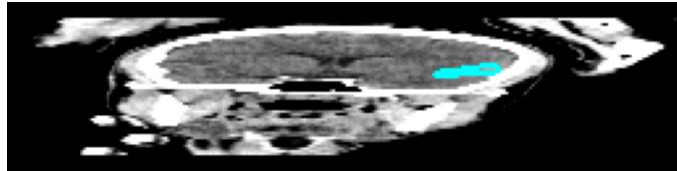

Coronal Eval Composite



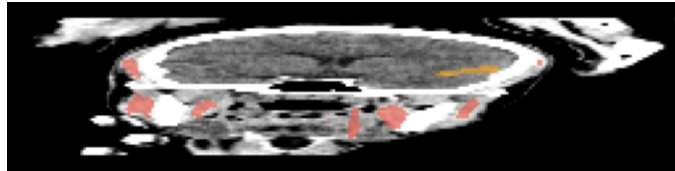

Sagittal Image



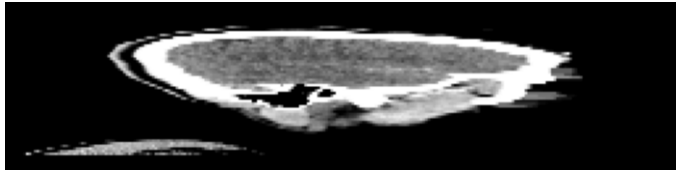

Sagittal Ground Truth



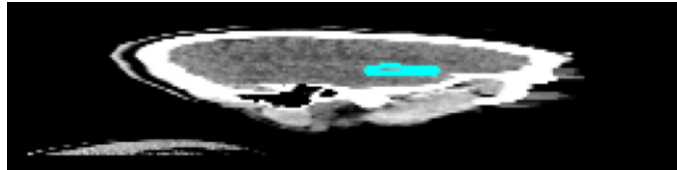

Sagittal Eval Composite

