

Axial Image



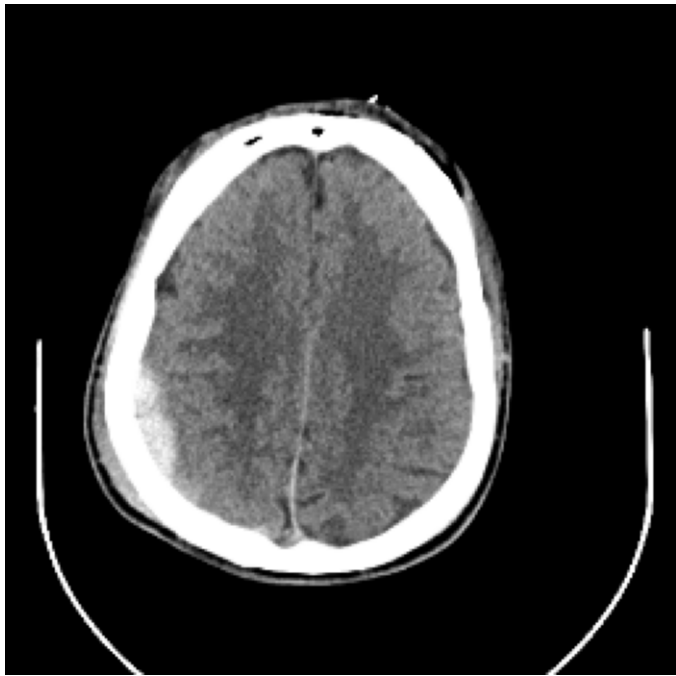

Axial Ground Truth



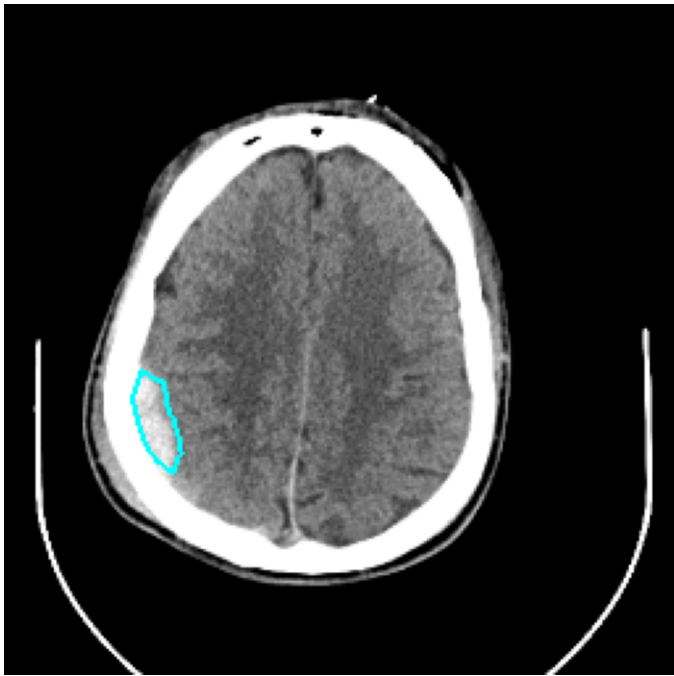

Axial Eval Composite

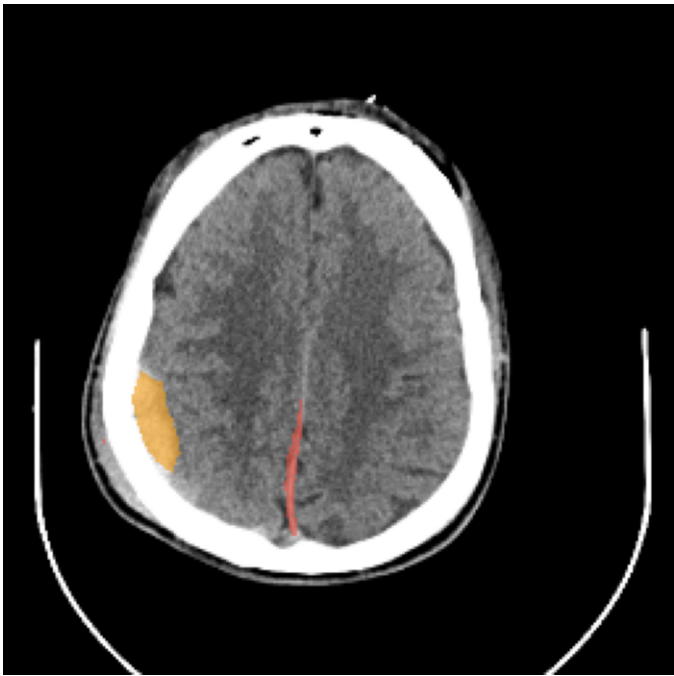

Patient: PHYSIO_0033
Dice: 0.0004 | IoU: 0.0002
Prec: 0.0002 | Rec: 0.0019 | Spec: 0.9969
TP: 3 | FP: 12954 | FN: 1592 | TN: 4179755
GT Vol: 1595 | Pred Vol: 12957
Over-seg: +812.2% | Under-seg: -99.8%

Diagnosis:
Severe over-segmentation; spurious false-positive clusters present.

- True Positive (TP)
- False Positive (FP)
- False Negative (FN)
- Ground Truth

Coronal Image



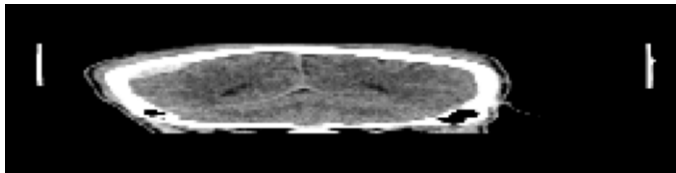

Coronal Ground Truth



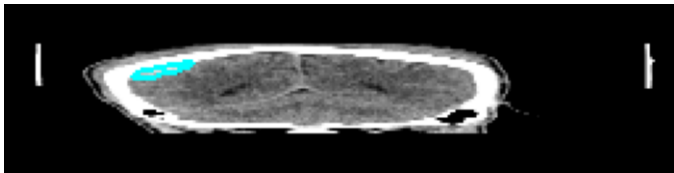

Coronal Eval Composite



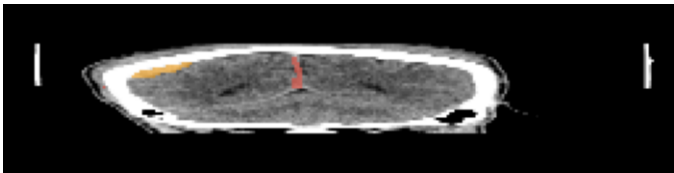

Sagittal Image



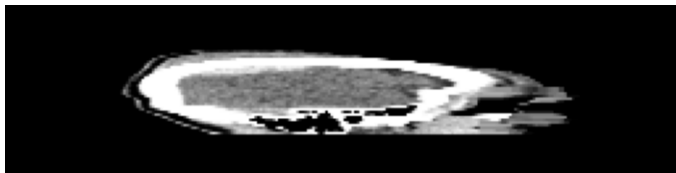

Sagittal Ground Truth



Sagittal Eval Composite

