Axial Image



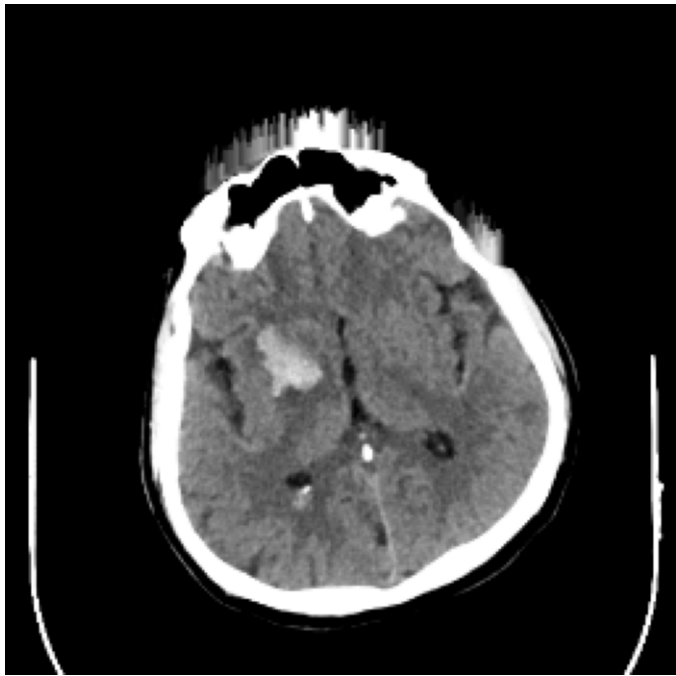

Axial Ground Truth



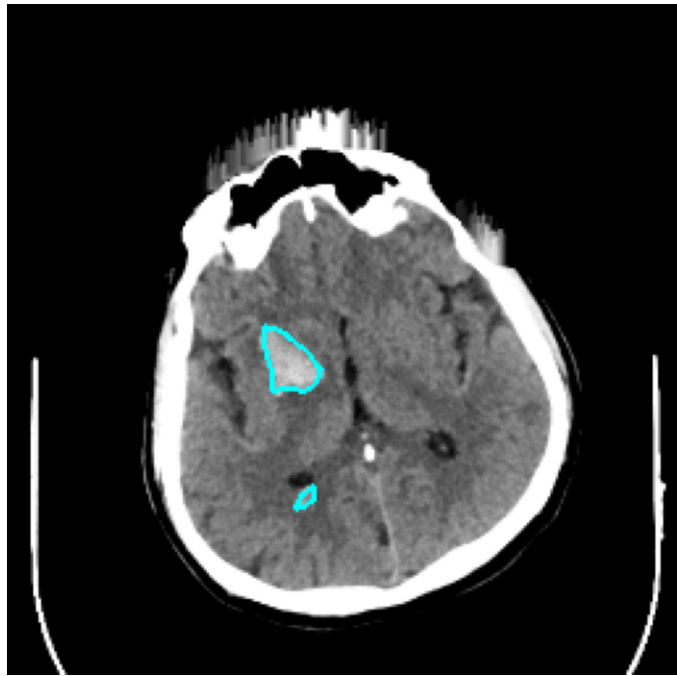

Axial Eval Composite

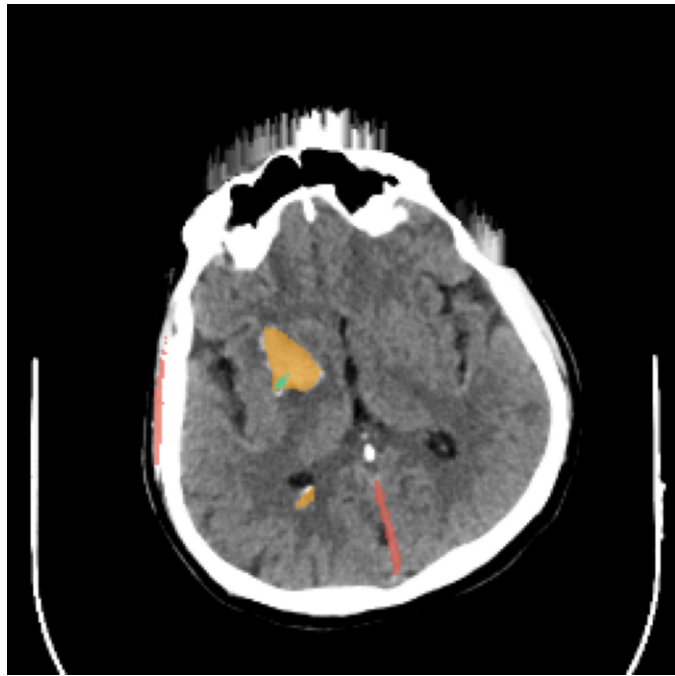

Patient: PHYSIO_0036
Dice: 0.0143 | IoU: 0.0072
Prec: 0.0088 | Rec: 0.0393 | Spec: 0.9984
TP: 58 | FP: 6554 | FN: 1417 | TN: 4186275
GT Vol: 1475 | Pred Vol: 6612
Over-seg: +444.3% | Under-seg: -96.1%

Diagnosis:
Severe over-segmentation; spurious false-positive clusters present.

True Positive (TP)
False Positive (FP)
False Negative (FN)
Ground Truth

Coronal Image



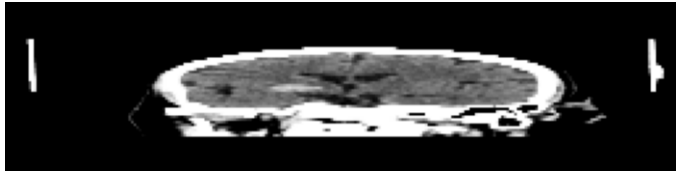

Coronal Ground Truth



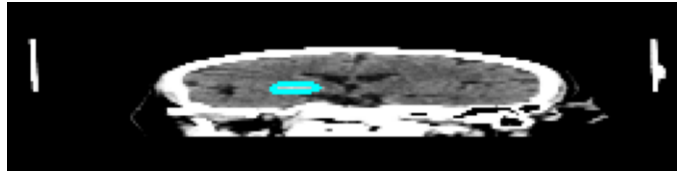

Coronal Eval Composite



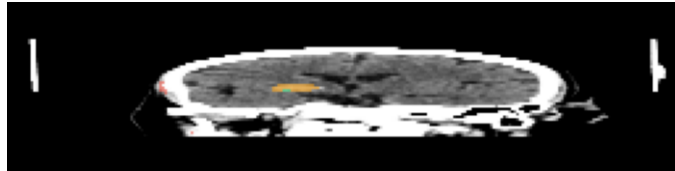

Sagittal Image



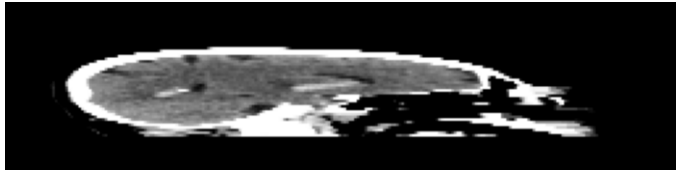

Sagittal Ground Truth



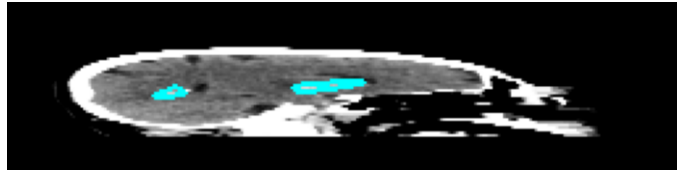

Sagittal Eval Composite

