Axial Image



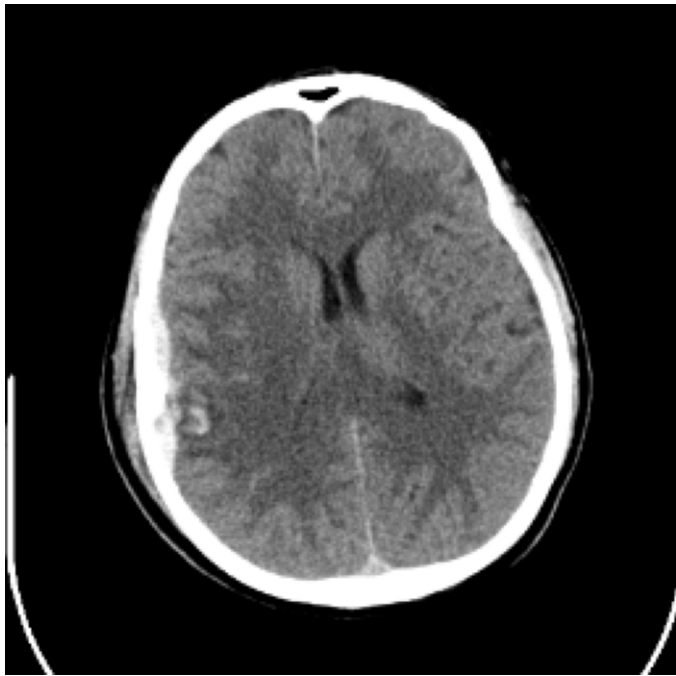

Axial Ground Truth



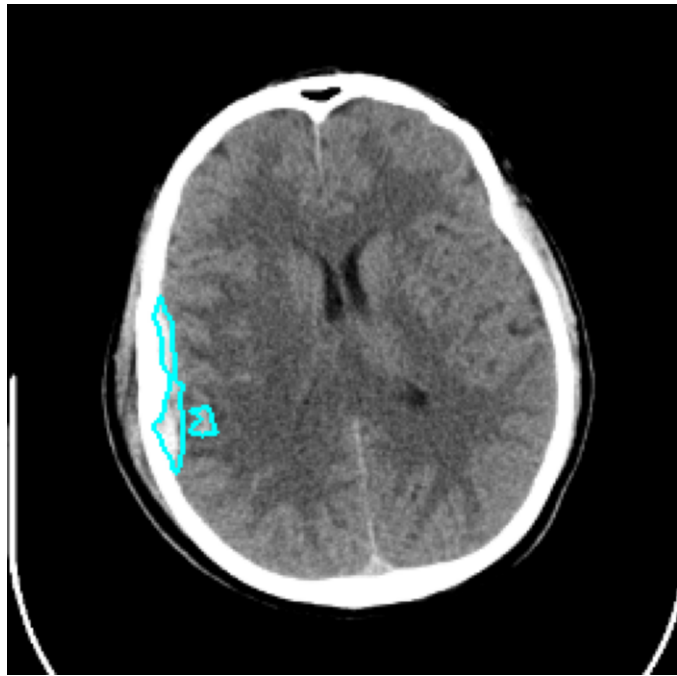

Axial Eval Composite

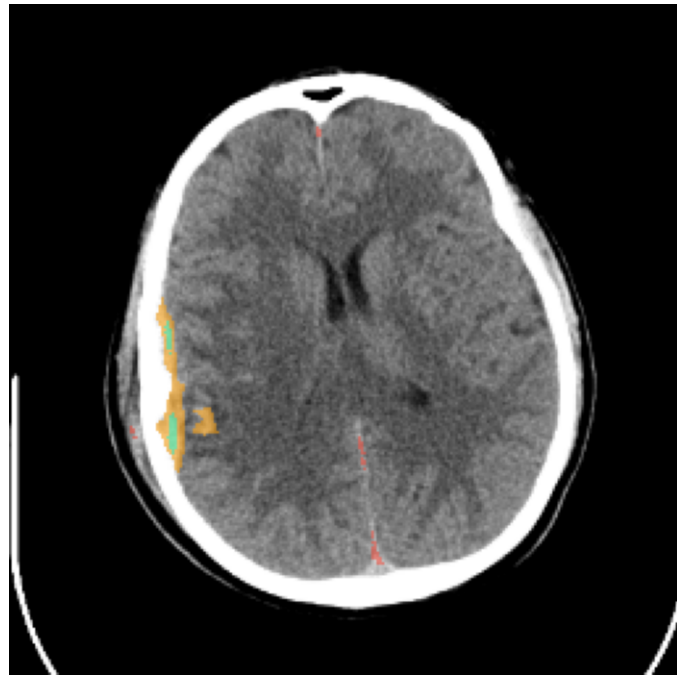

Patient: PHYSIO_0042
Dice: 0.0654 | IoU: 0.0338
Prec: 0.0453 | Rec: 0.1173 | Spec: 0.9990
TP: 201 | FP: 4233 | FN: 1512 | TN: 4188358
GT Vol: 1713 | Pred Vol: 4434
Over-seg: +247.1% | Under-seg: -88.3%

Diagnosis:
Severe over-segmentation; spurious false-positive clusters present.

- True Positive (TP)
- False Positive (FP)
- False Negative (FN)
- Ground Truth

Coronal Image



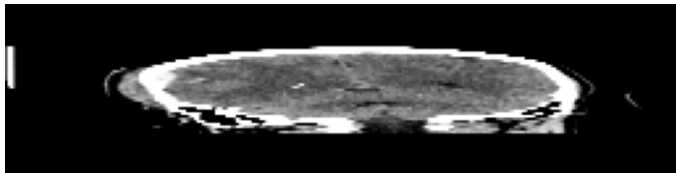

Coronal Ground Truth



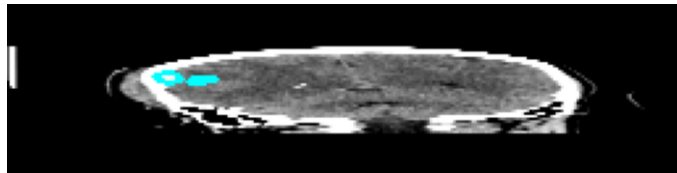

Coronal Eval Composite



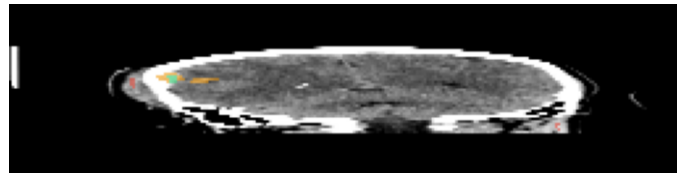

Sagittal Image



Sagittal Ground Truth



Sagittal Eval Composite

