Axial Image



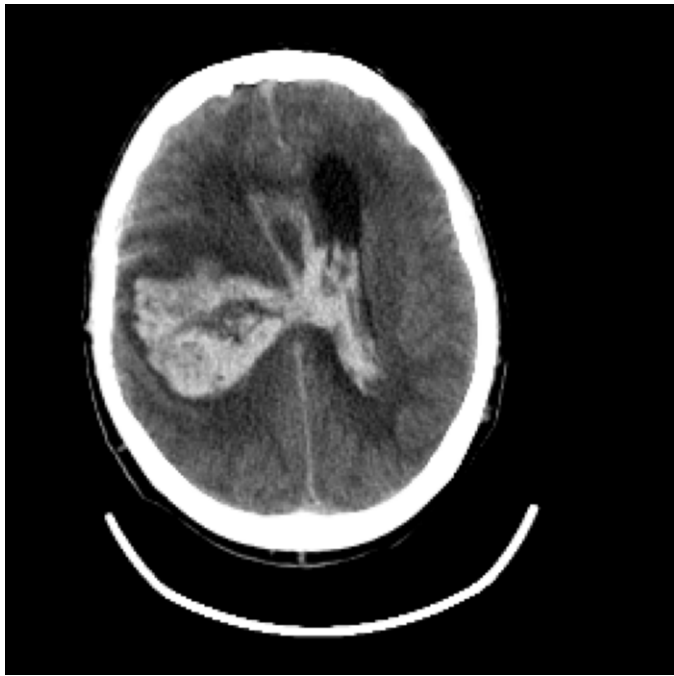

Axial Ground Truth



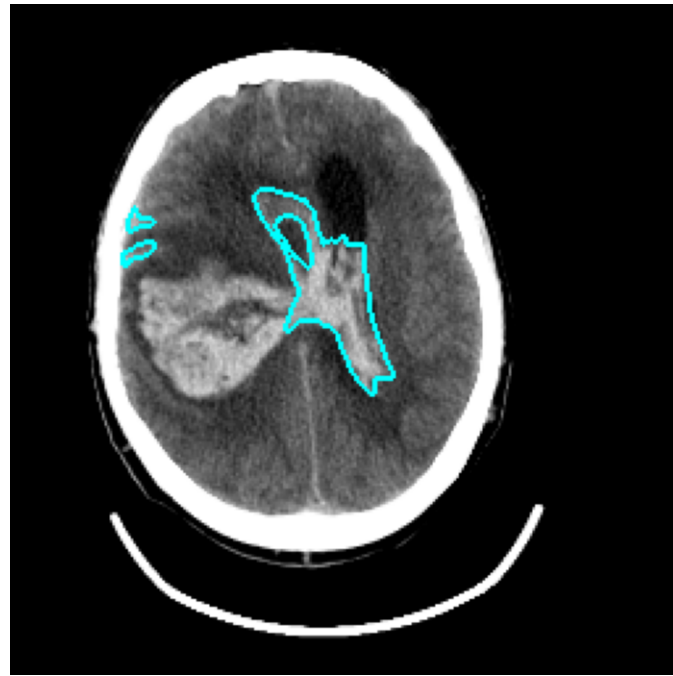

Axial Eval Composite

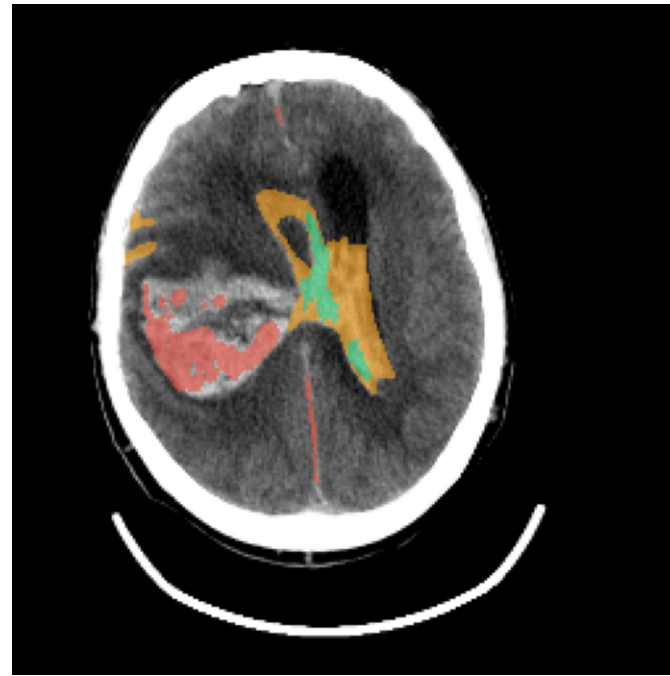

Patient: BHSD_0026
 Dice: 0.1602 | IoU: 0.0871
 Prec: 0.1431 | Rec: 0.1818 | Spec: 0.9970
 TP: 2091 | FP: 12520 | FN: 9409 | TN: 4170284
 GT Vol: 11500 | Pred Vol: 14611
 Over-seg: +108.9% | Under-seg: -81.8%

Diagnosis:
 Severe over-segmentation; spurious false-positive clusters present.

True Positive (TP)
 False Positive (FP)
 False Negative (FN)
 Ground Truth

Coronal Image



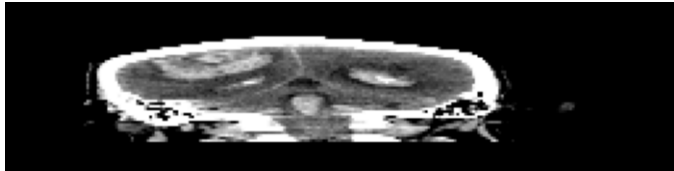

Coronal Ground Truth



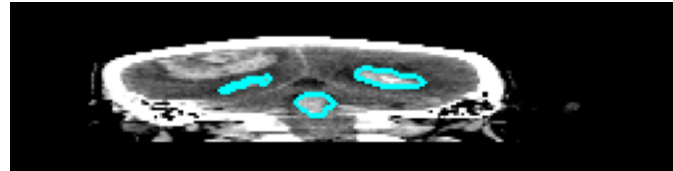

Coronal Eval Composite



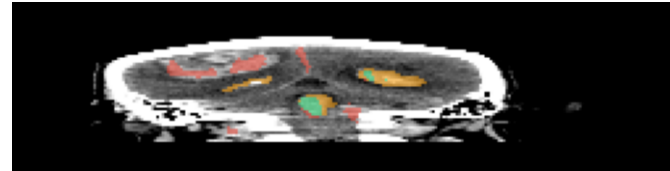

Sagittal Image



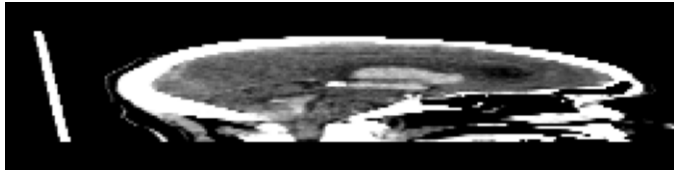

Sagittal Ground Truth



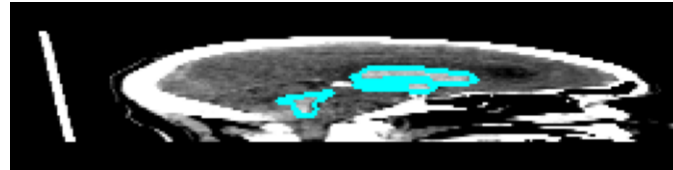

Sagittal Eval Composite

