Axial (+3) Image



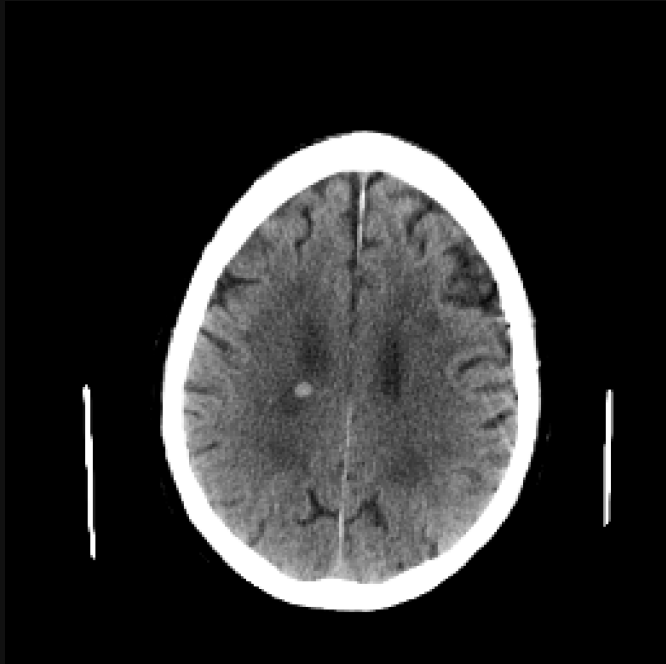

Axial (+3) Ground Truth



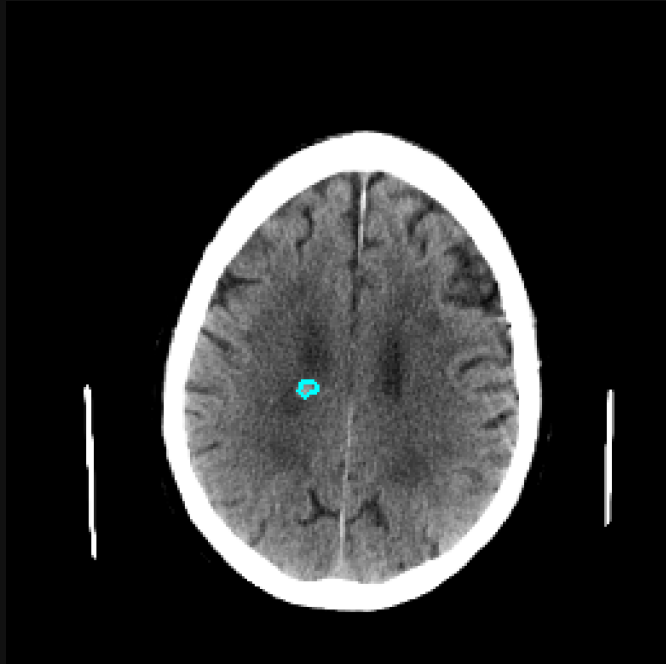

Axial (+3) Eval Composite



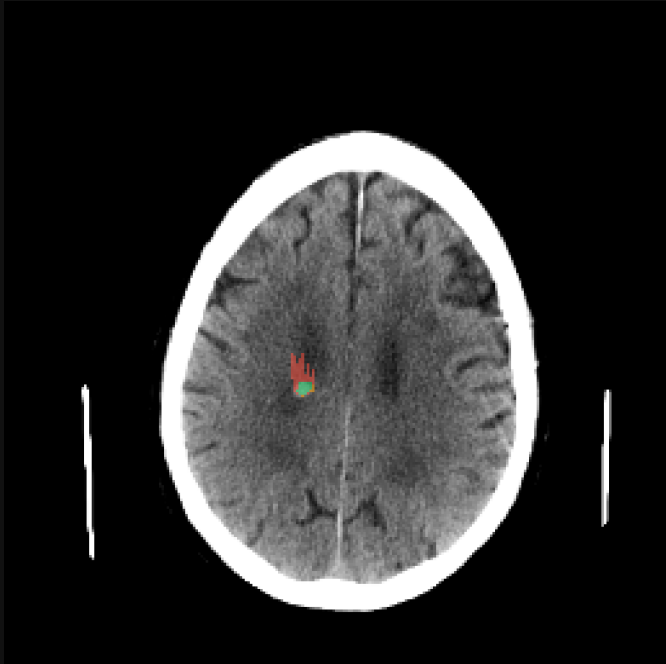

Patient: BHSD_0001
Dice: 0.4097 | IoU: 0.2576
Prec: 0.2850 | Rec: 0.7282 | Spec: 0.9991
TP:1570 FP:3939 FN:586 TN:4188209

GT Vol: 10.28 mL | Pred Vol: 26.27 mL
RVD: +155.5%
HD95: 112.09 mm | ASSD: 33.79 mm

Lesions GT/Pred: 1/16
Lesion Sens/Prec: 1.00/0.07

Optimal Thresh: 0.70 (Dice 0.4609)

Diagnosis:
Severe over-segmentation; spurious false-positive clusters present.
Boundary distance is large (HD95=112.1mm), indicating localized regions
of poor boundary agreement even where bulk overlap looks fine.

Legend:
True Positive
False Positive
False Negative
Ground Truth

Axial (Center) Image



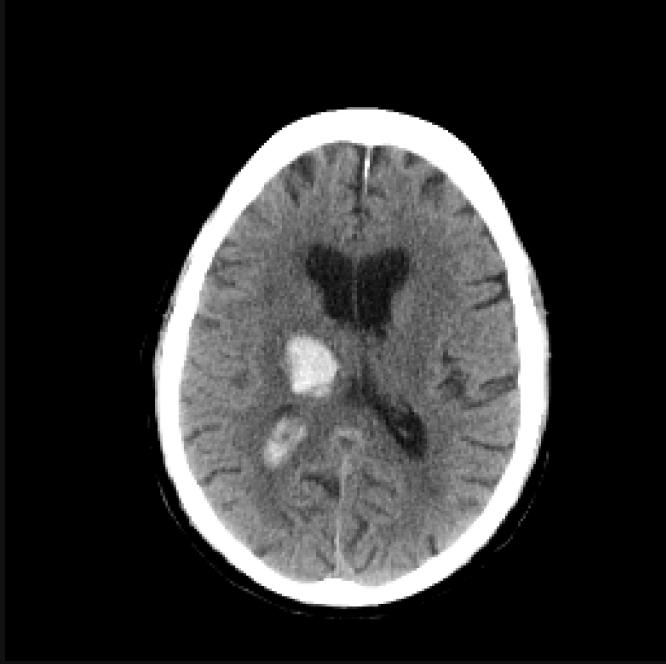

Axial (Center) Ground Truth



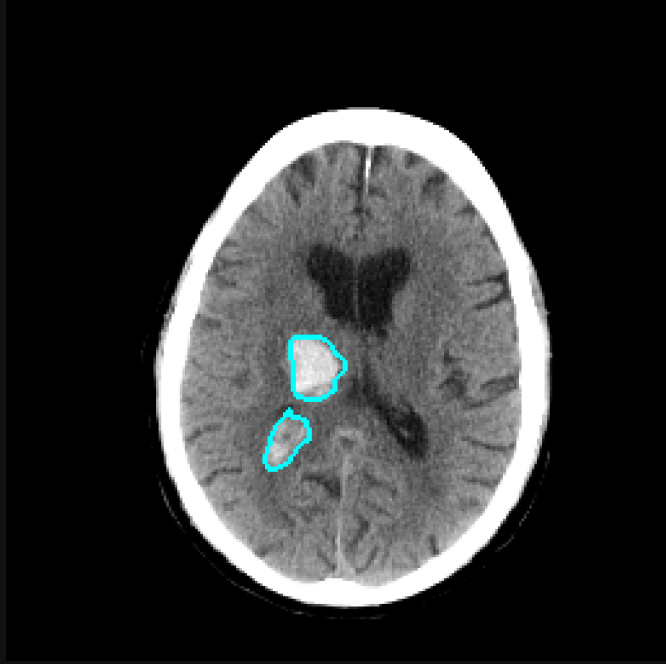

Axial (Center) Eval Composite



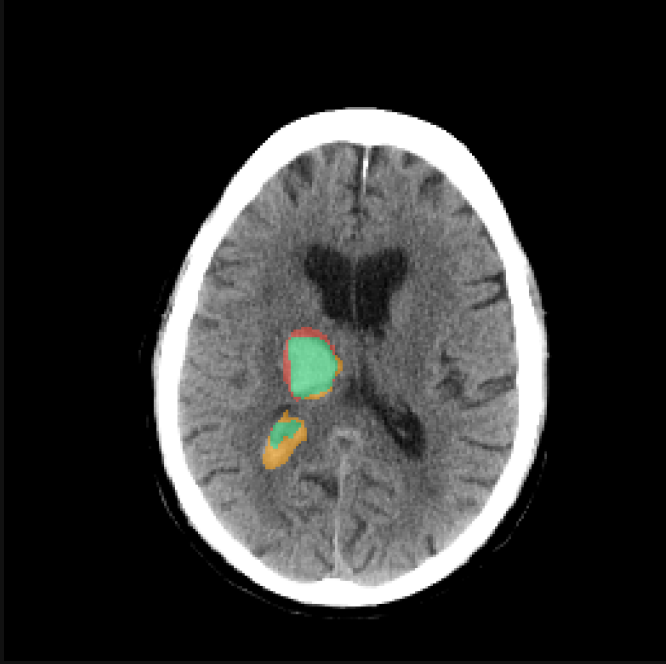

Axial (-3) Image



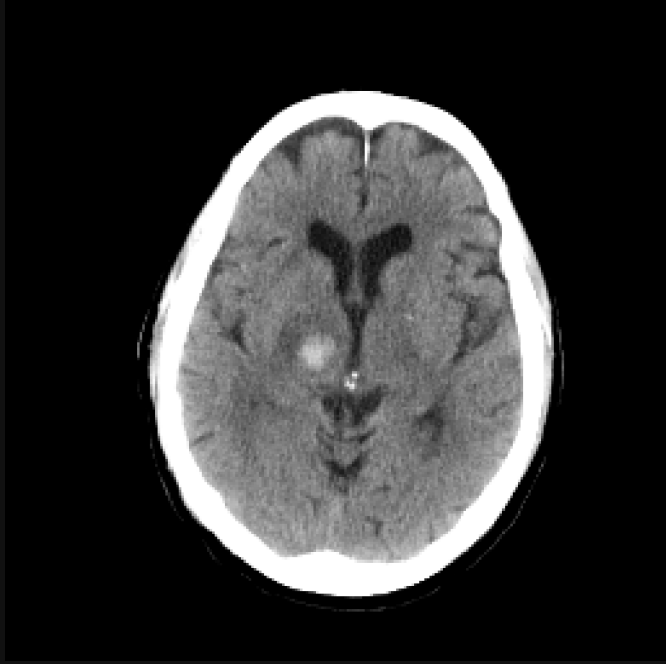

Axial (-3) Ground Truth



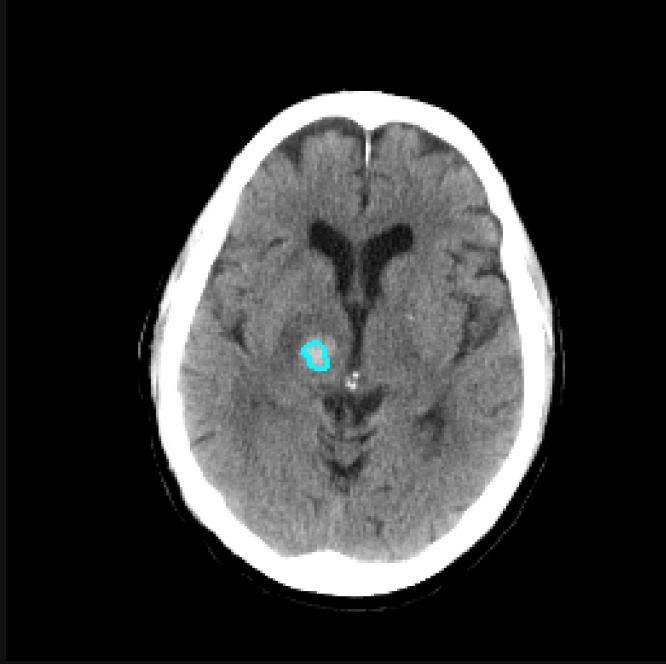

Axial (-3) Eval Composite

