Axial (+3) Image



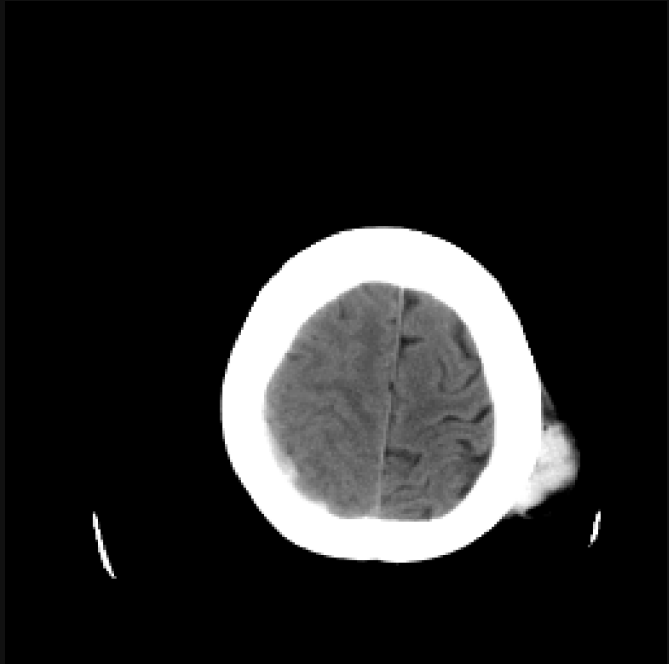

Axial (+3) Ground Truth



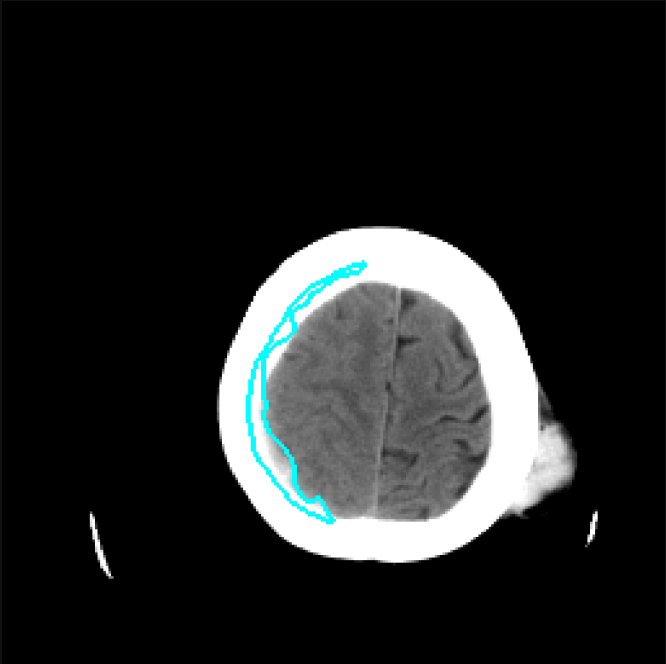

Axial (+3) Eval Composite



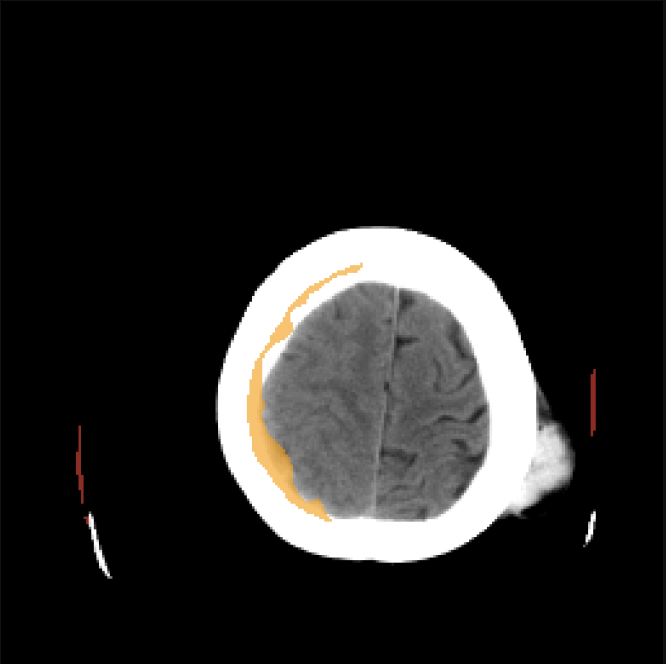

Patient: BHSD_0002
Dice: 0.0499 | IoU: 0.0256
Prec: 0.0885 | Rec: 0.0347 | Spec: 0.9994
TP:249 FP:2564 FN:6923 TN:4184568

GT Vol: 34.20 mL | Pred Vol: 13.41 mL
RVD: -60.8%
HD95: 109.02 mm | ASSD: 66.15 mm

Lesions GT/Pred: 1/7
Lesion Sens/Prec: 0.00/0.00

Optimal Thresh: 0.30 (Dice 0.0601)

Diagnosis:
Severe under-segmentation; missed significant hemorrhage volume.
Boundary distance is large (HD95=109.0mm), indicating localized regions of poor boundary agreement even where bulk overlap looks fine.

False Positive
False Negative
Ground Truth

Axial (Center) Image



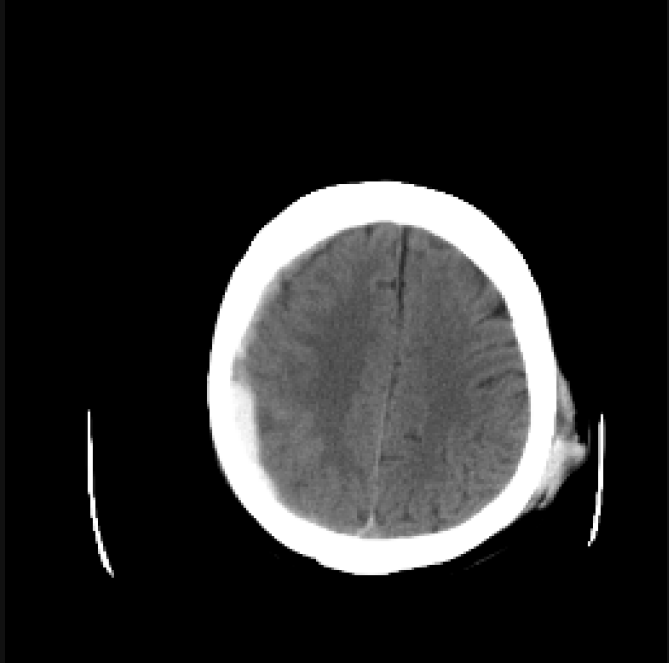

Axial (Center) Ground Truth



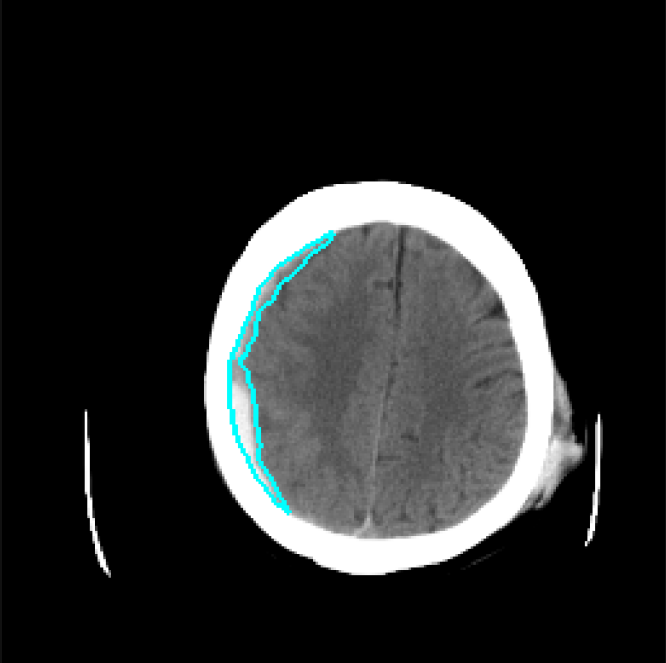

Axial (Center) Eval Composite



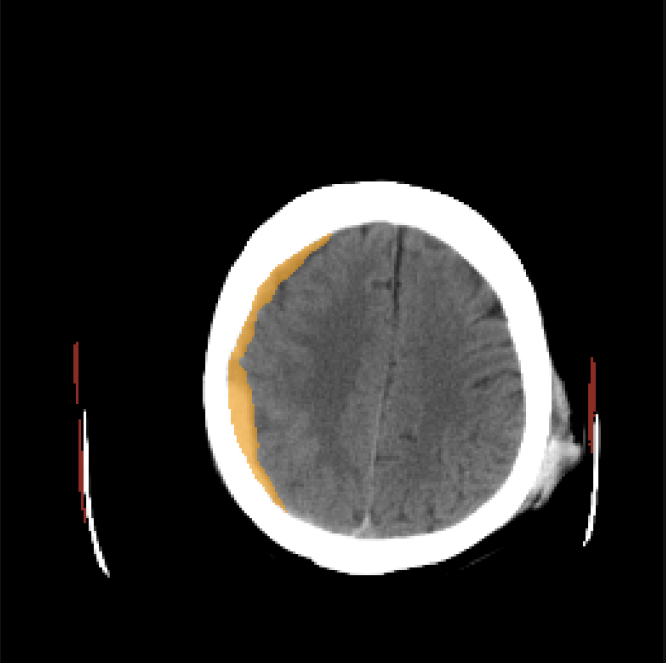

Axial (-3) Image



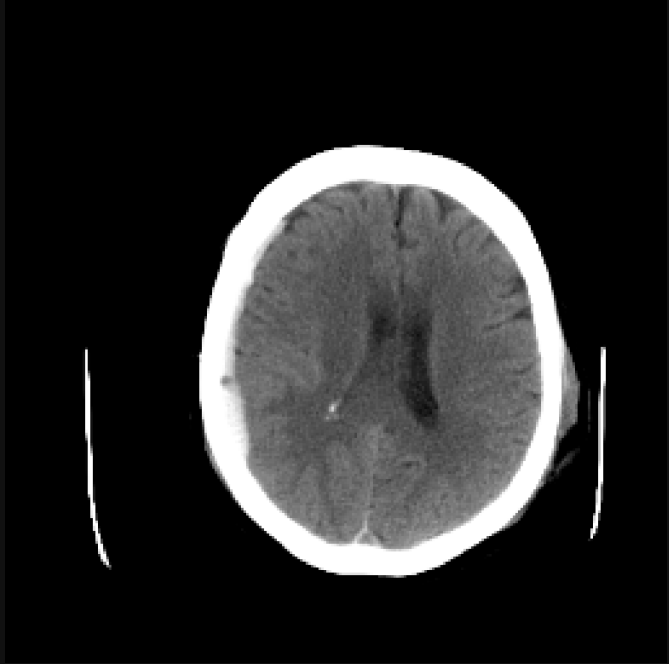

Axial (-3) Ground Truth



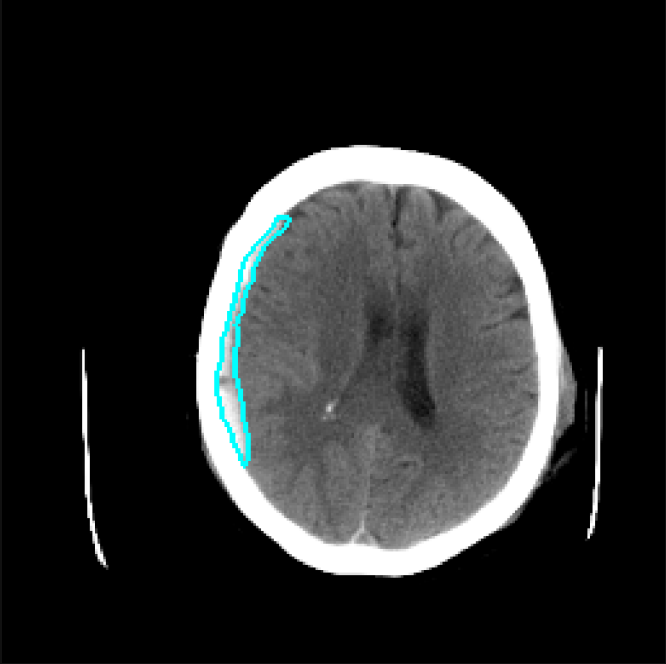

Axial (-3) Eval Composite

