Axial (+3) Image



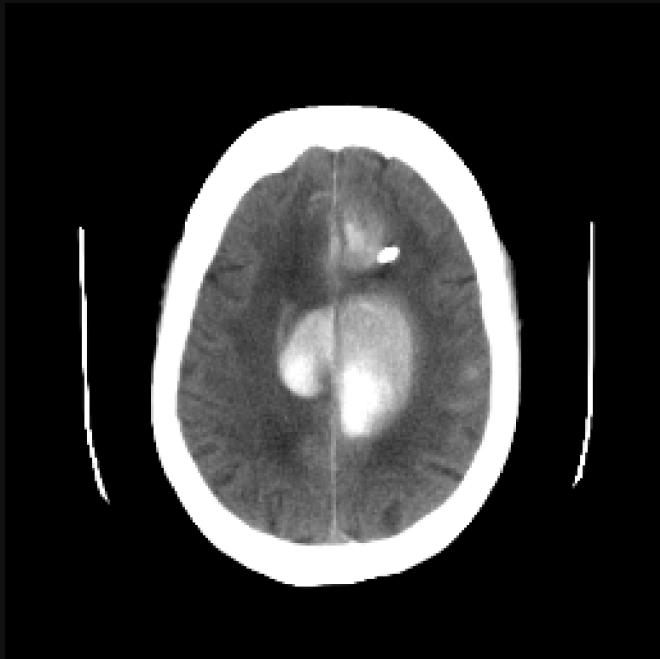

Axial (+3) Ground Truth



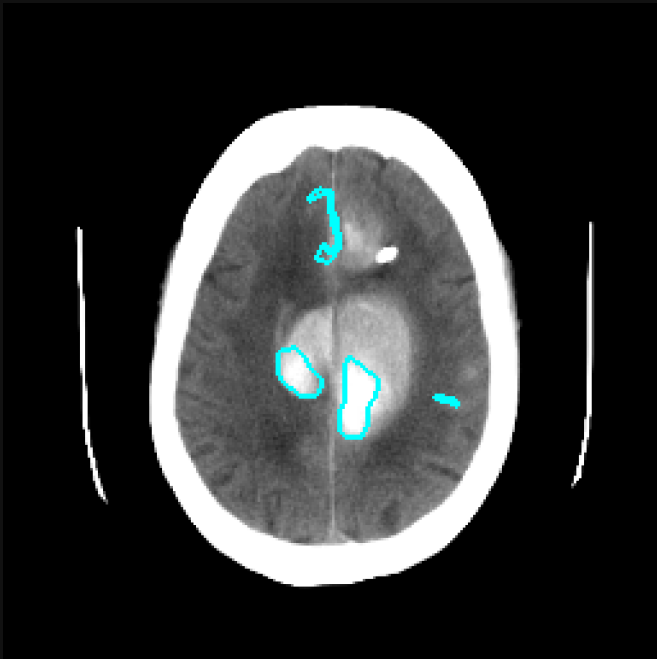

Axial (+3) Eval Composite



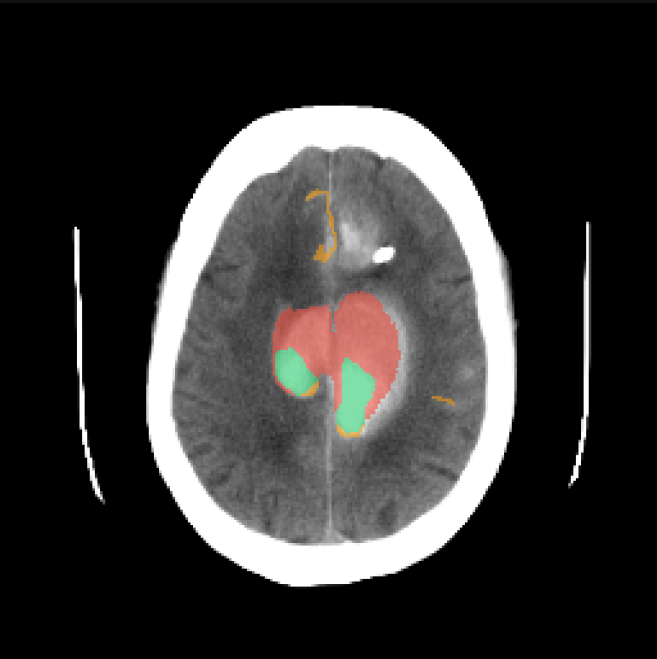

Patient: BHSD_0003
Dice: 0.5846 | IoU: 0.4130
Prec: 0.4719 | Rec: 0.7680 | Spec: 0.9975
TP:9395 FP:10513 FN:2838 TN:4171558

GT Vol: 58.33 mL | Pred Vol: 94.93 mL
RVD: +62.7%
HD95: 32.36 mm | ASSD: 6.59 mm

Lesions GT/Pred: 7/3
Lesion Sens/Prec: 0.14/0.33

Optimal Thresh: 0.70 (Dice 0.5968)

Diagnosis:
Severe over-segmentation; spurious false-positive clusters present.
Multi-focal case: missed 6 of 7 distinct hemorrhage foci entirely, despite
detrimental false overlap on the detected ones. Boundary distance is
large (HD95=32.4mm), indicating localized regions of substantial
disagreement even where bulk overlap looks fine.

Legend:
True Positive
False Positive
False Negative
Ground Truth

Axial (Center) Image



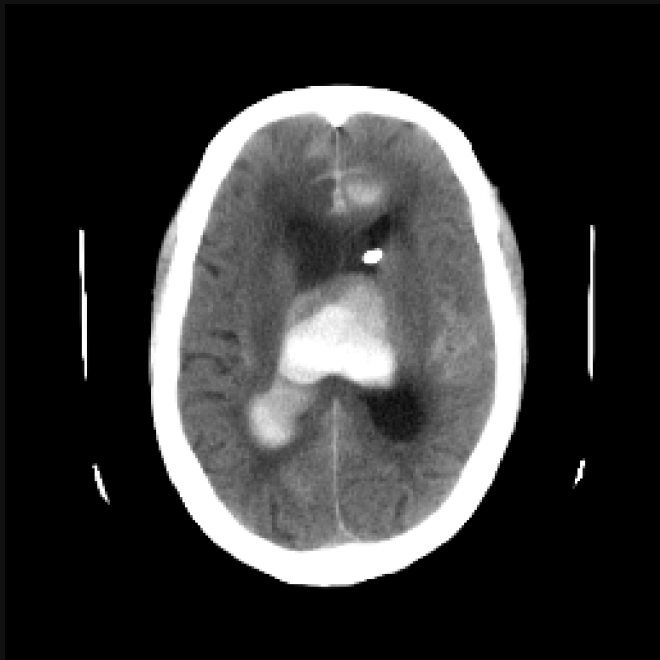

Axial (Center) Ground Truth



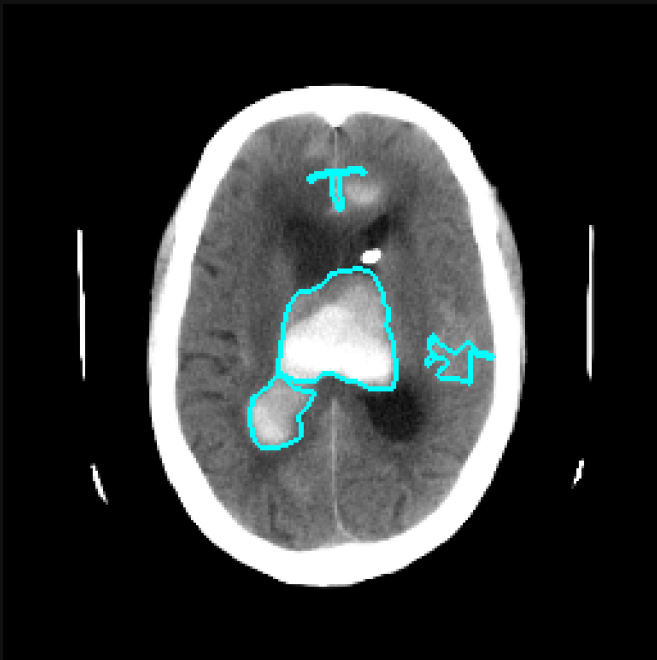

Axial (Center) Eval Composite



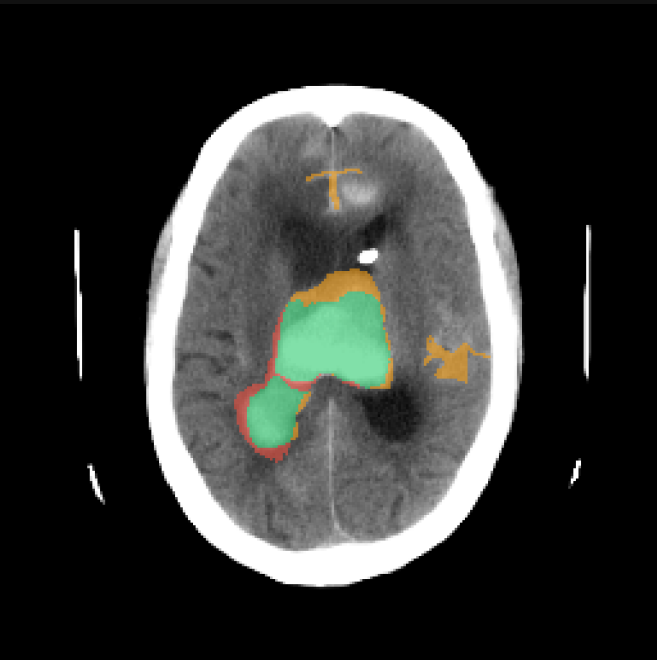

Axial (-3) Image



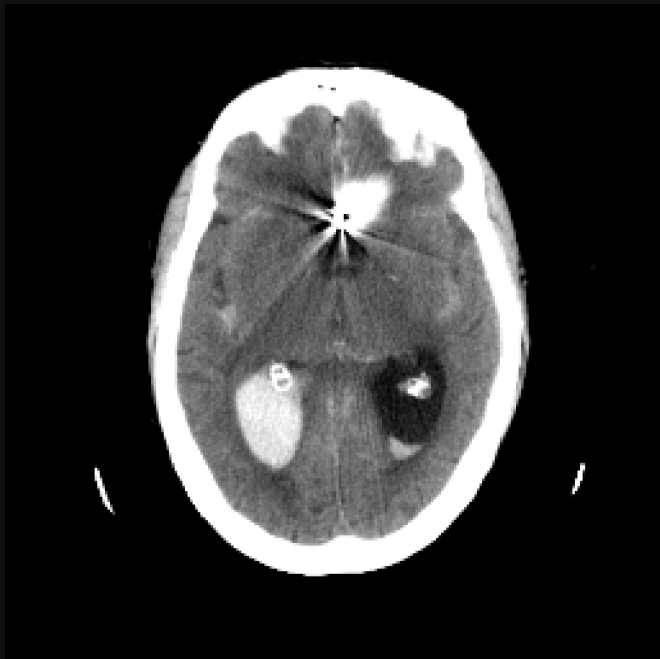

Axial (-3) Ground Truth



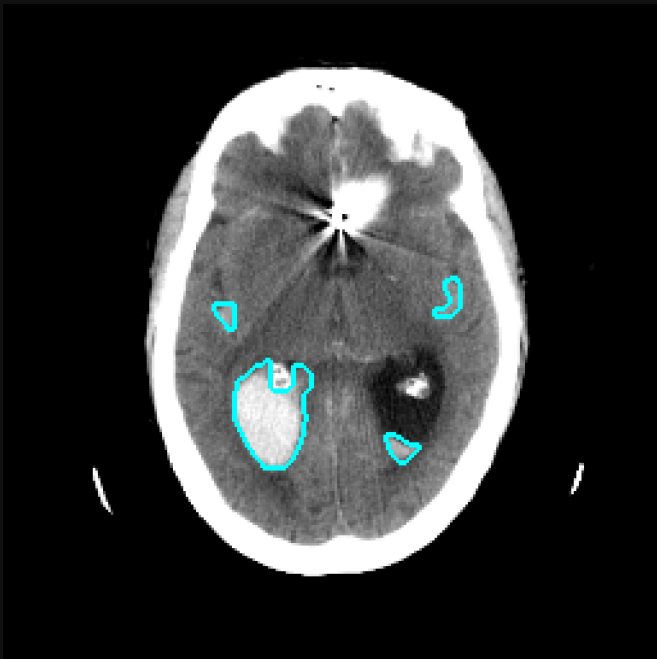

Axial (-3) Eval Composite

