Axial (+3) Image



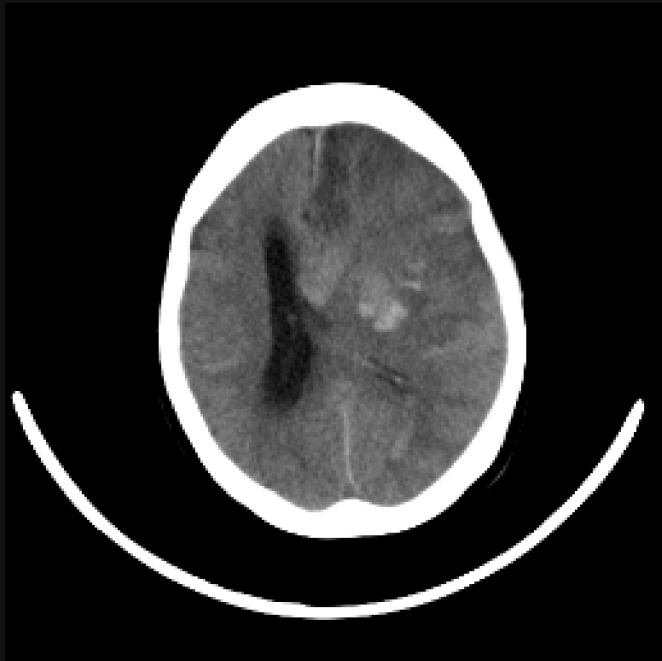

Axial (+3) Ground Truth



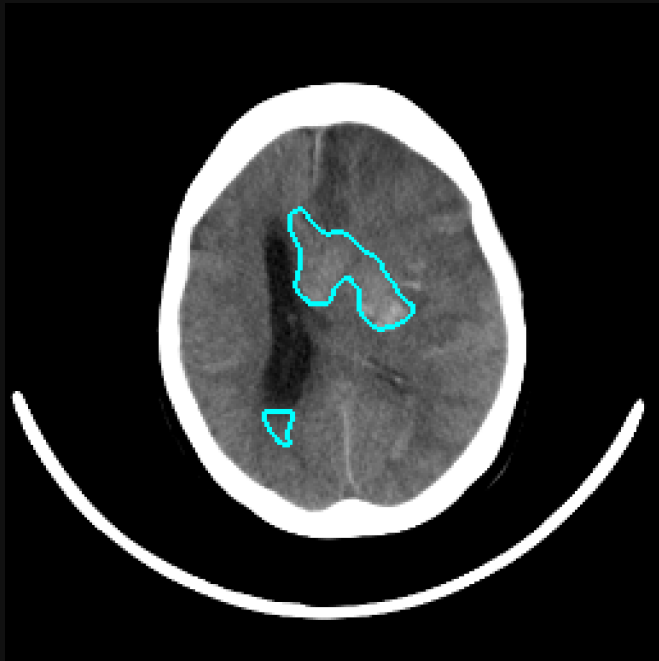

Axial (+3) Eval Composite



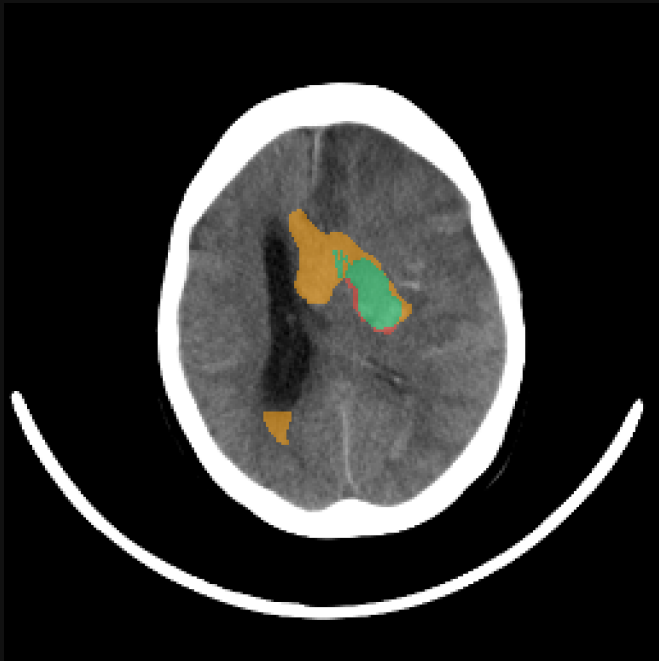

Patient: BHSD_0004
Dice: 0.5988 | IoU: 0.4273
Prec: 0.7314 | Rec: 0.5069 | Spec: 0.9996
TP:4441 FP:1631 FN:4320 TN:4183912

GT Vol: 41.78 mL | Pred Vol: 28.95 mL
RVD: -30.7%
HD95: 47.65 mm | ASSD: 3.49 mm

Lesions GT/Pred: 2/3
Lesion Sens/Prec: 0.50/0.33

Optimal Thresh: 0.30 (Dice 0.6040)

Diagnosis:
Tendency toward under-segmentation; missing lesion boundaries.
Multi-focal case: missed 1 of 2 distinct hemorrhage foci entirely, despite close false positive overlap on the detected ones. Boundary distance is large (HD95=47.7mm), indicating localized regions of substantial disagreement even where bulk overlap looks fine.

Legend:
Green: True Positive
Red: False Positive
Blue: False Negative
Red: Ground Truth

Axial (Center) Image



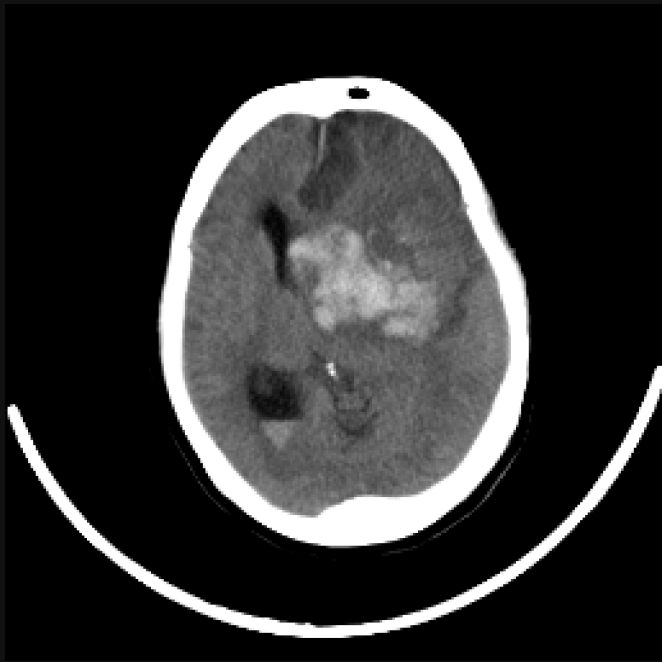

Axial (Center) Ground Truth



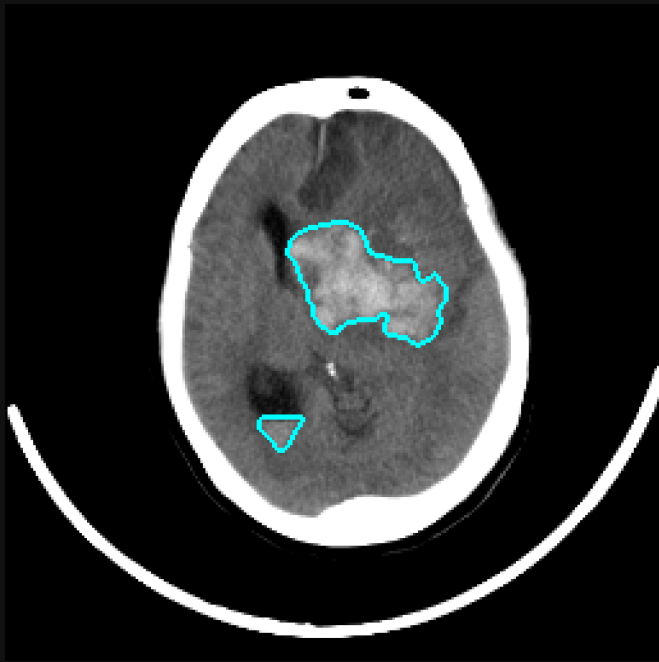

Axial (Center) Eval Composite



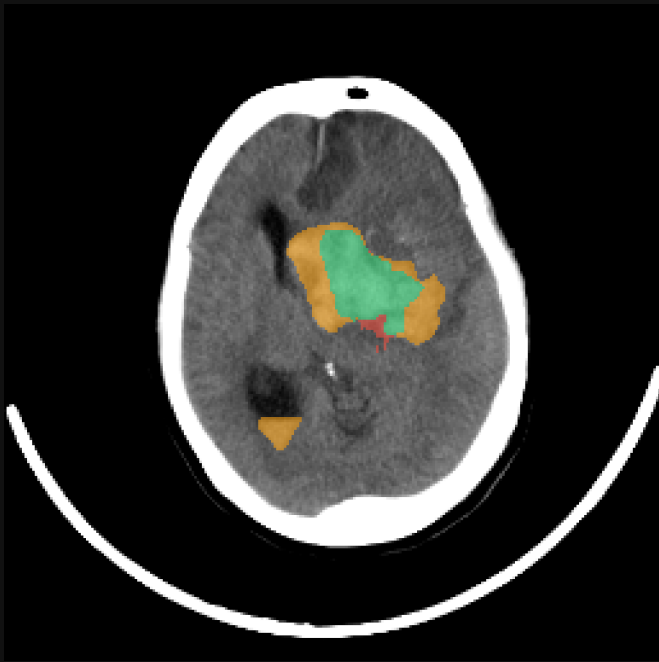

Axial (-3) Image



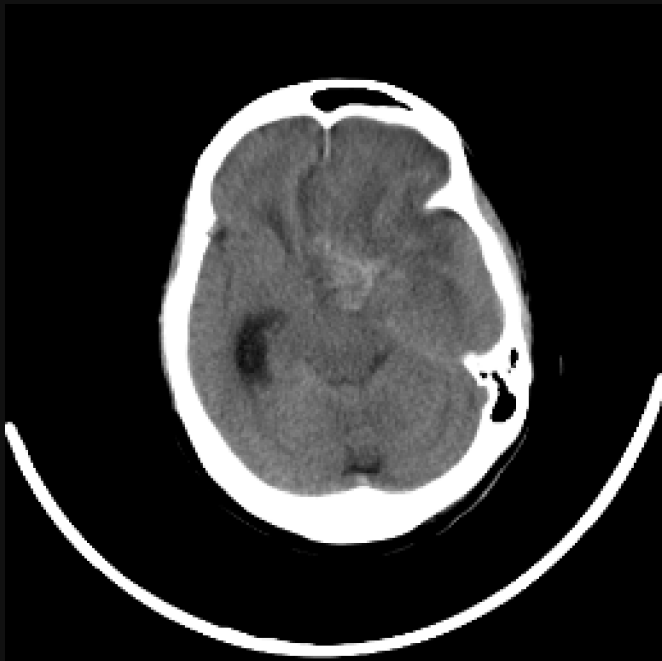

Axial (-3) Ground Truth



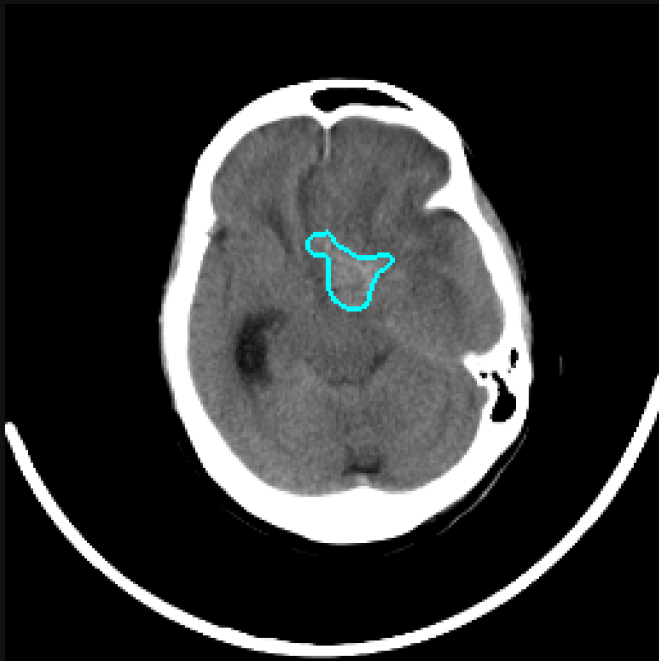

Axial (-3) Eval Composite

