

Axial (+3) Image



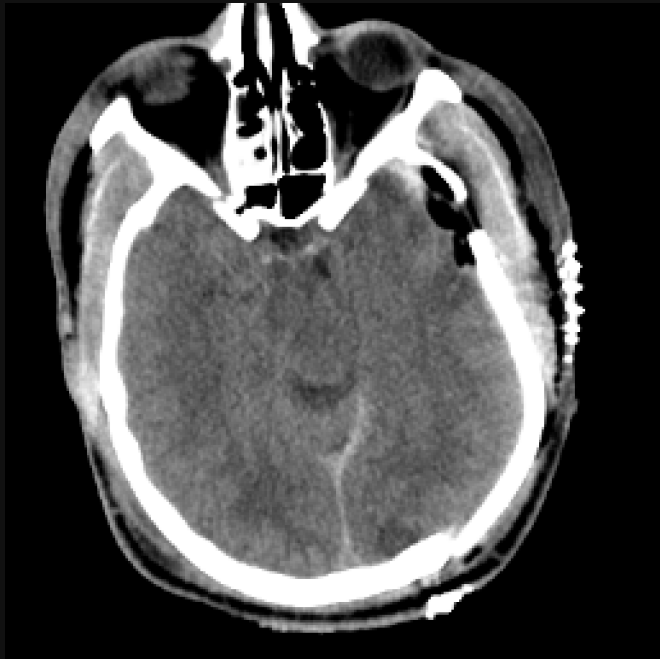

Axial (+3) Ground Truth



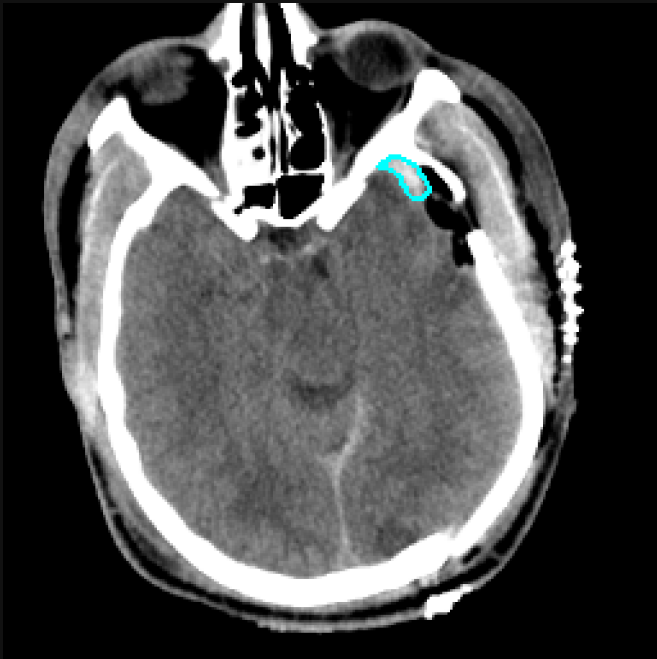

Axial (+3) Eval Composite



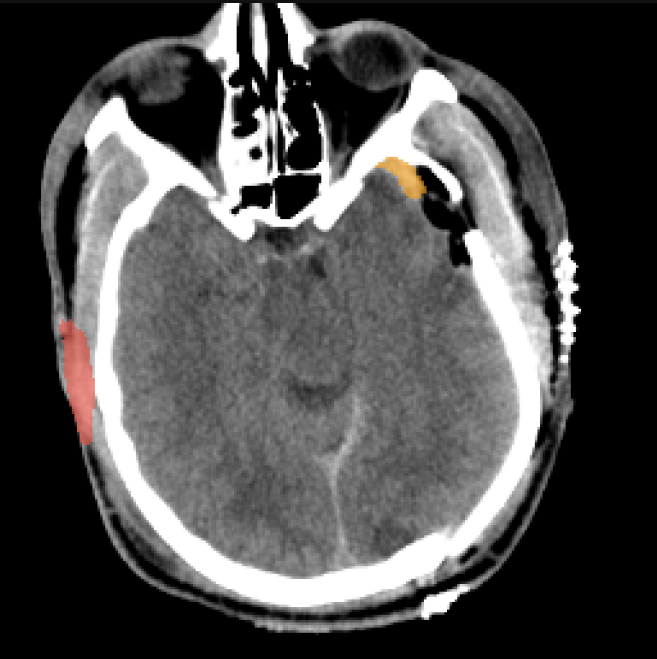

Patient: BHSD_0005
Dice: 0.0000 | IoU: 0.0000
Prec: 0.0000 | Rec: 0.0000 | Spec: 0.9984
TP:0 FP:6510 FN:1928 TN:4185866

GT Vol: 5.88 mL | Pred Vol: 19.87 mL
RVD: +237.7%
HD95: 59.17 mm | ASSD: 29.08 mm

Lesions GT/Pred: 3/3
Lesion Sens/Prec: 0.00/0.00

Optimal Thresh: 0.30 (Dice 0.0000)

Diagnosis:
Severe over-segmentation; spurious false-positive clusters present.
Multi-focal case: missed 3 of 3 distinct hemorrhage foci entirely, despite
detrimental false overlap on the detected ones. Boundary distance is
large (HD95=59.2mm), indicating localized regions of substantial
disagreement even where bulk overlap looks fine.

True Positive
False Positive
False Negative
Ground Truth

Axial (Center) Image



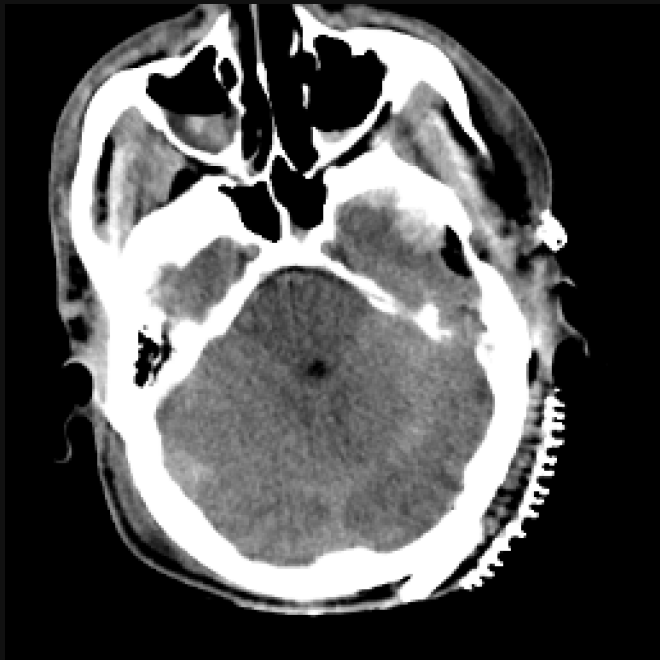

Axial (Center) Ground Truth



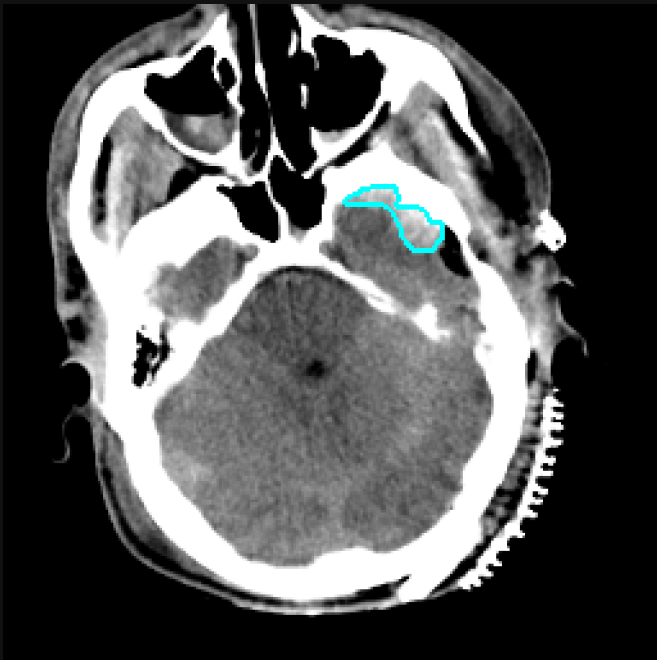

Axial (Center) Eval Composite



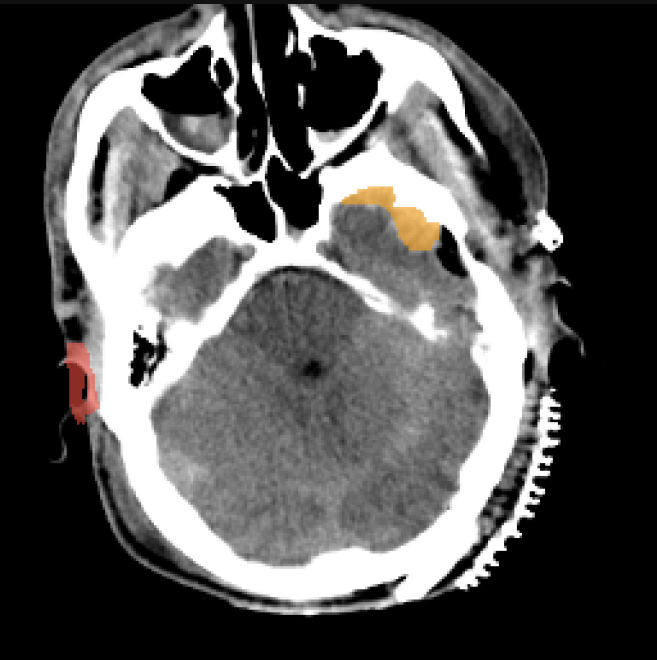

Axial (-3) Image



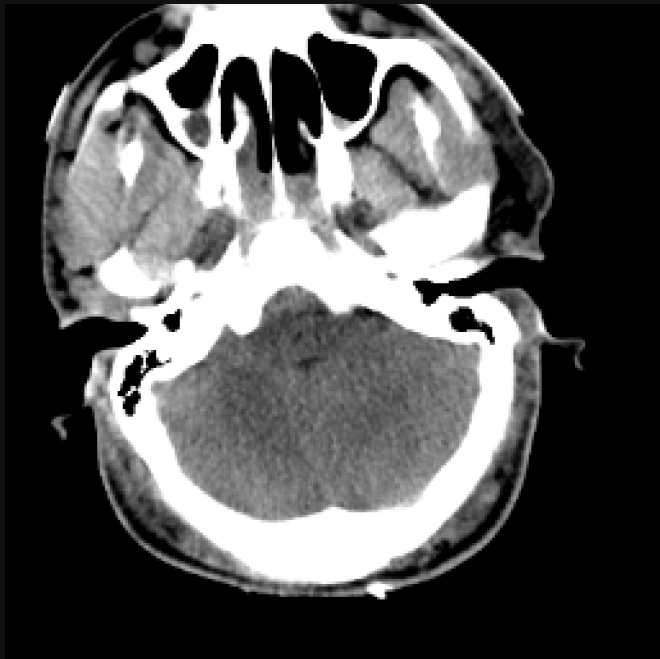

Axial (-3) Ground Truth



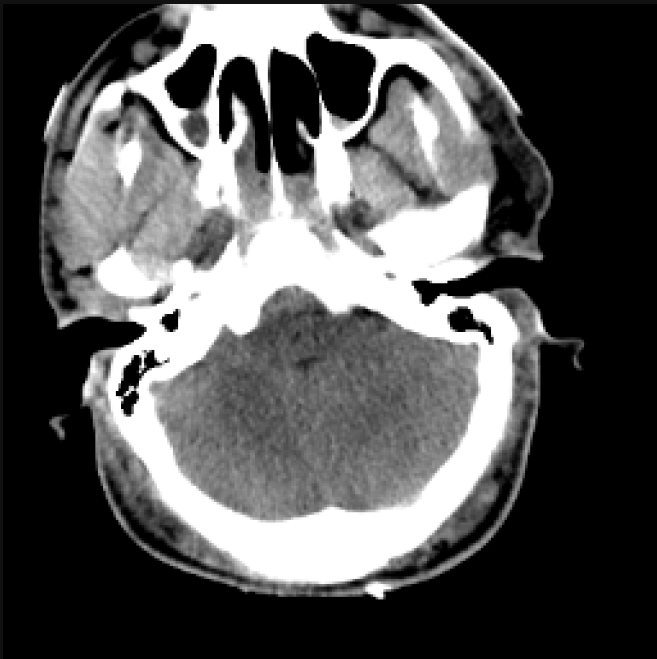

Axial (-3) Eval Composite

