Axial (+3) Image



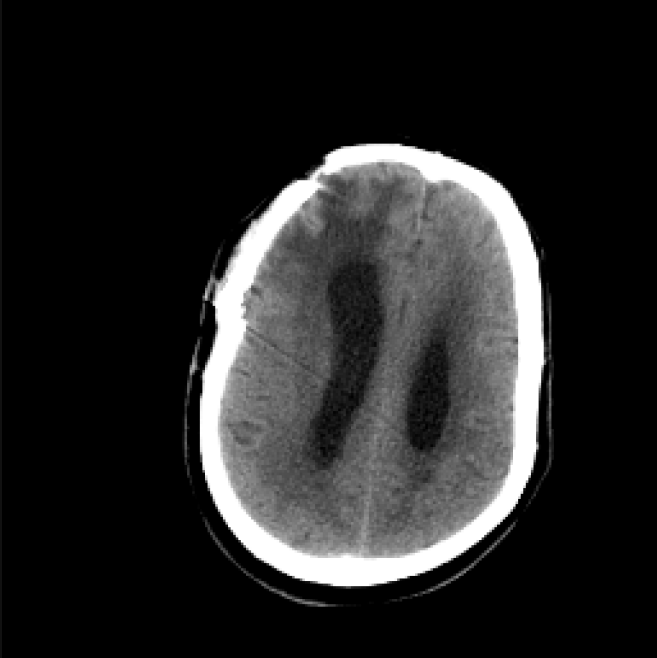

Axial (+3) Ground Truth



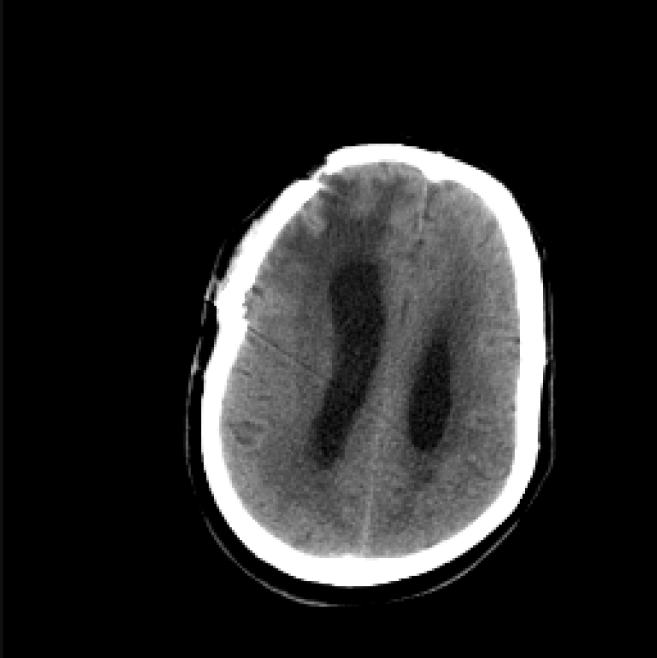

Axial (+3) Eval Composite



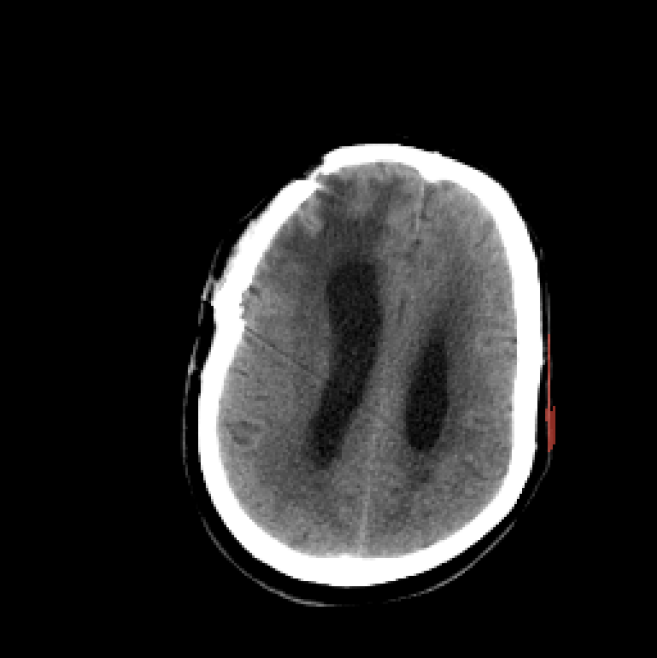

Patient: BHSD_0006
Dice: 0.3337 | IoU: 0.2003
Prec: 0.2278 | Rec: 0.6233 | Spec: 0.9987
TP:1585 FP:5372 FN:958 TN:4186389

GT Vol: 12.13 mL | Pred Vol: 33.17 mL
RVD: +173.6%
HD95: 69.82 mm | ASSD: 38.18 mm

Lesions GT/Pred: 5/4
Lesion Sens/Prec: 0.20/0.25

Optimal Thresh: 0.70 (Dice 0.3627)

Diagnosis:
Severe over-segmentation; spurious false-positive clusters present.
Multi-focal case: missed 4 of 5 distinct hemorrhage foci entirely, despite
detrimental false overlap on the detected ones. Boundary distance is
large (HD95=69.8mm), indicating localized regions of substantial
disagreement even where bulk overlap looks fine.

Legend:
True Positive
False Positive
False Negative
Ground Truth

Axial (Center) Image



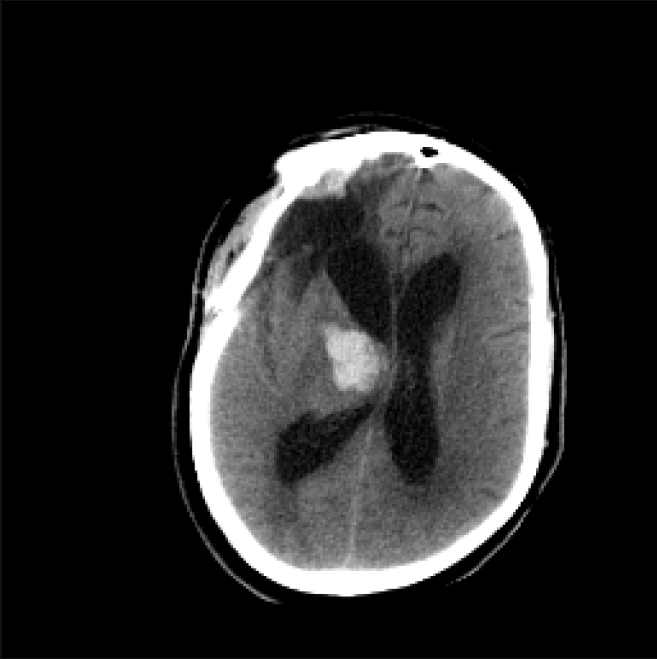

Axial (Center) Ground Truth



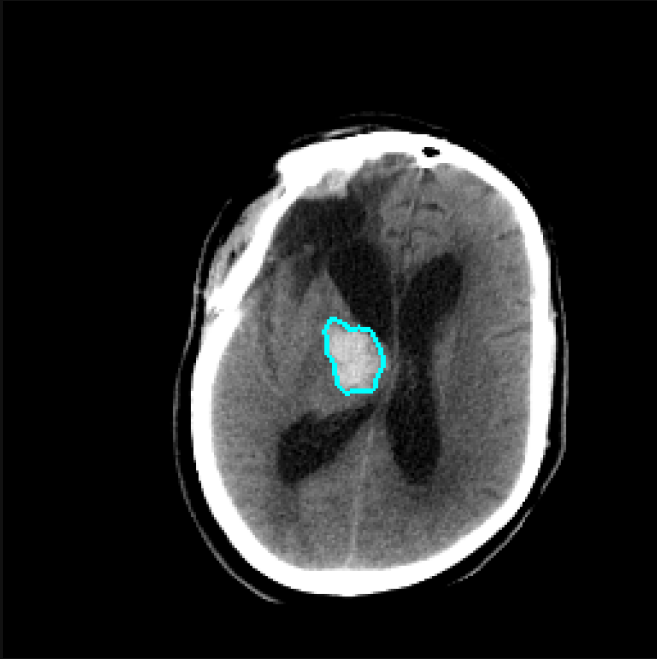

Axial (Center) Eval Composite



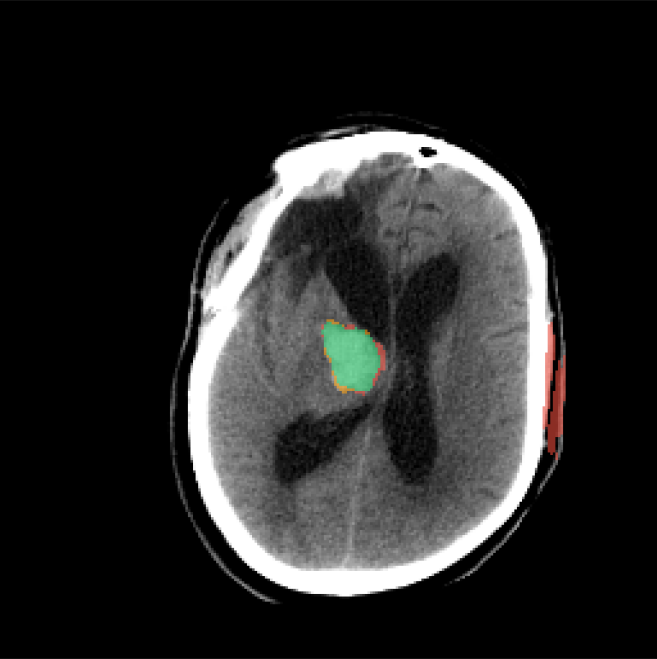

Axial (-3) Image



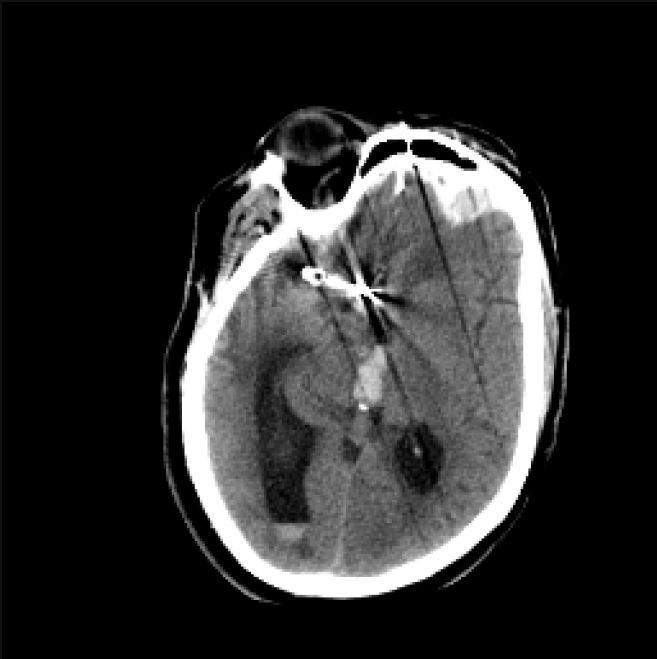

Axial (-3) Ground Truth



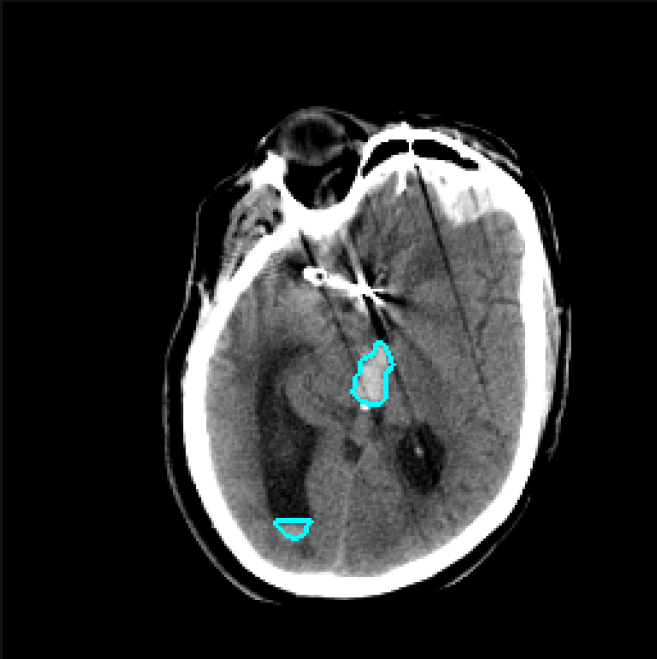

Axial (-3) Eval Composite

