

Axial (+3) Image



Axial (+3) Ground Truth



Axial (+3) Eval Composite



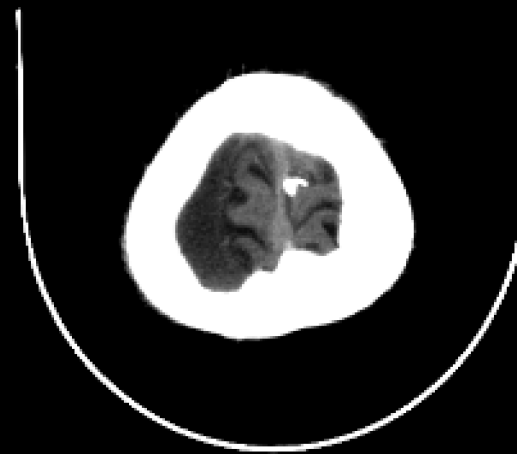

Patient: BHSD_0007
Dice: 0.1223 | IoU: 0.0651
Prec: 0.3682 | Rec: 0.0733 | Spec: 0.9990
TP:2323 FP:3986 FN:29361 TN:4158634

GT Vol: 151.08 mL | Pred Vol: 30.08 mL
RVD: -80.1%
HD95: 81.03 mm | ASSD: 35.28 mm

Lesions GT/Pred: 5/8
Lesion Sens/Prec: 0.00/0.00

Optimal Thresh: 0.30 (Dice 0.1289)

Diagnosis:
Severe under-segmentation; missed significant hemorrhage volume.
Model False Positives missed 5 of 5 distinct hemorrhage foci entirely, despite
Model False Negatives overlap on the detected ones. Boundary distance is
large (HD95 = 81.0mm), indicating localized regions of substantial
disagreement even where bulk overlap looks fine.

Axial (Center) Image



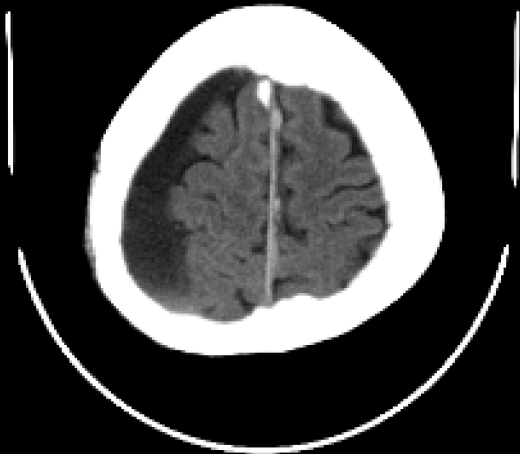

Axial (Center) Ground Truth



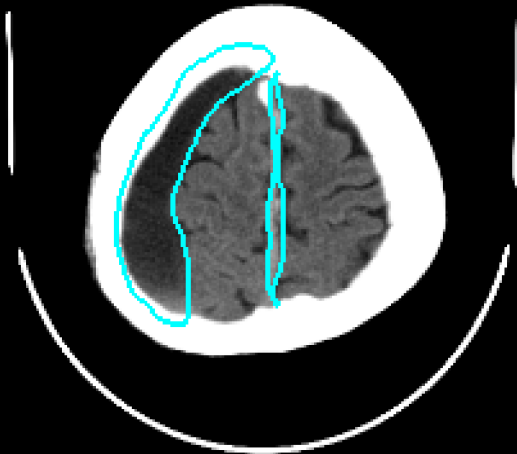

Axial (Center) Eval Composite



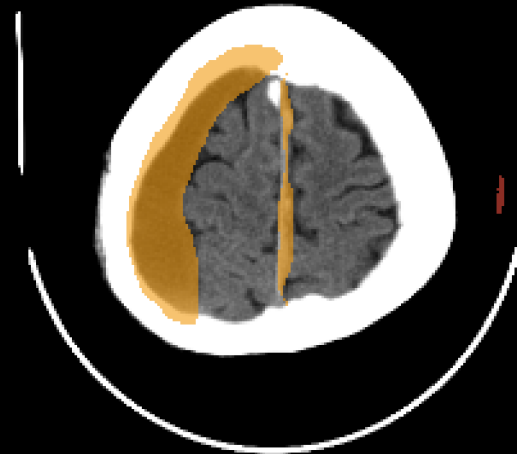

Axial (-3) Image



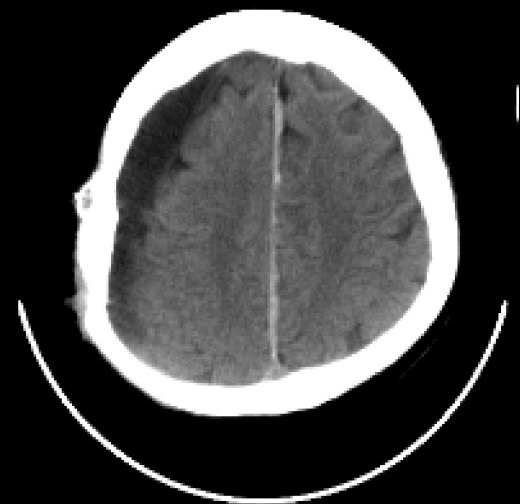

Axial (-3) Ground Truth



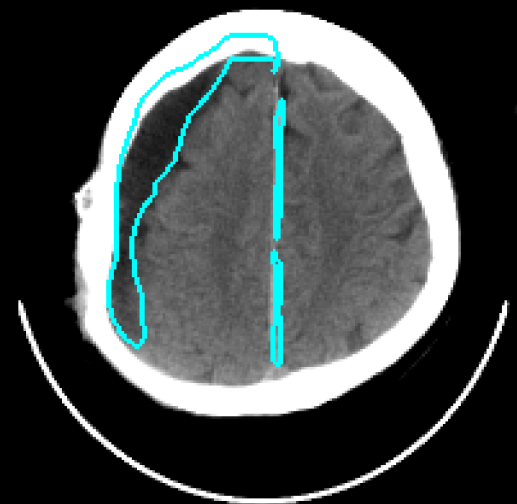

Axial (-3) Eval Composite

