Axial (+3) Image



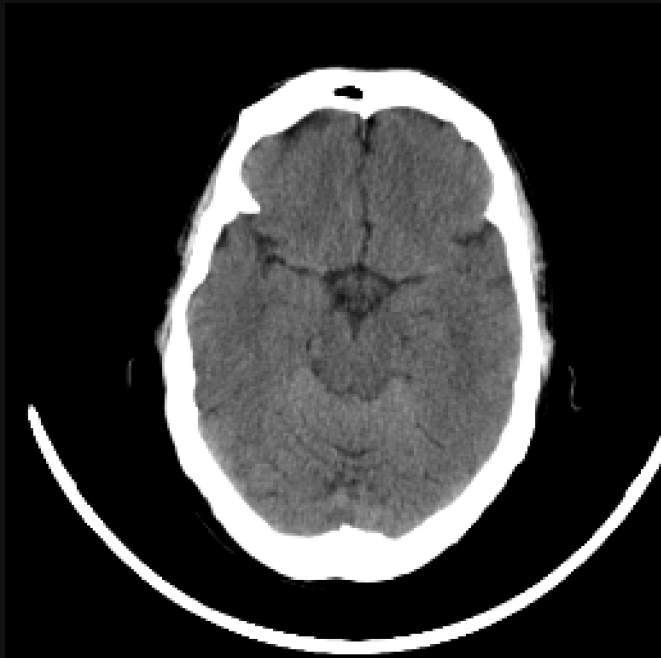

Axial (+3) Ground Truth



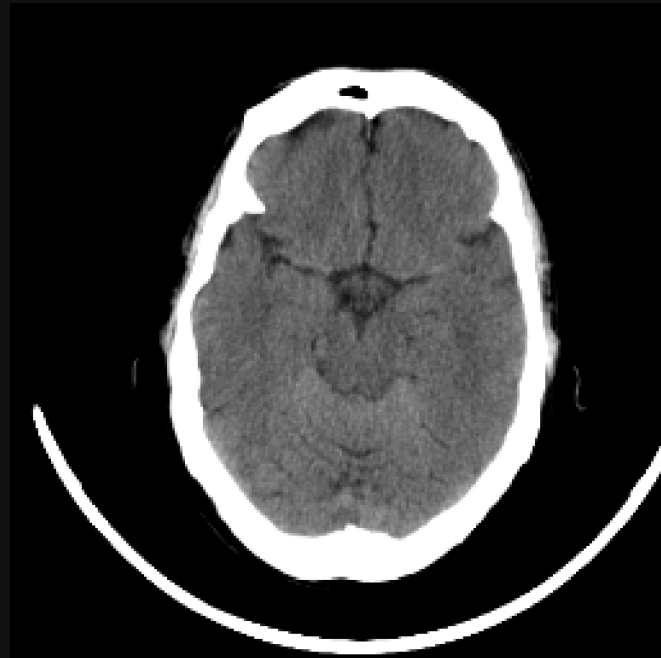

Axial (+3) Eval Composite



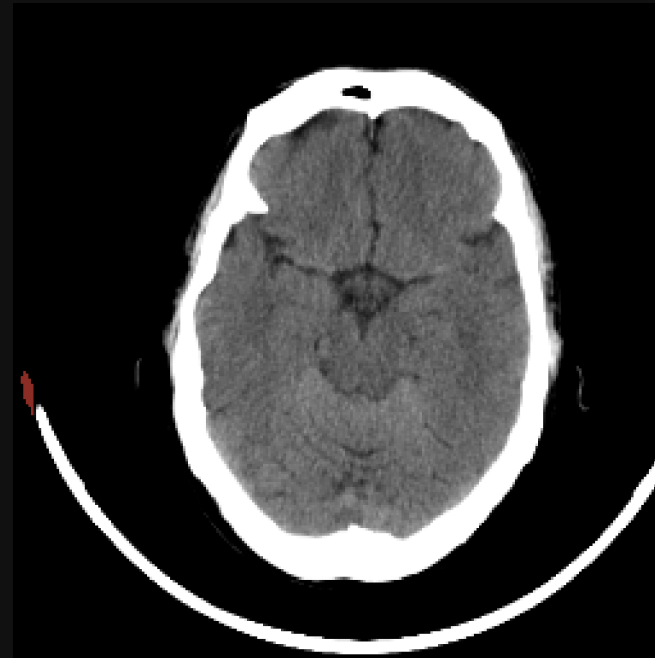

Patient: BHSD_0008
 Dice: 0.5626 | IoU: 0.3914
 Prec: 0.5671 | Rec: 0.5581 | Spec: 0.9998
 TP:1301 FP:993 FN:1030 TN:4190980

GT Vol: 11.12 mL | Pred Vol: 10.94 mL
 RVD: -1.6%
 HD95: 124.93 mm | ASSD: 52.41 mm

Lesions GT/Pred: 1/2
 Lesion Sens/Prec: 1.00/0.50

Optimal Thresh: 0.70 (Dice 0.6073)

Diagnosis:
 Moderate agreement with mixed boundary discrepancies. Boundary distance is large (HD95=124.9mm), indicating localized regions of substantial disagreement even where bulk overlap looks fine.

True Positive
 False Positive
 False Negative
 Ground Truth

Axial (Center) Image



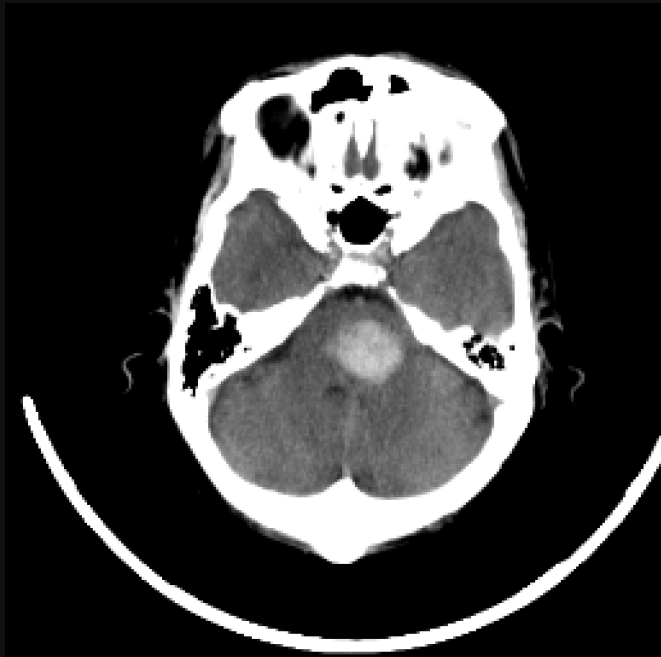

Axial (Center) Ground Truth



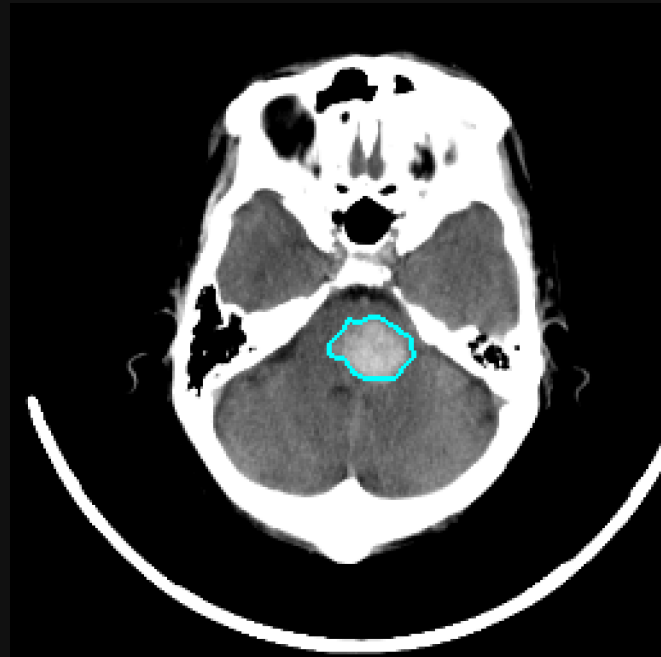

Axial (Center) Eval Composite



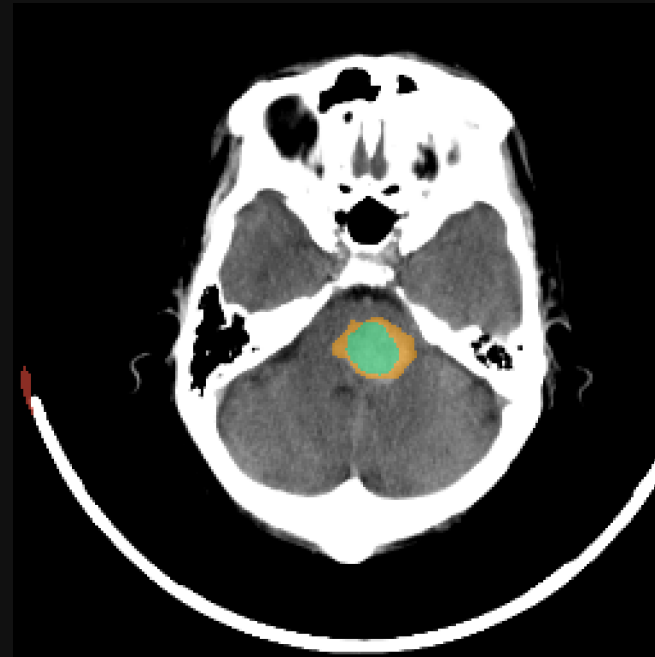

Axial (-3) Image



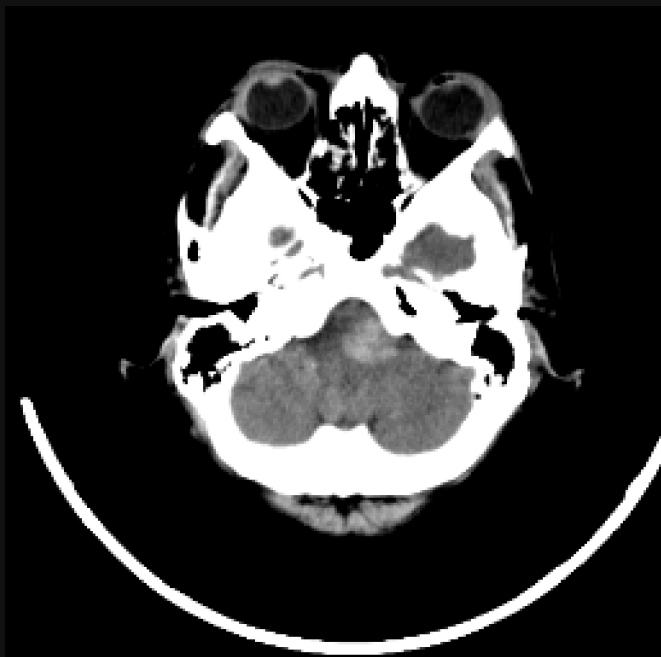

Axial (-3) Ground Truth



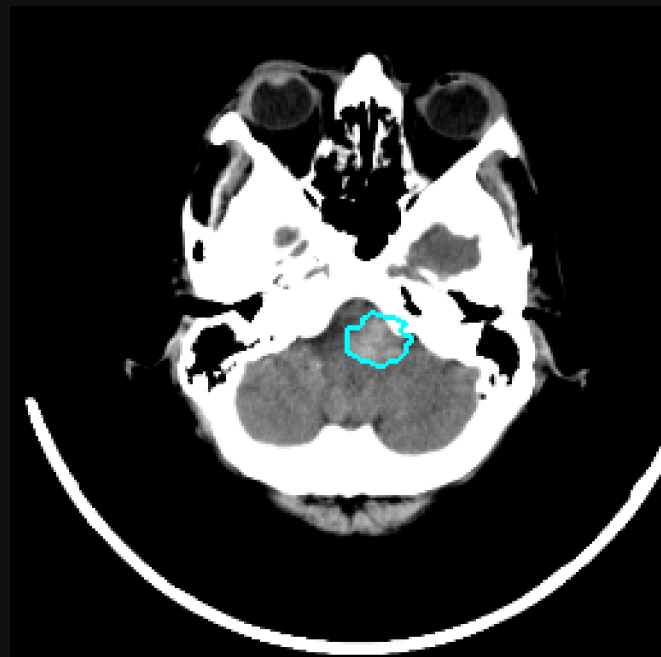

Axial (-3) Eval Composite

