Axial (+3) Image



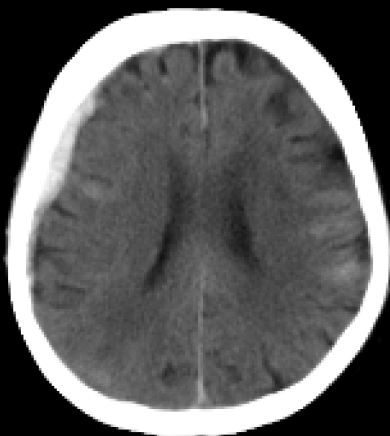

Axial (+3) Ground Truth



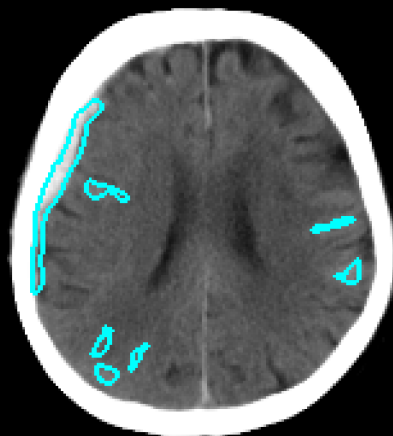

Axial (+3) Eval Composite



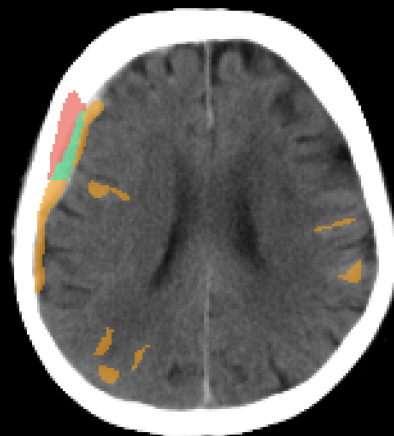

Patient: BHSD\_0010  
Dice: 0.3030 | IoU: 0.1786  
Prec: 0.4991 | Rec: 0.2176 | Spec: 0.9997  
TP:1364 FP:1369 FN:4905 TN:4186666

GT Vol: 29.89 mL | Pred Vol: 13.03 mL  
RVD: -56.4%  
HD95: 43.18 mm | ASSD: 2.45 mm

Lesions GT/Pred: 15/6  
Lesion Sens/Prec: 0.07/0.20

Optimal Thresh: 0.30 (Dice 0.3047)

Diagnosis:  
Severe under-segmentation; missed significant hemorrhage volume.  
Multi-focal case: Missed 14 of 15 distinct hemorrhage foci entirely, despite  
distant pixel-level overlap on the detected ones. Boundary distance is large  
(HD95=43.2mm), indicating localized regions of substantial disagreement  
even where bulk overlap looks fine.

Legend:  
True Positive  
False Positive  
False Negative  
Ground Truth

Axial (Center) Image



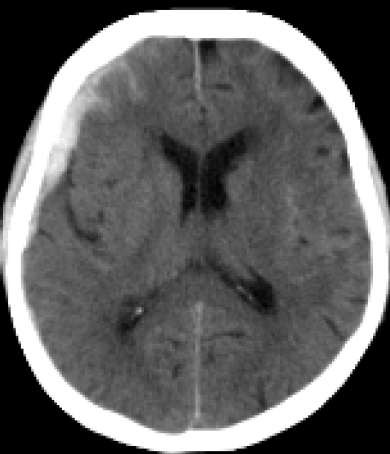

Axial (Center) Ground Truth



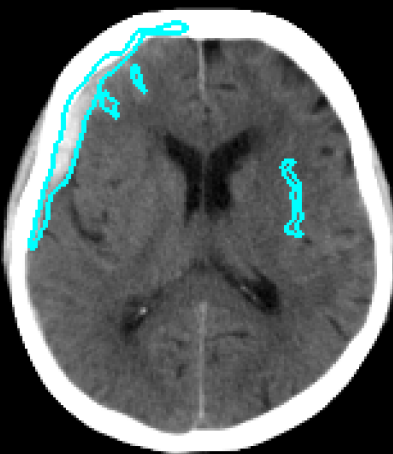

Axial (Center) Eval Composite



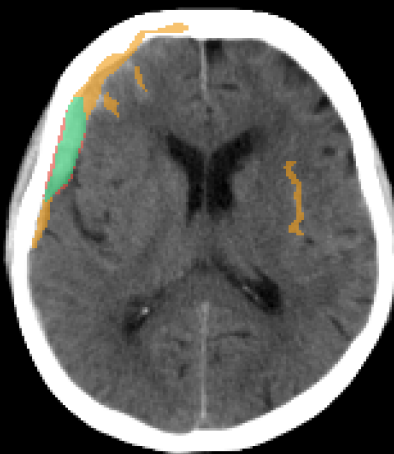

Axial (-3) Image



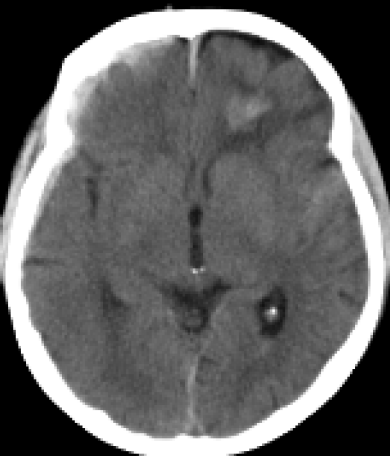

Axial (-3) Ground Truth



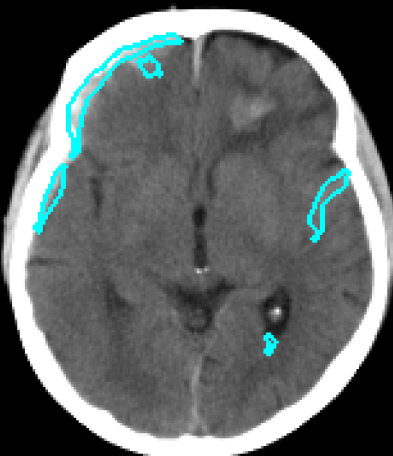

Axial (-3) Eval Composite

