Axial (+3) Image



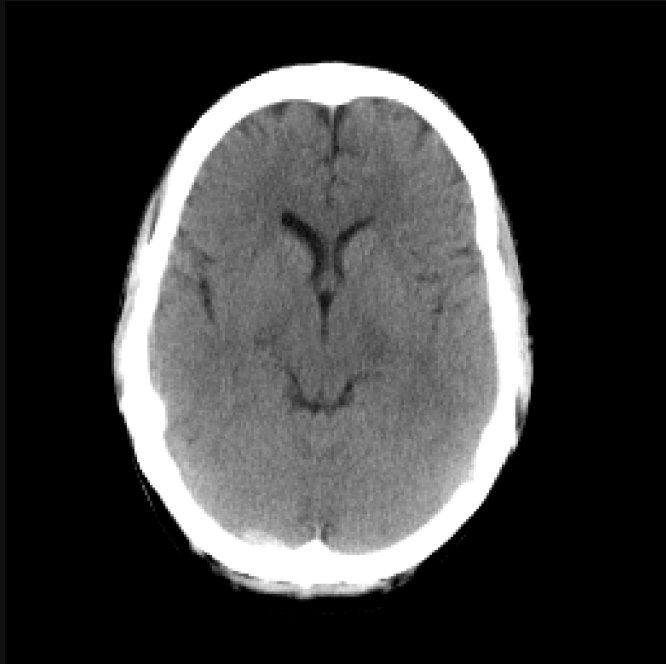

Axial (+3) Ground Truth



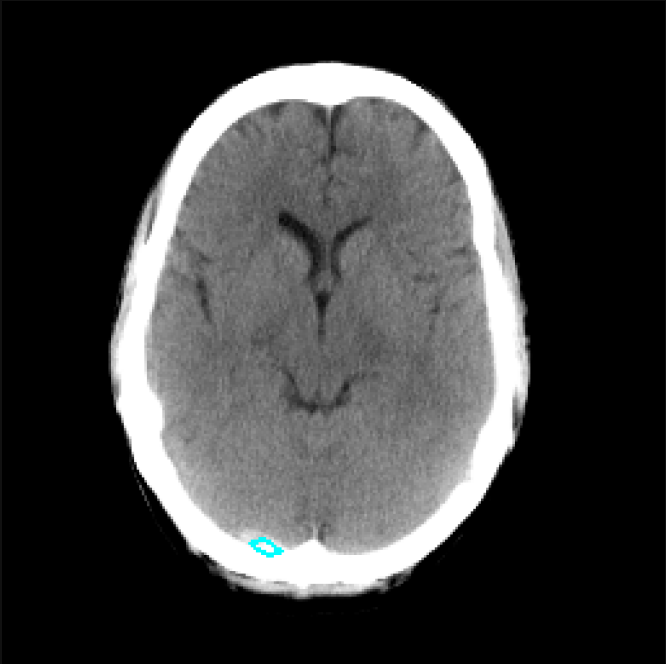

Axial (+3) Eval Composite



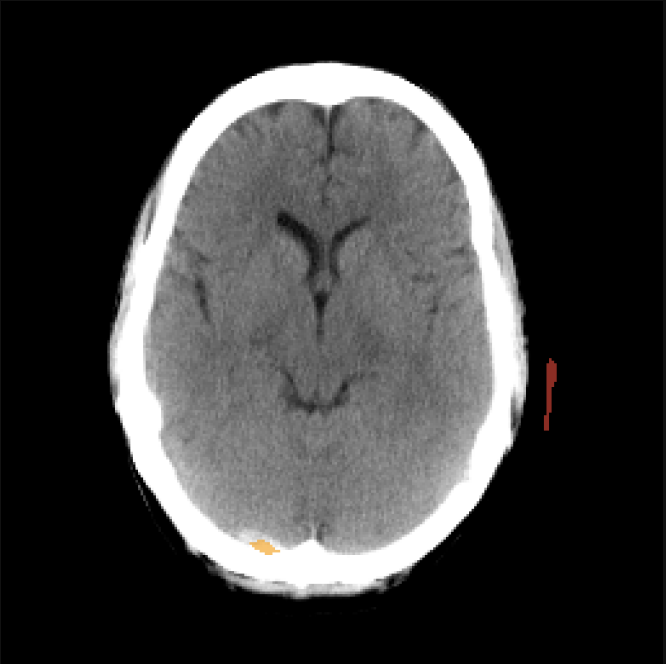

Patient: BHSD_0011
Dice: 0.0000 | IoU: 0.0000
Prec: 0.0000 | Rec: 0.0000 | Spec: 0.9997
TP:0 FP:1337 FN:557 TN:4192410

GT Vol: 2.66 mL | Pred Vol: 6.38 mL
RVD: +140.0%
HD95: 129.53 mm | ASSD: 111.56 mm

Lesions GT/Pred: 1/4
Lesion Sens/Prec: 0.00/0.00

Optimal Thresh: 0.30 (Dice 0.0000)

Diagnosis:
Severe over-segmentation; spurious false-positive clusters present.
Boundary distance is large (HD95=129.5mm), indicating localized regions of poor boundary agreement even where bulk overlap looks fine.

Legend:
False Positive
False Negative
Ground Truth

Axial (Center) Image



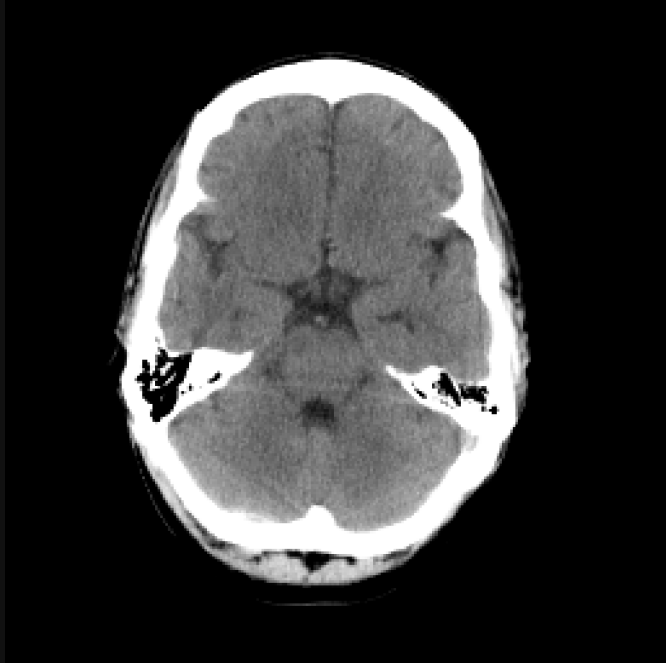

Axial (Center) Ground Truth



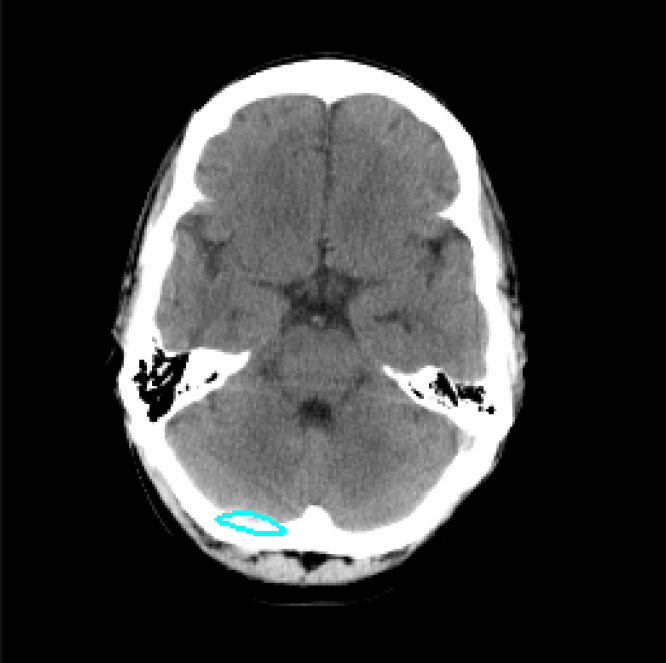

Axial (Center) Eval Composite



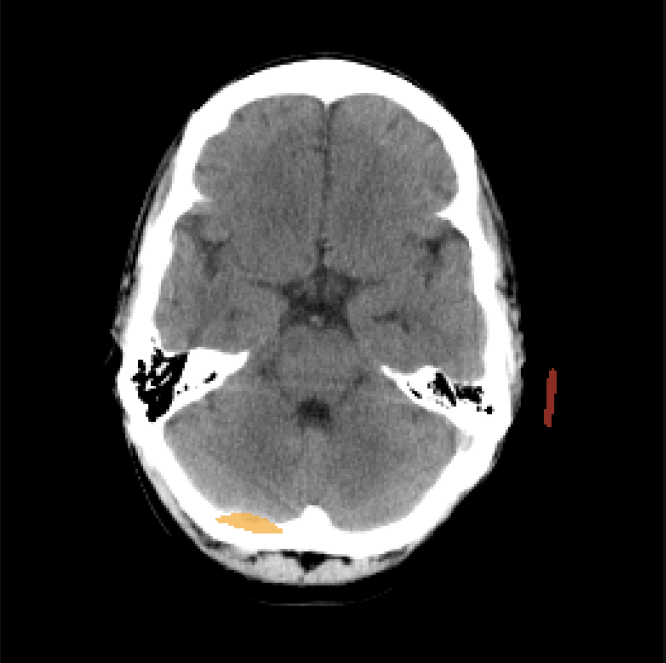

Axial (-3) Image



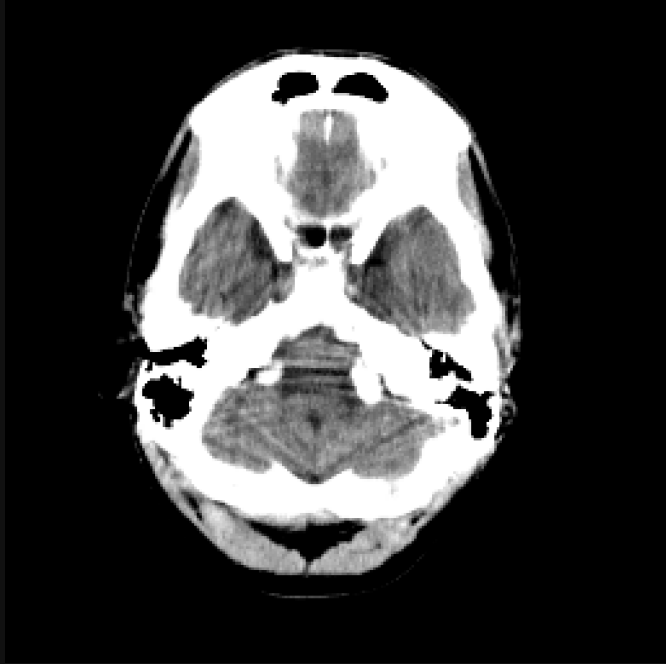

Axial (-3) Ground Truth



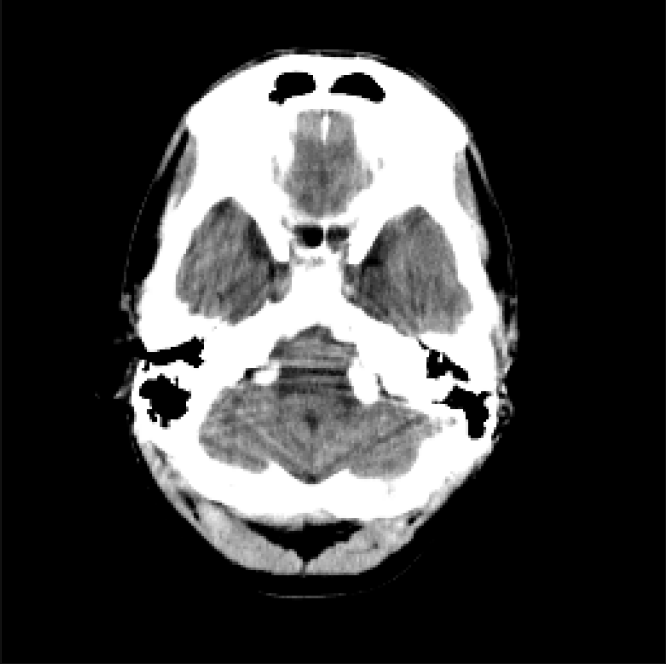

Axial (-3) Eval Composite

