Axial (+3) Image



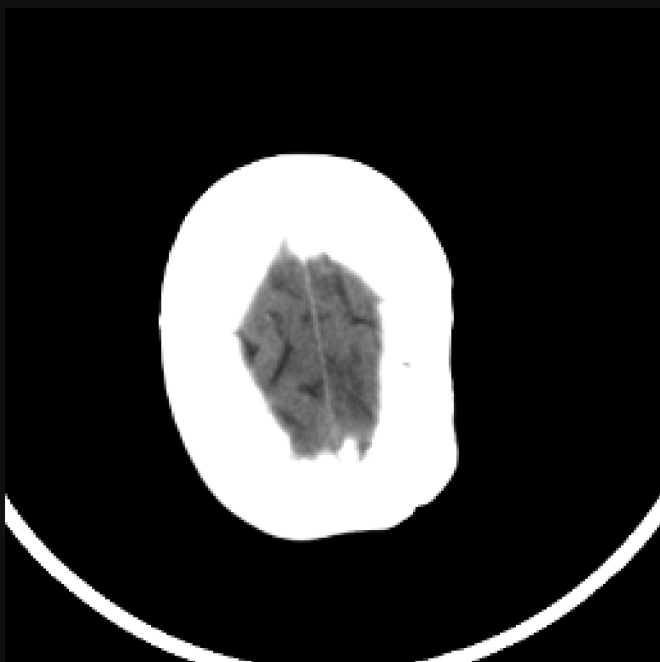

Axial (+3) Ground Truth



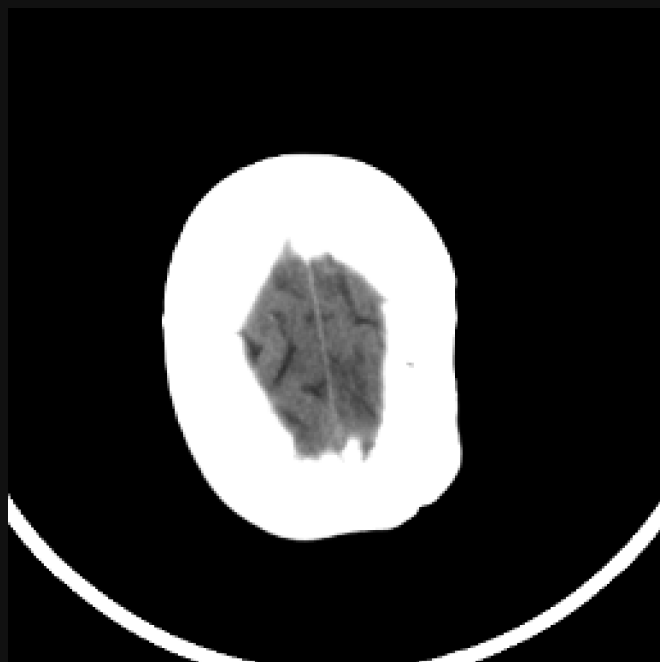

Axial (+3) Eval Composite



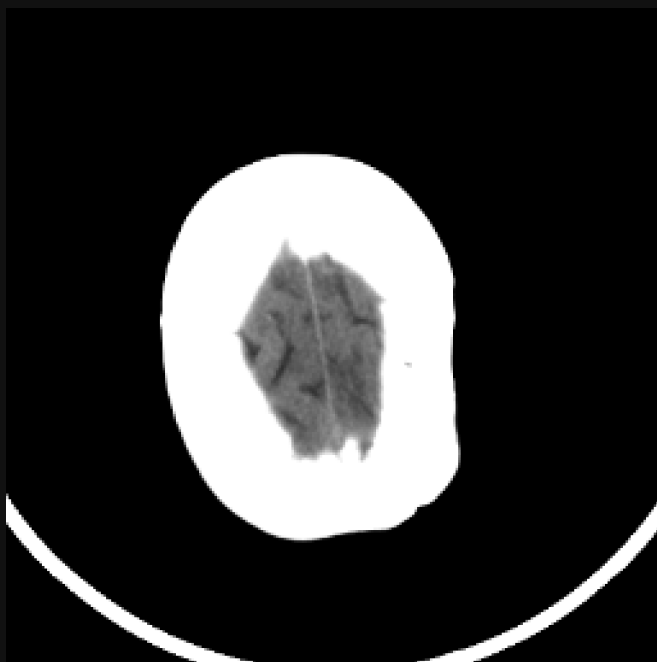

Patient: BHSD_0012
Dice: 0.0000 | IoU: 0.0000
Prec: 0.0000 | Rec: 0.0000 | Spec: 0.9998
TP:0 FP:798 FN:676 TN:4192830

GT Vol: 2.47 mL | Pred Vol: 2.92 mL
RVD: +18.0%
HD95: 94.74 mm | ASSD: 64.20 mm

Lesions GT/Pred: 2/11
Lesion Sens/Prec: 0.00/0.00

Optimal Thresh: 0.30 (Dice 0.0000)

Diagnosis:
Severe over-segmentation; spurious false-positive clusters present.
Multi-focal case! Missed 2 of 2 distinct hemorrhage foci entirely, despite
orange False Positive overlap on the detected ones. Boundary distance is
large (HD95 = 94.7mm), indicating localized regions of substantial
disagreement even where bulk overlap looks fine.
orange False Negative
cyan Ground Truth

Axial (Center) Image



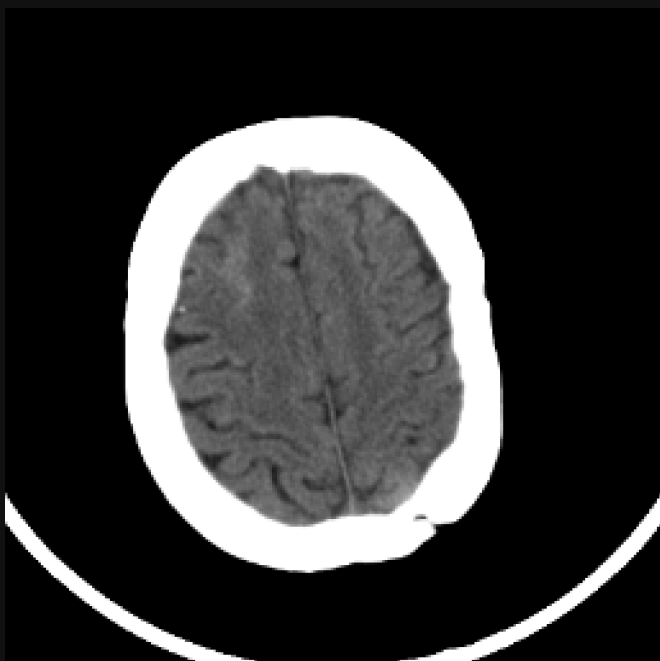

Axial (Center) Ground Truth



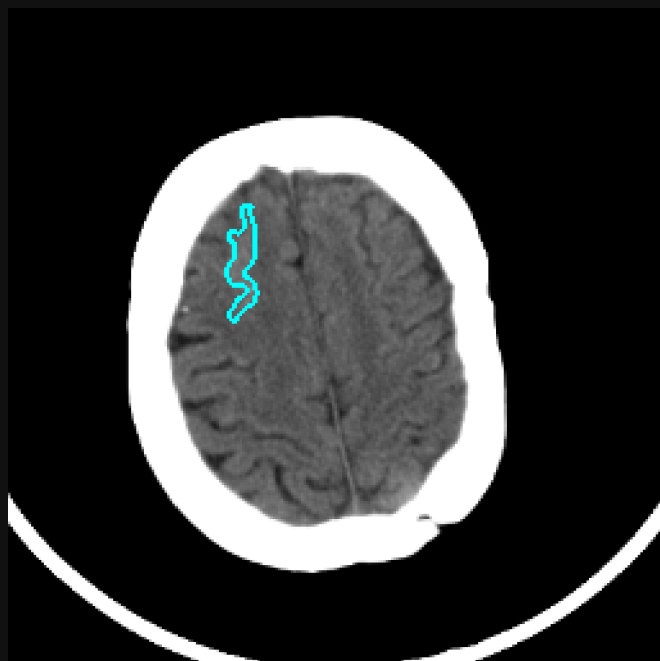

Axial (Center) Eval Composite



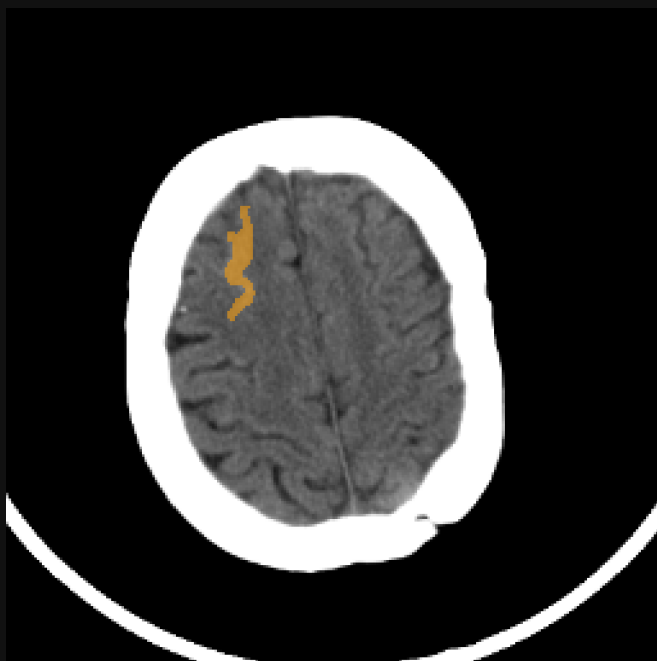

Axial (-3) Image



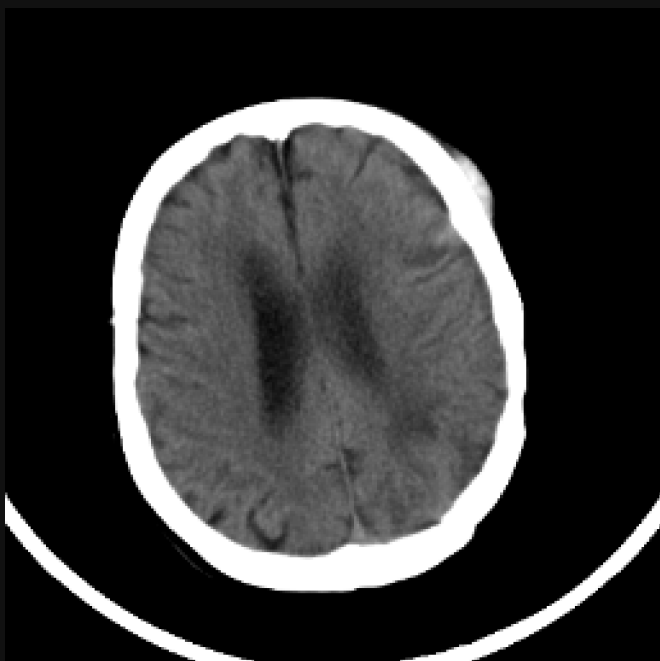

Axial (-3) Ground Truth



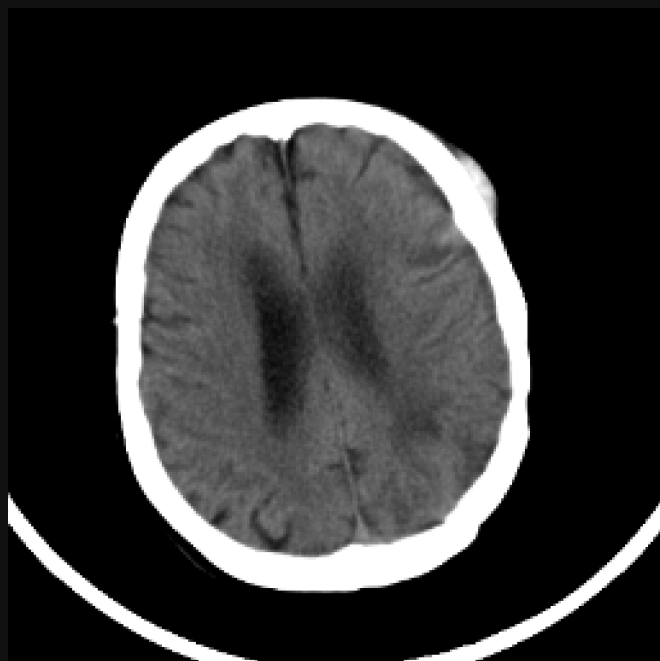

Axial (-3) Eval Composite

