Axial (+3) Image



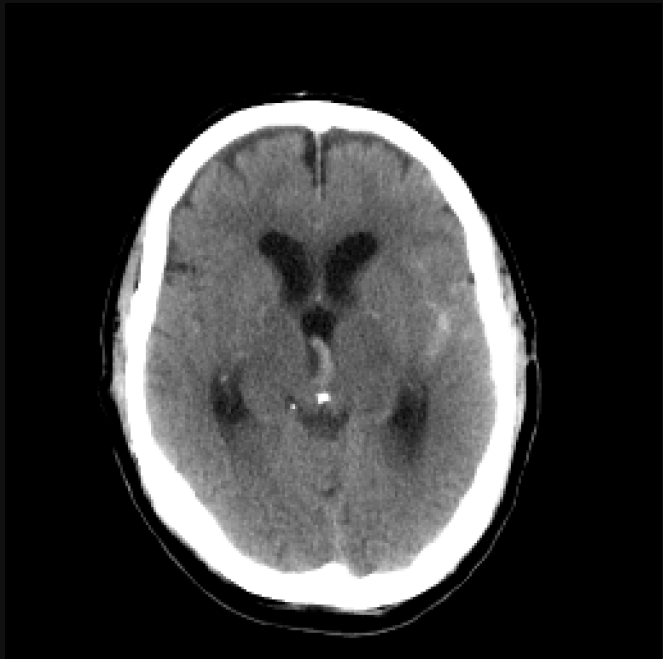

Axial (+3) Ground Truth



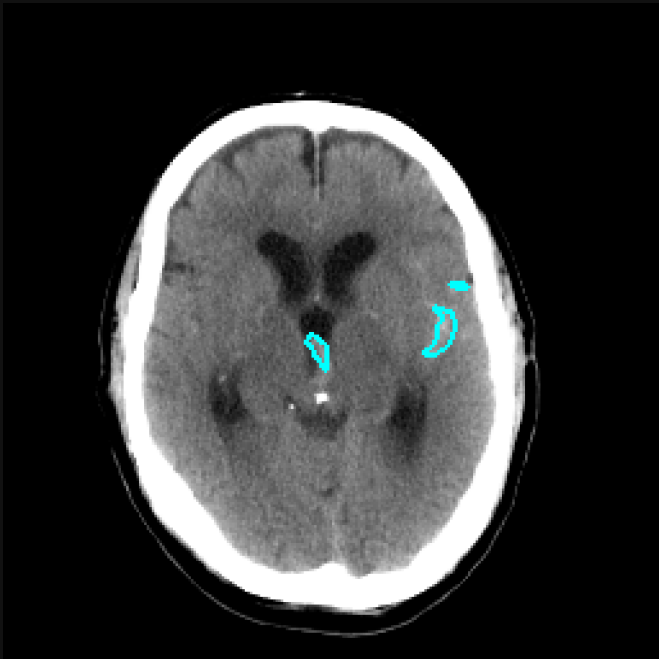

Axial (+3) Eval Composite



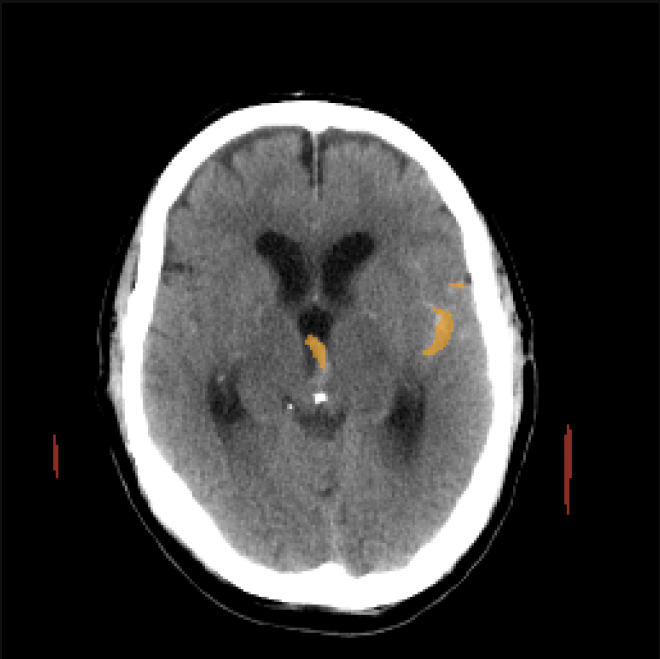

Patient: BHSD_0013
Dice: 0.0023 | IoU: 0.0012
Prec: 0.0026 | Rec: 0.0021 | Spec: 0.9991
TP:10 FP:3801 FN:4734 TN:4185759

GT Vol: 22.62 mL | Pred Vol: 18.17 mL
RVD: -19.7%
HD95: 84.51 mm | ASSD: 52.77 mm

Lesions GT/Pred: 11/12
Lesion Sens/Prec: 0.00/0.00

Optimal Thresh: 0.30 (Dice 0.0039)

Diagnosis:
Severe under-segmentation; missed significant hemorrhage volume.
Multi-focal case: missed 11 of 11 distinct hemorrhage foci entirely, despite decent pixel-level overlap on the detected ones. Boundary distance is large (HD95=84.5mm), indicating localized regions of substantial disagreement even where bulk overlap looks fine.

Legend:
True Positive
False Positive
False Negative
Ground Truth

Axial (Center) Image



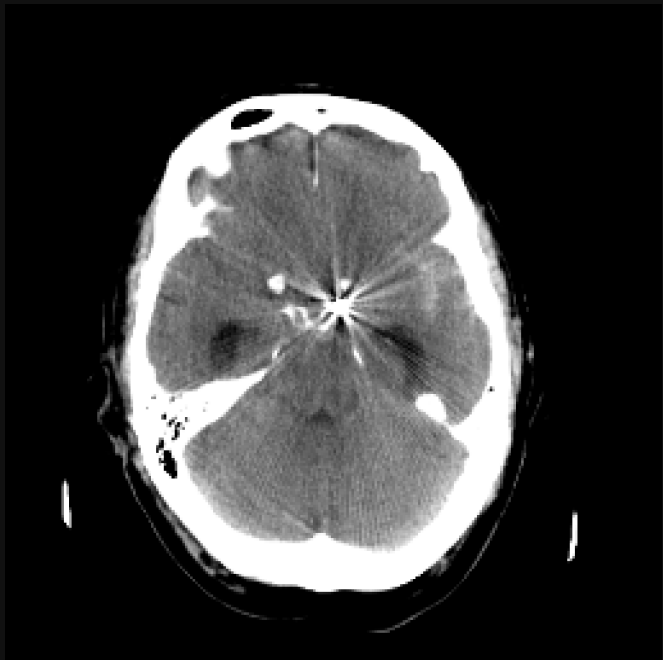

Axial (Center) Ground Truth



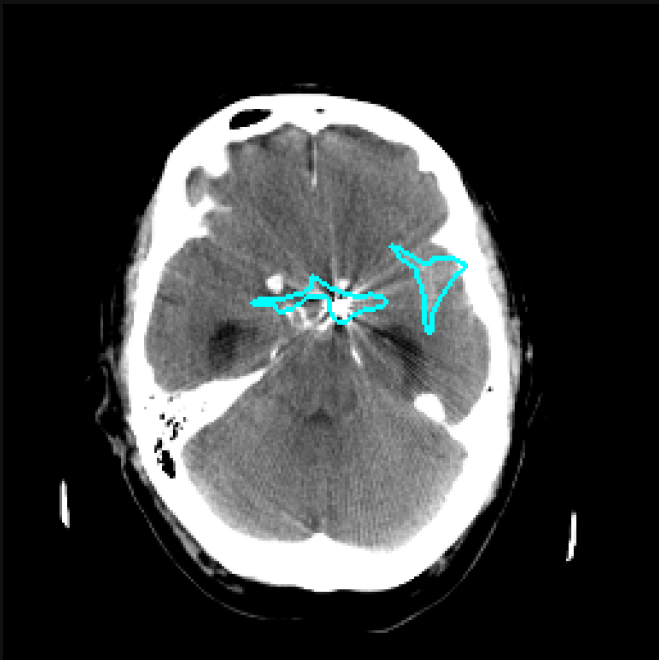

Axial (Center) Eval Composite



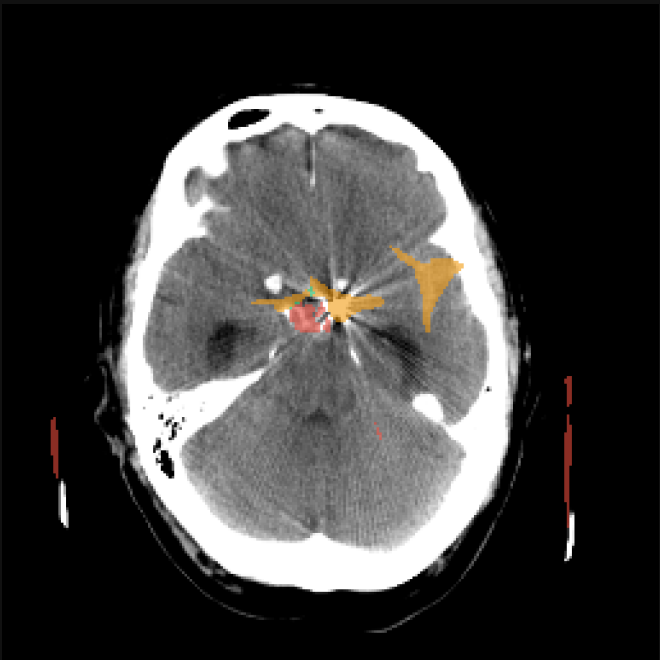

Axial (-3) Image



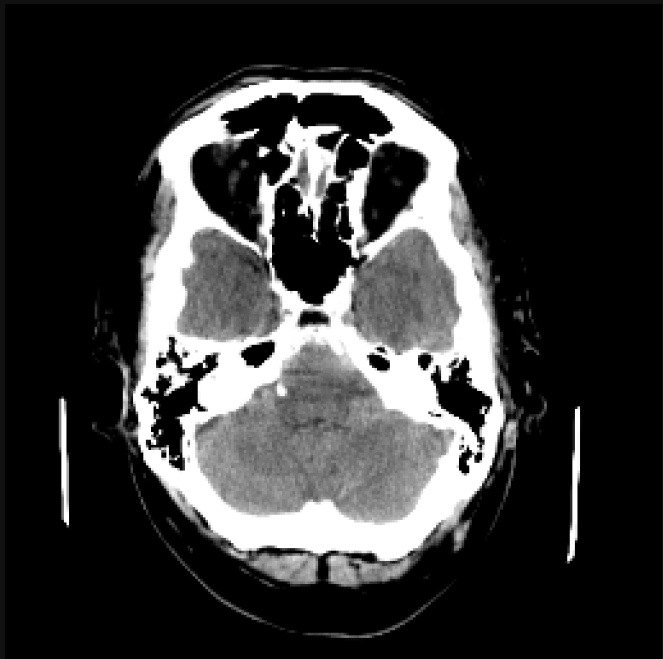

Axial (-3) Ground Truth



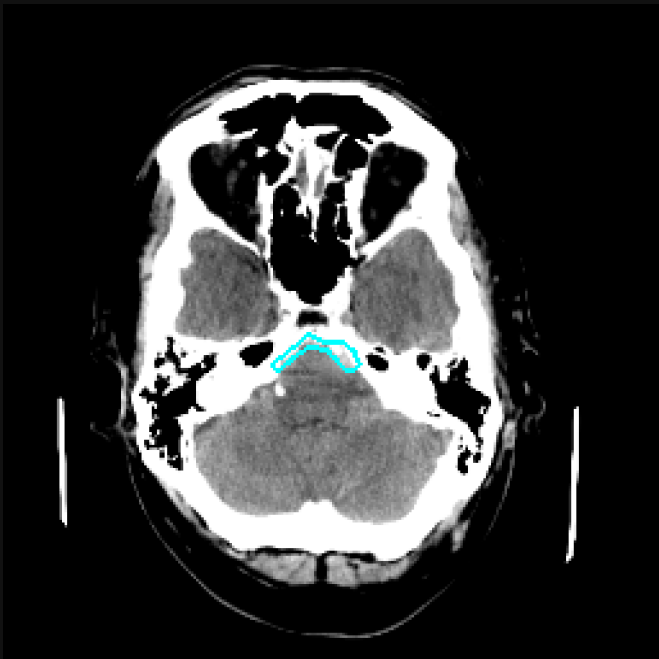

Axial (-3) Eval Composite

