Axial (+3) Image



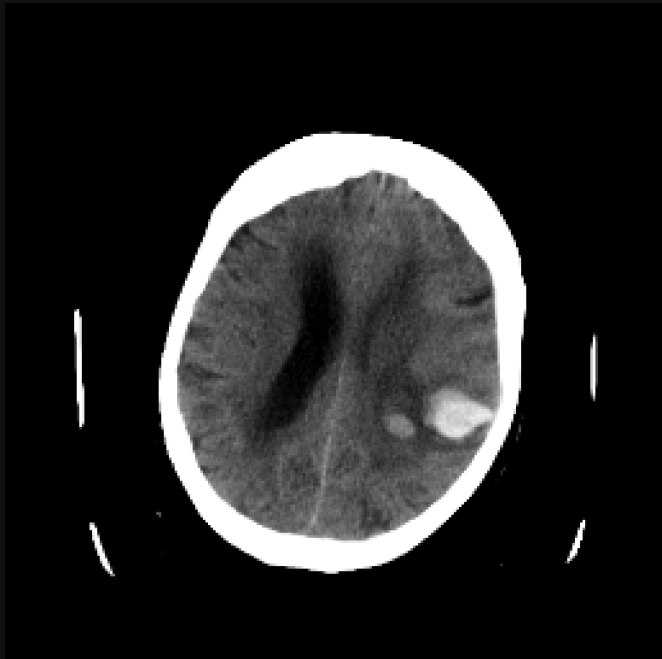

Axial (+3) Ground Truth



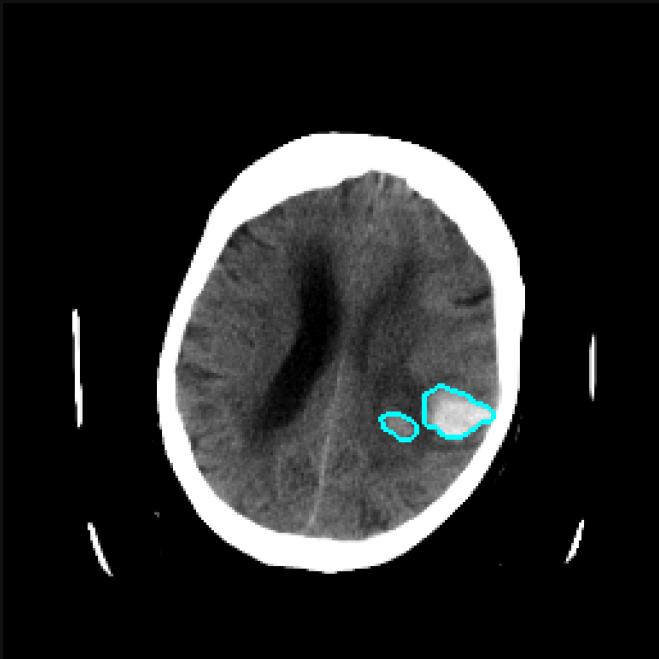

Axial (+3) Eval Composite



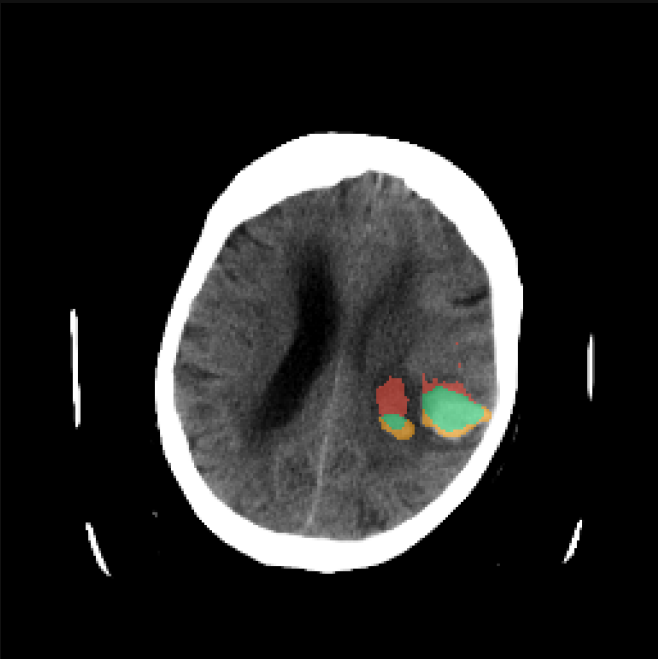

Patient: BHSD_0018
Dice: 0.6358 | IoU: 0.4661
Prec: 0.6334 | Rec: 0.6382 | Spec: 0.9992
TP:5827 FP:3372 FN:3303 TN:4181802

GT Vol: 43.54 mL | Pred Vol: 43.86 mL
RVD: +0.8%
HD95: 91.00 mm | ASSD: 18.14 mm

Lesions GT/Pred: 2/7
Lesion Sens/Prec: 0.50/0.14

Optimal Thresh: 0.70 (Dice 0.6466)

Diagnosis:
Moderate agreement with mixed boundary discrepancies. Multi-focal case:
missed 1 of 2 distinct hemorrhage foci entirely, despite decent voxel-level
c-approx detected ones. Boundary distance is large (HD95=91.0mm),
indicating localized regions of substantial disagreement even where bulk
overlap looks fine.

True Positive
False Positive
False Negative
Ground Truth

Axial (Center) Image



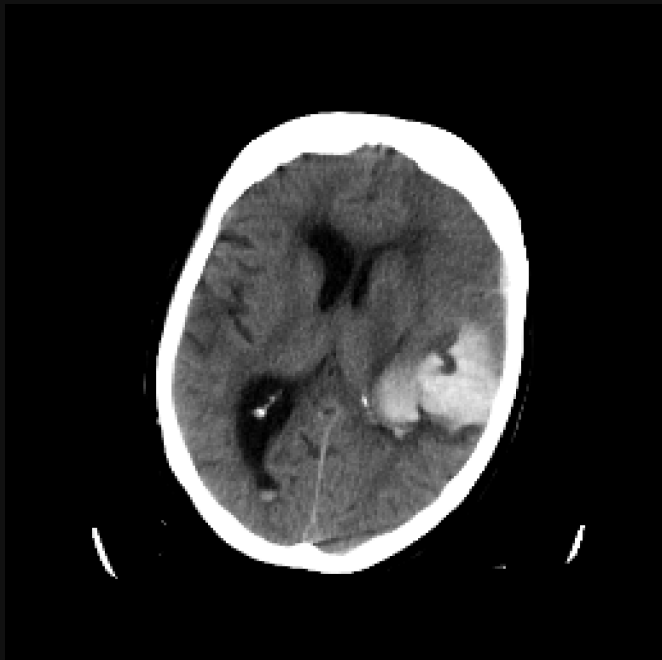

Axial (Center) Ground Truth



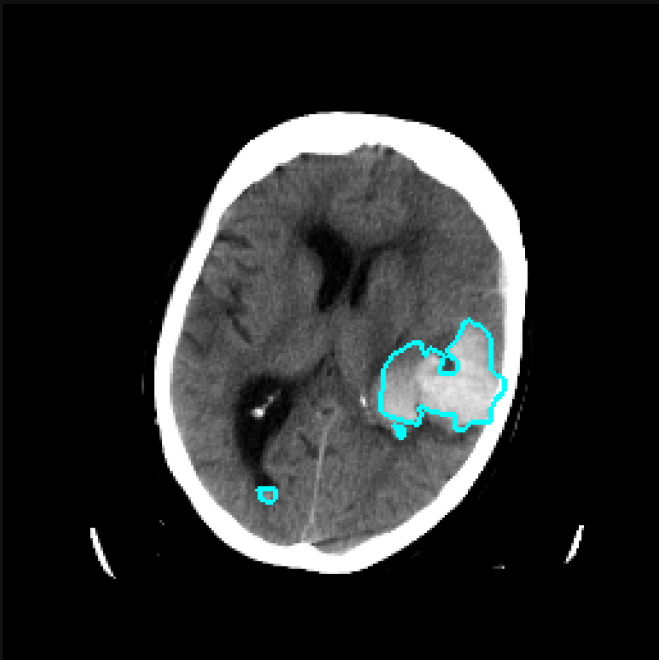

Axial (Center) Eval Composite



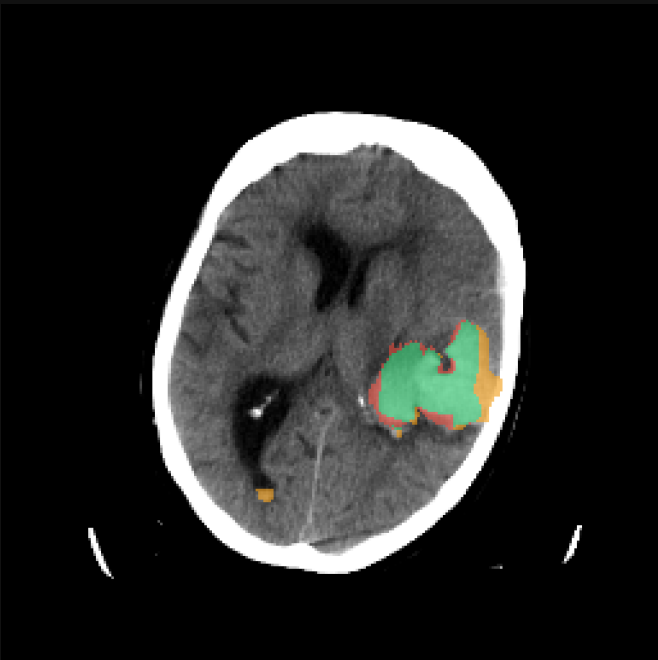

Axial (-3) Image



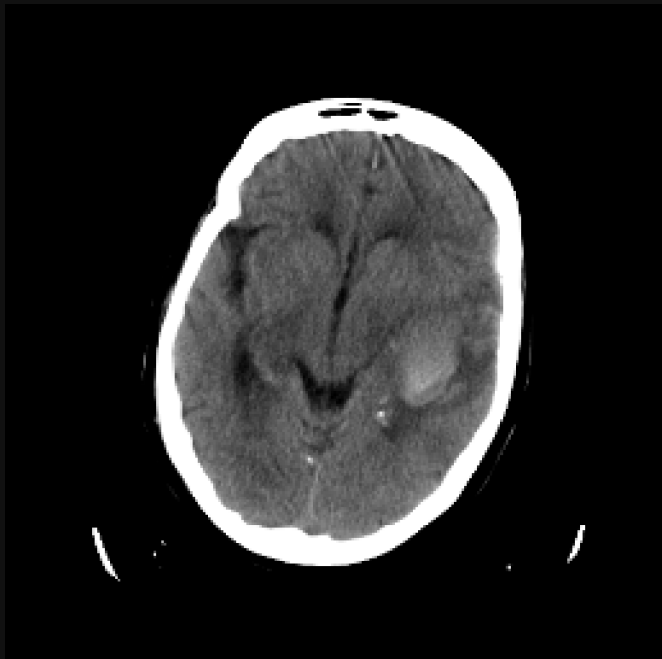

Axial (-3) Ground Truth



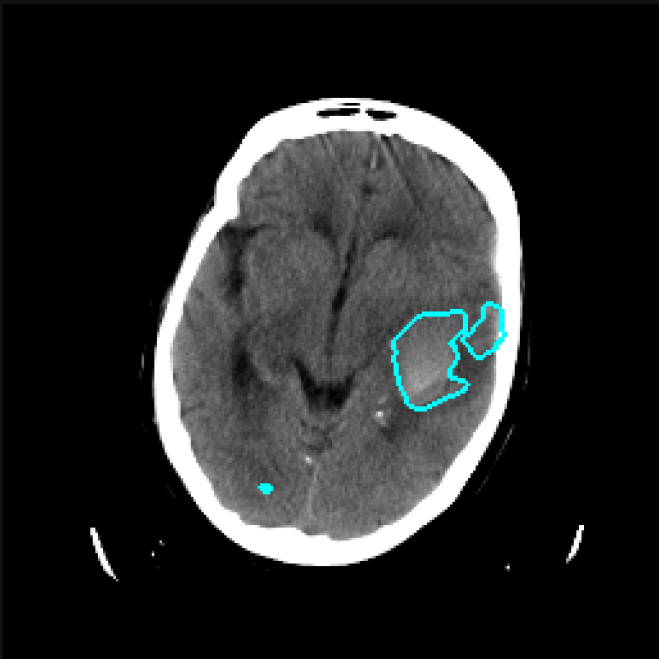

Axial (-3) Eval Composite

