Axial (+3) Image



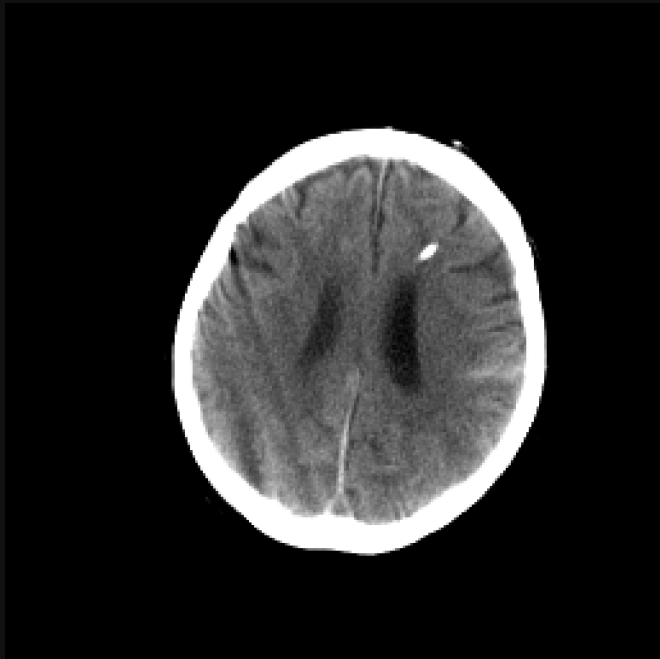

Axial (+3) Ground Truth



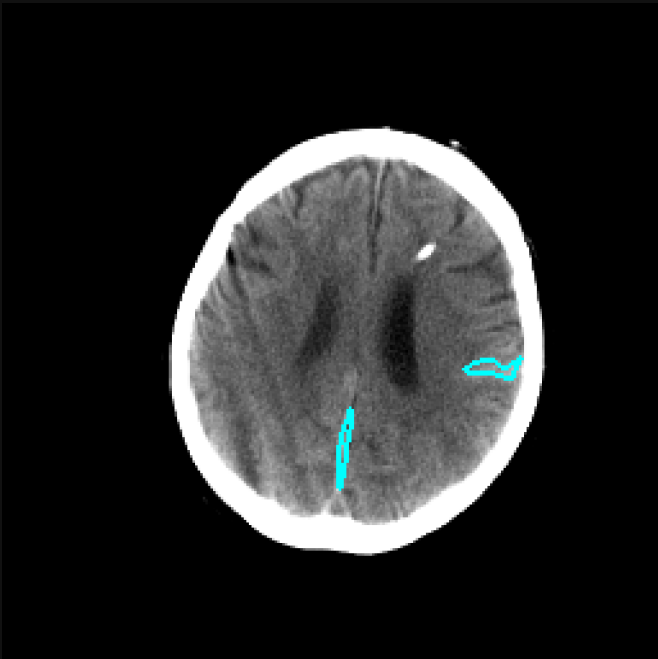

Axial (+3) Eval Composite



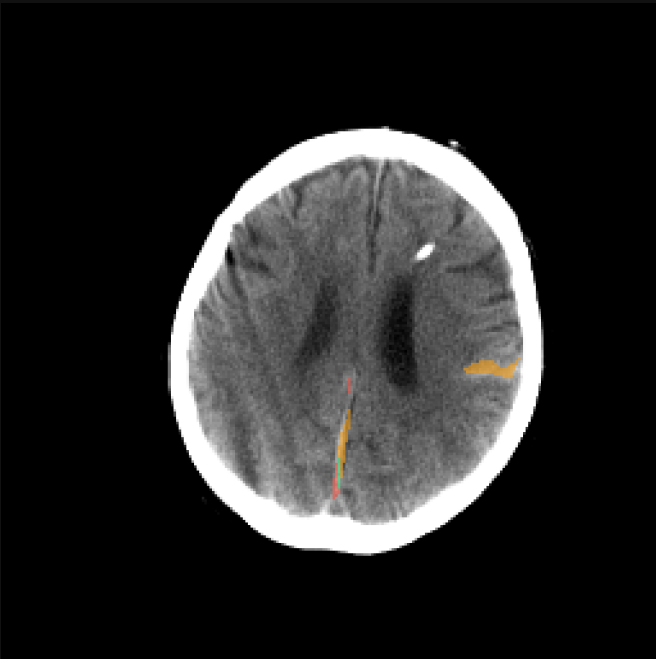

Patient: BHSD_0019
Dice: 0.1710 | IoU: 0.0935
Prec: 0.1250 | Rec: 0.2705 | Spec: 0.9989
TP:640 FP:4481 FN:1726 TN:4187457

GT Vol: 11.28 mL | Pred Vol: 24.42 mL
RVD: +116.4%
HD95: 76.76 mm | ASSD: 21.24 mm

Lesions GT/Pred: 13/7
Lesion Sens/Prec: 0.08/0.14

Optimal Thresh: 0.40 (Dice 0.1743)

Diagnosis:
Severe over-segmentation; spurious false-positive clusters present.
True Positive
False Positive
False Negative
Ground Truth

Axial (Center) Image



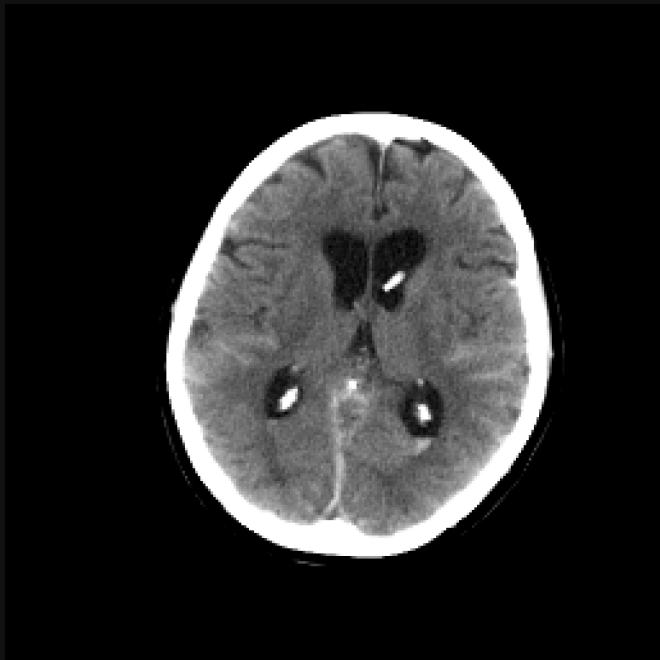

Axial (Center) Ground Truth



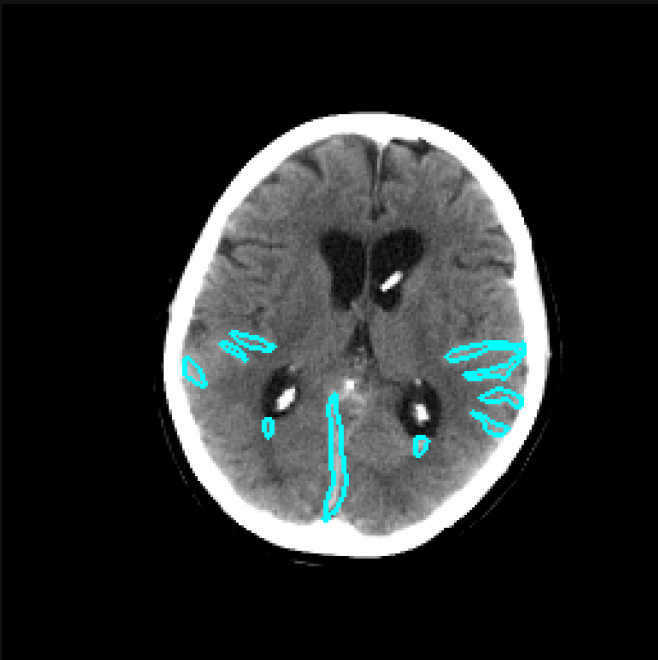

Axial (Center) Eval Composite



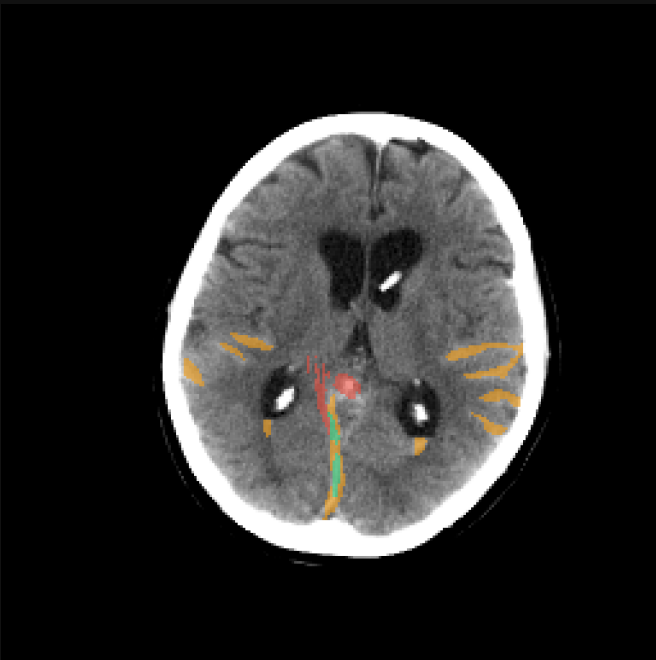

Axial (-3) Image



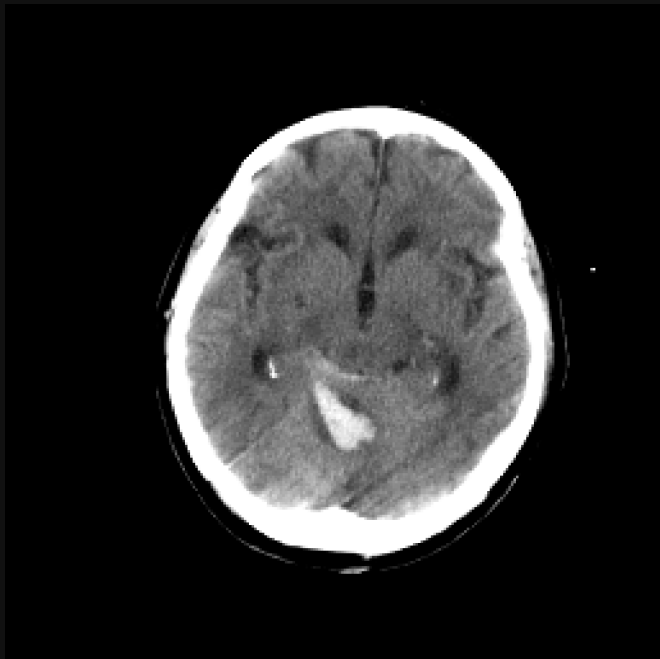

Axial (-3) Ground Truth



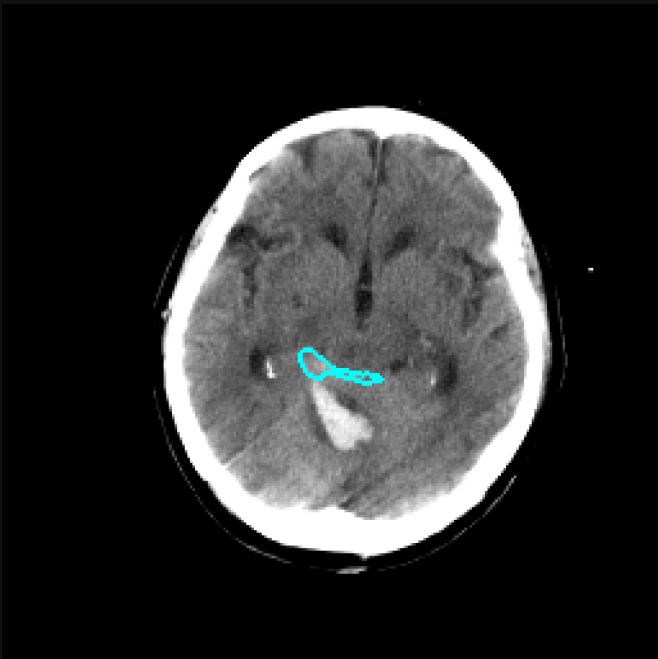

Axial (-3) Eval Composite

