Axial (+3) Image



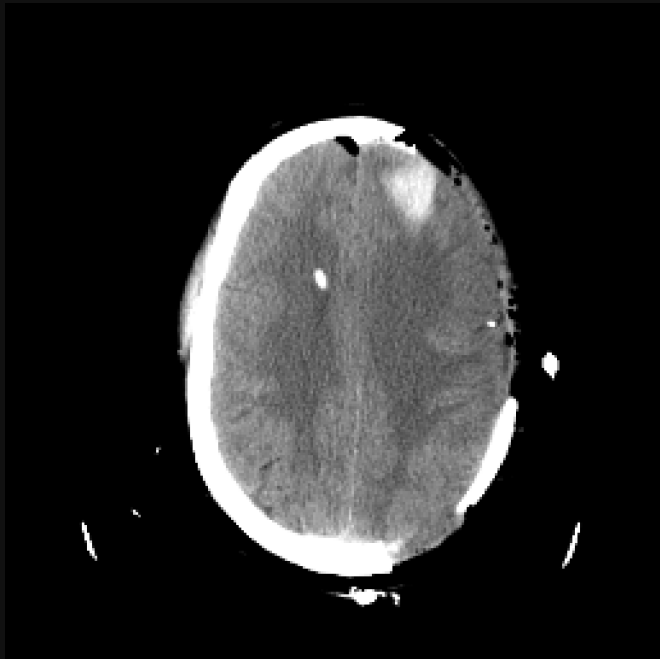

Axial (+3) Ground Truth



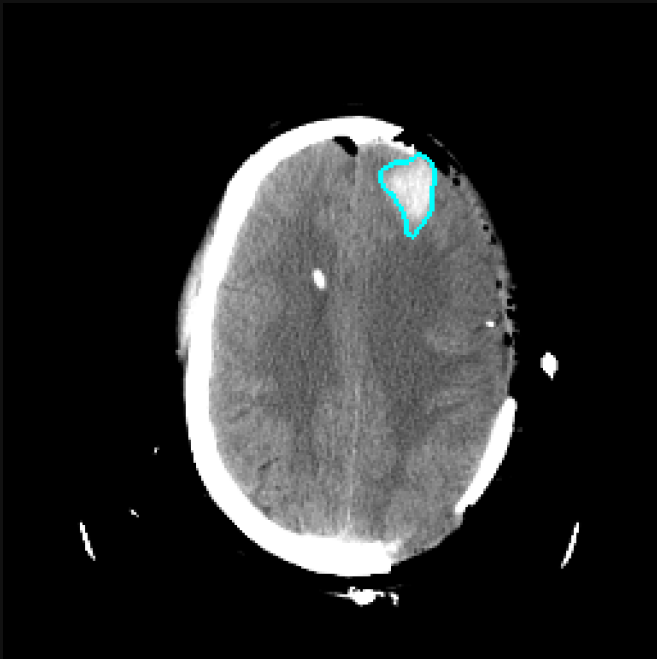

Axial (+3) Eval Composite



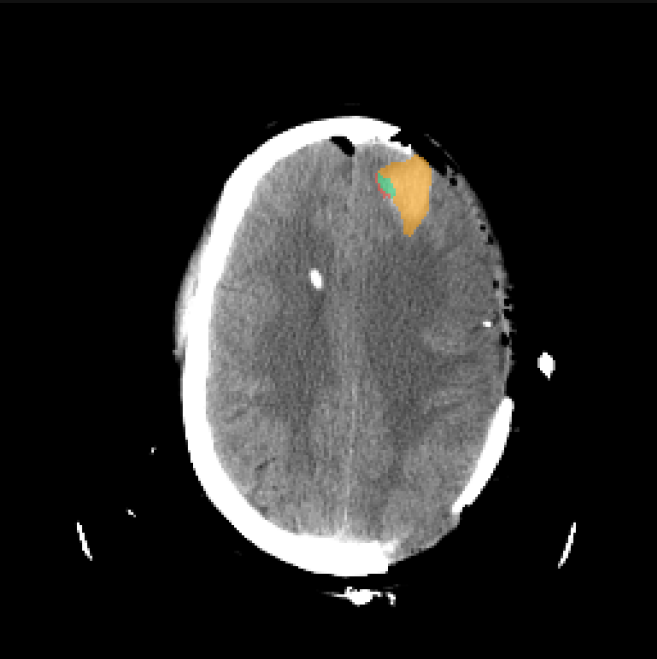

Patient: BHSD_0020
Dice: 0.3080 | IoU: 0.1820
Prec: 0.5527 | Rec: 0.2135 | Spec: 0.9996
TP:1982 FP:1604 FN:7302 TN:4183416

GT Vol: 44.27 mL | Pred Vol: 17.10 mL
RVD: -61.4%
HD95: 89.75 mm | ASSD: 43.30 mm

Lesions GT/Pred: 4/13
Lesion Sens/Prec: 0.25/0.08

Optimal Thresh: 0.30 (Dice 0.3100)

Diagnosis:
Severe under-segmentation; missed significant hemorrhage volume.
Multi-focal case: missed 3 of 4 distinct hemorrhage foci entirely, despite
detrimental pixel overlap on the detected ones. Boundary distance is
large (HD95=89.8mm), indicating localized regions of substantial
disagreement even where bulk overlap looks fine.

Legend:
Green: True Positive
Red: False Positive
Blue: False Negative
Red: Ground Truth

Axial (Center) Image



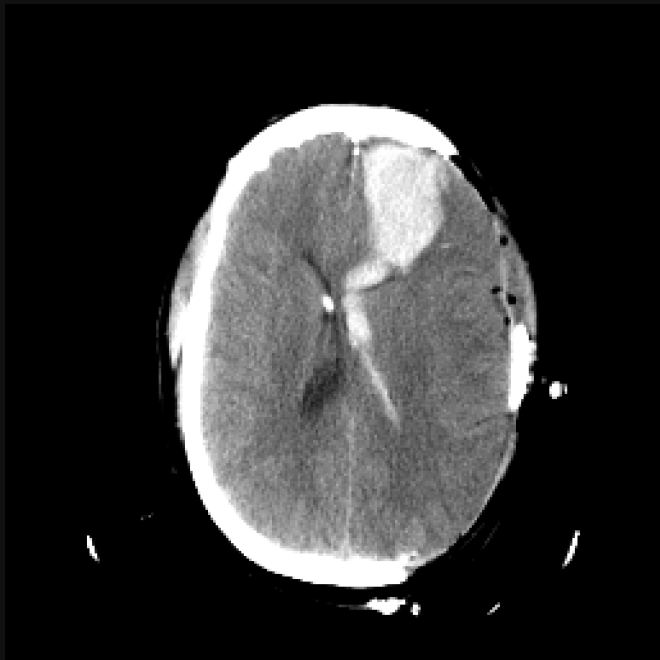

Axial (Center) Ground Truth



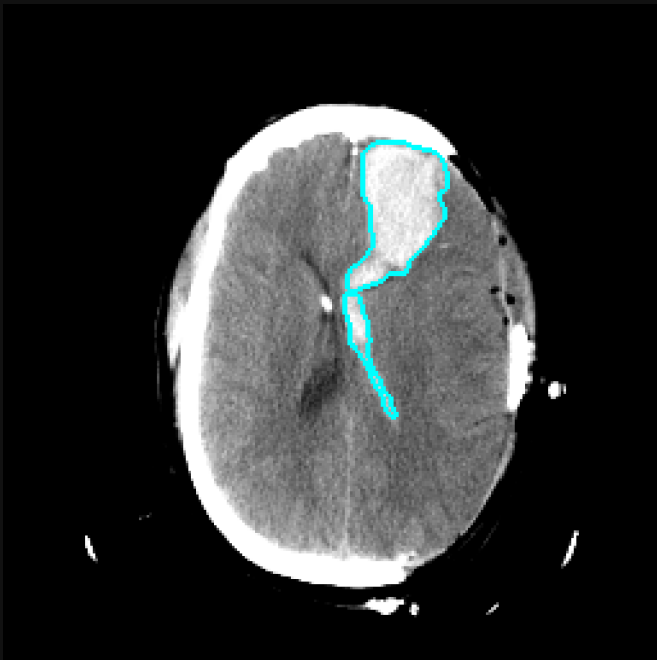

Axial (Center) Eval Composite



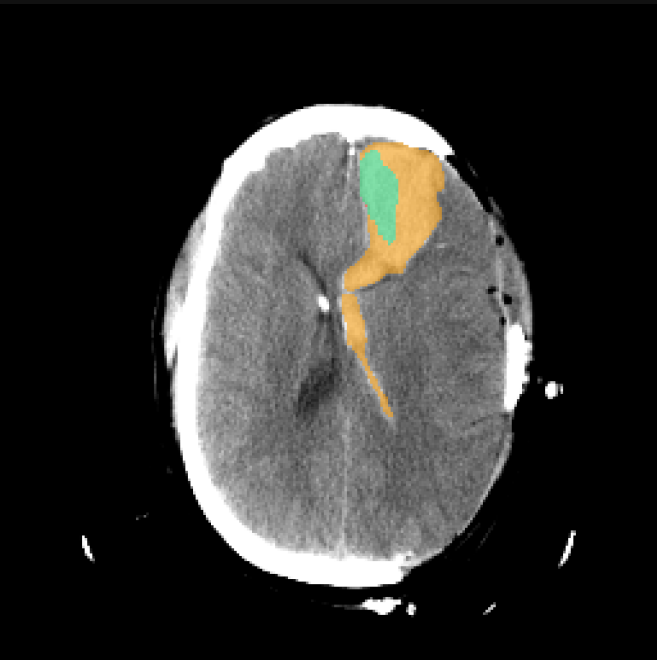

Axial (-3) Image



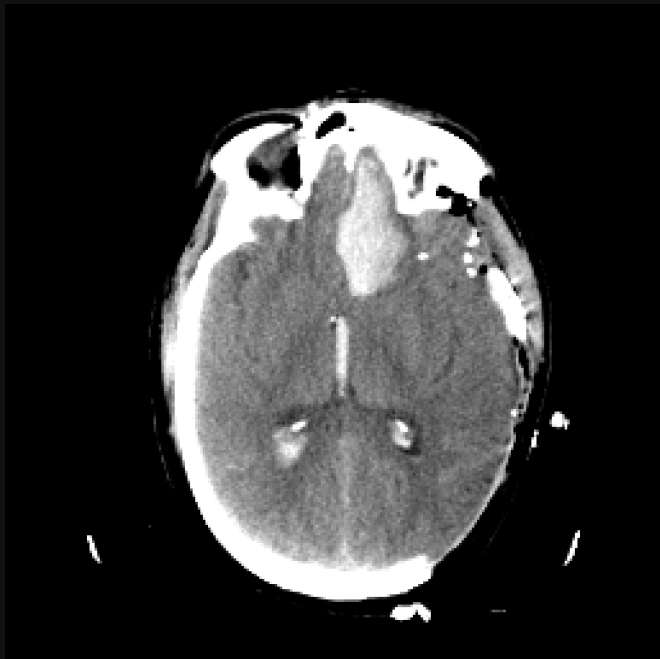

Axial (-3) Ground Truth



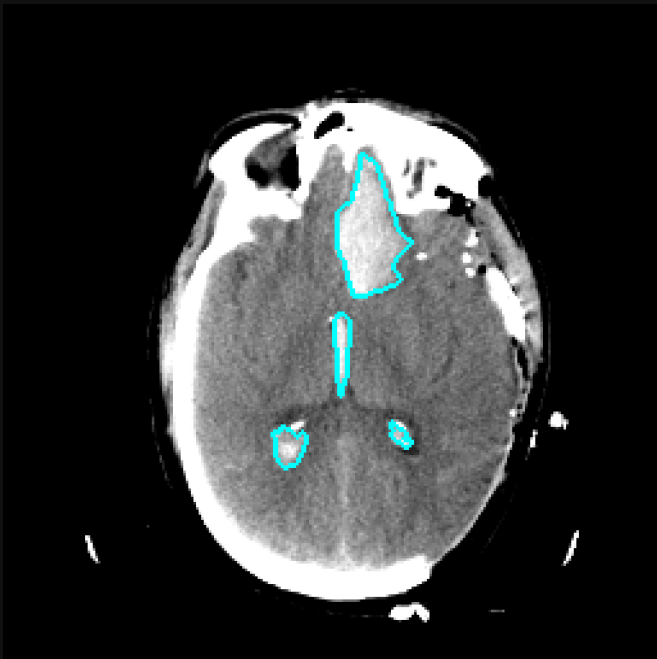

Axial (-3) Eval Composite

