Axial (+3) Image



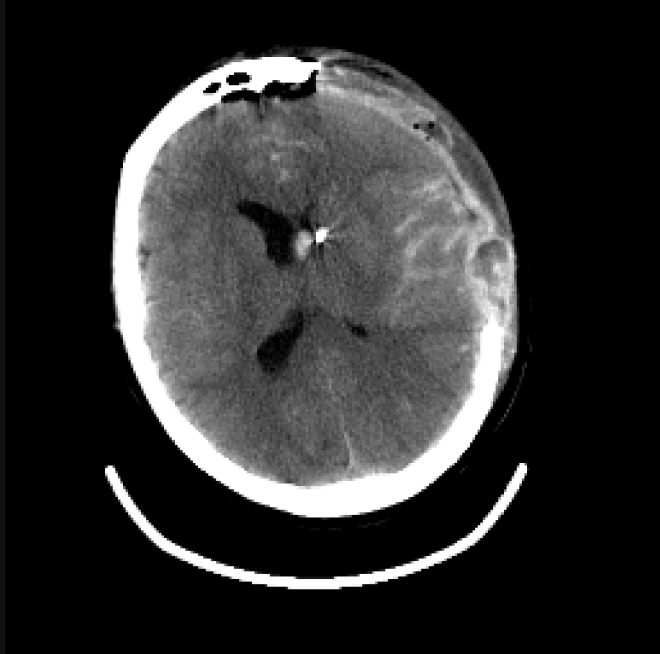

Axial (+3) Ground Truth



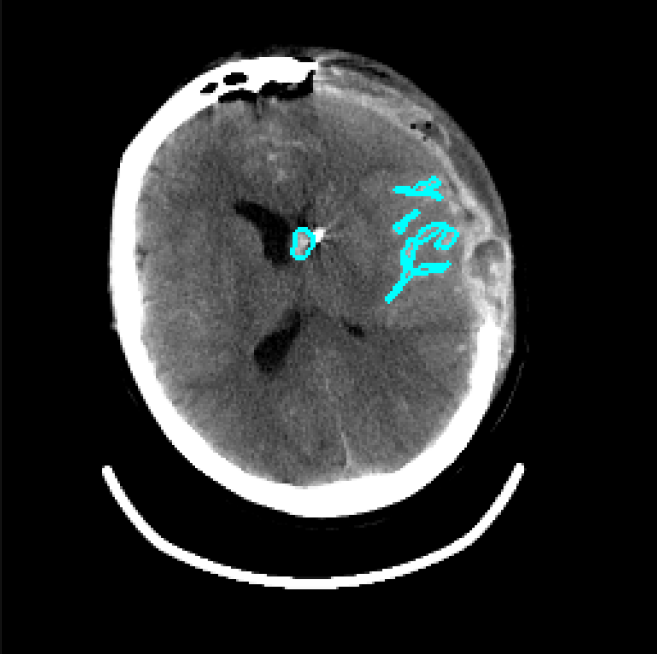

Axial (+3) Eval Composite



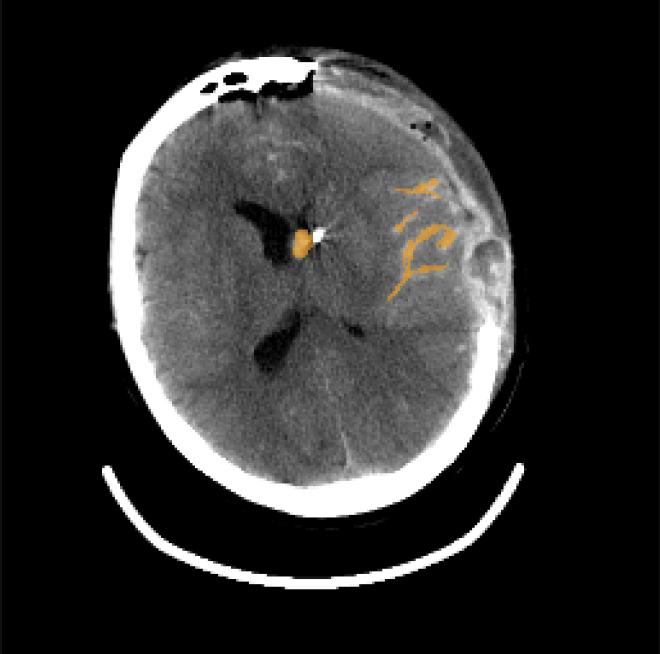

Patient: BHSD_0021
Dice: 0.0113 | IoU: 0.0057
Prec: 0.0084 | Rec: 0.0175 | Spec: 0.9991
TP:33 FP:3902 FN:1852 TN:4188517

GT Vol: 9.24 mL | Pred Vol: 19.29 mL
RVD: +108.8%
HD95: 68.98 mm | ASSD: 15.32 mm

Lesions GT/Pred: 15/3
Lesion Sens/Prec: 0.07/0.25

Optimal Thresh: 0.30 (Dice 0.0145)

Diagnosis:
Severe over-segmentation; spurious false-positive clusters present.
True Positive: Missed 14 of 15 distinct hemorrhage foci entirely, despite
False Positive: Intense false-positive overlap on the detected ones. Boundary distance is large
(HD95=69.0mm), indicating localized regions of substantial disagreement
False Negative: even where bulk overlap looks fine.
Ground Truth

Axial (Center) Image



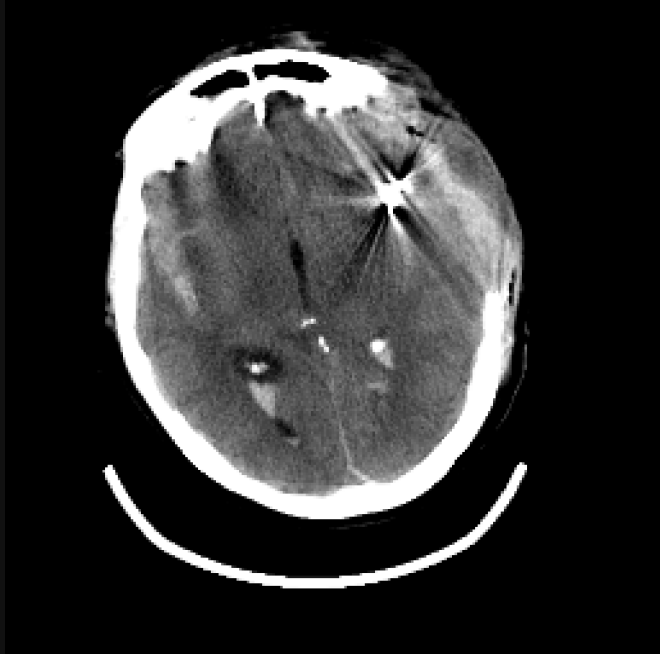

Axial (Center) Ground Truth



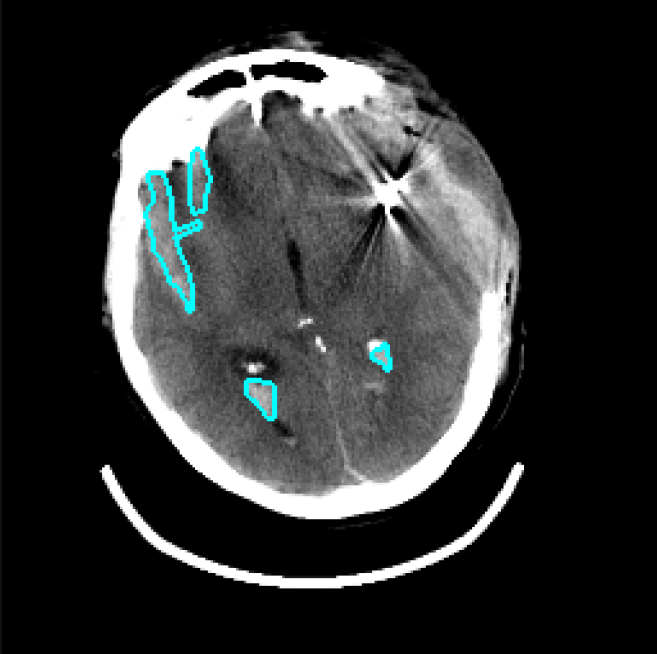

Axial (Center) Eval Composite



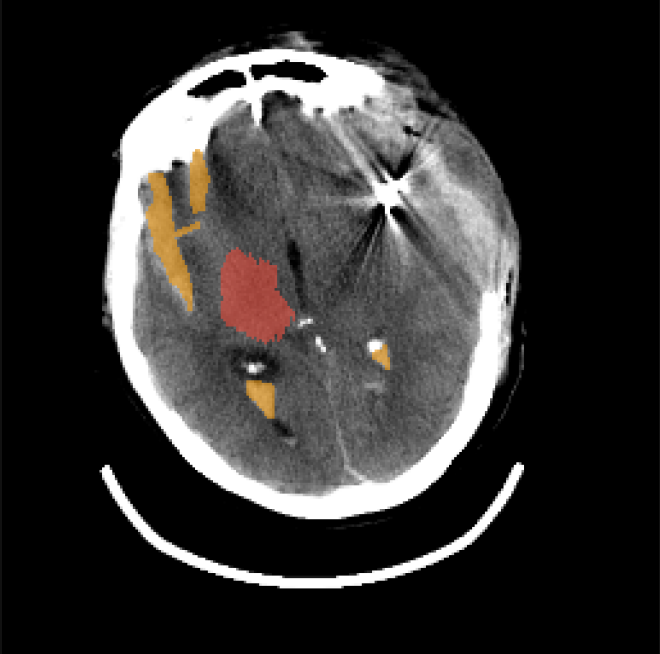

Axial (-3) Image



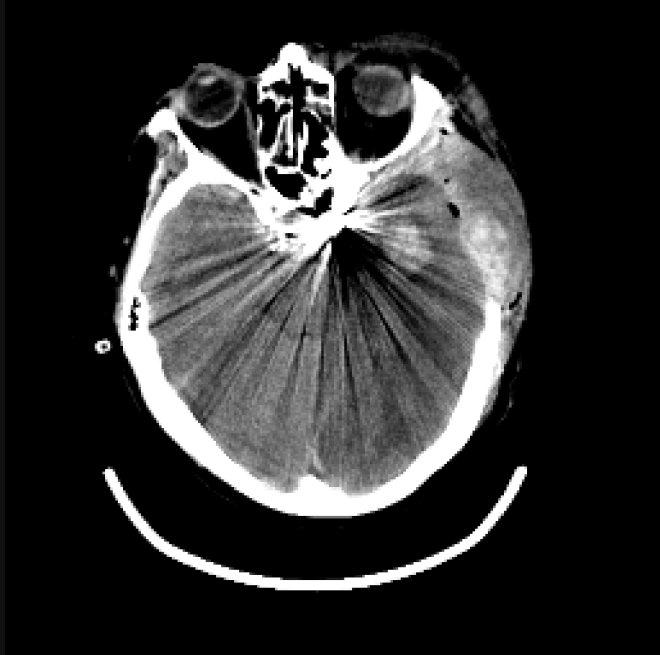

Axial (-3) Ground Truth



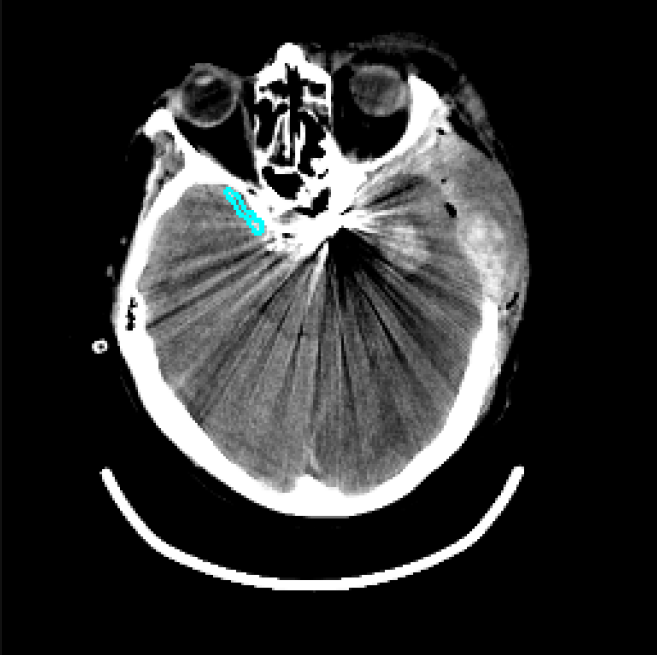

Axial (-3) Eval Composite

