Axial (+3) Image



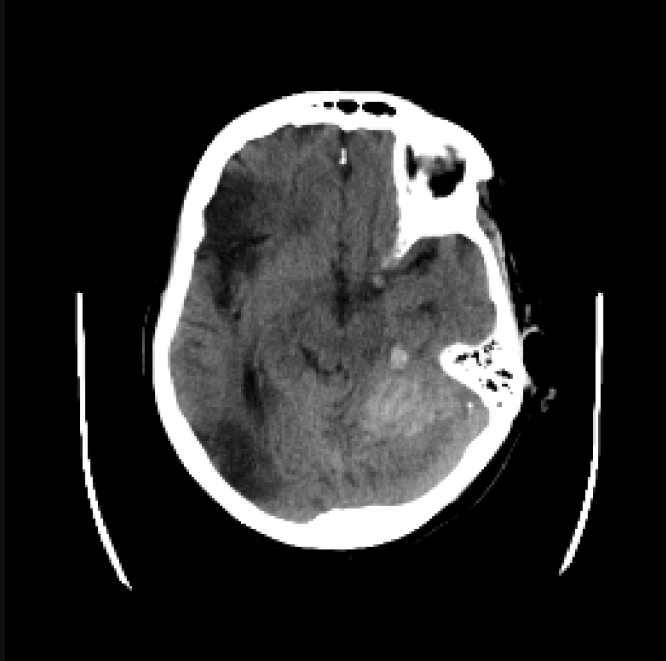

Axial (+3) Ground Truth



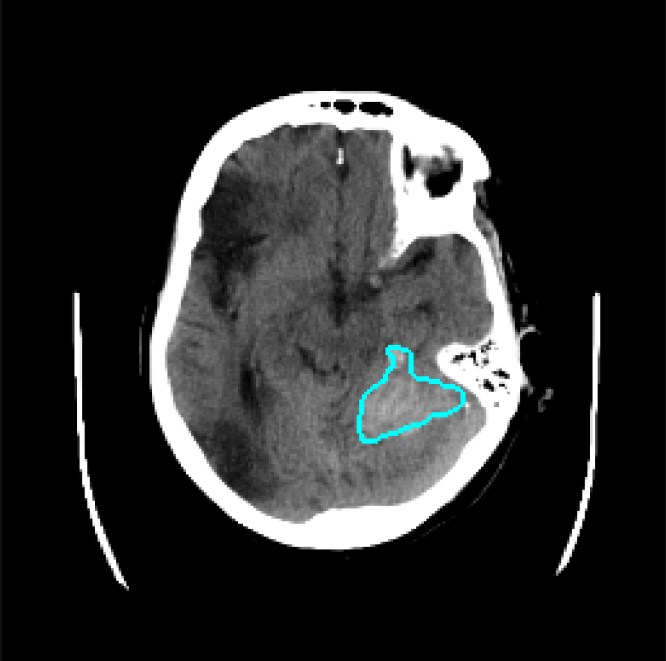

Axial (+3) Eval Composite



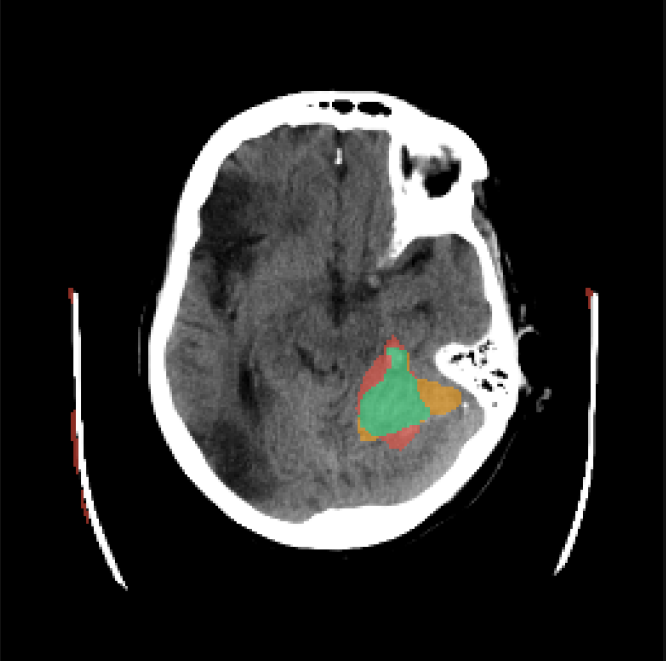

Patient: BHSD_0025
Dice: 0.5484 | IoU: 0.3778
Prec: 0.4740 | Rec: 0.6505 | Spec: 0.9991
TP:3517 FP:3903 FN:1890 TN:4184994

GT Vol: 25.78 mL | Pred Vol: 35.38 mL
RVD: +37.2%
HD95: 120.09 mm | ASSD: 44.20 mm

Lesions GT/Pred: 1/7
Lesion Sens/Prec: 1.00/0.14

Optimal Thresh: 0.70 (Dice 0.5743)

Diagnosis:
Severe over-segmentation; spurious false-positive clusters present.
Boundary distance is large (HD95=120.1mm), indicating localized regions
of poor boundary agreement even where bulk overlap looks fine.

True Positive
False Positive
False Negative
Ground Truth

Axial (Center) Image



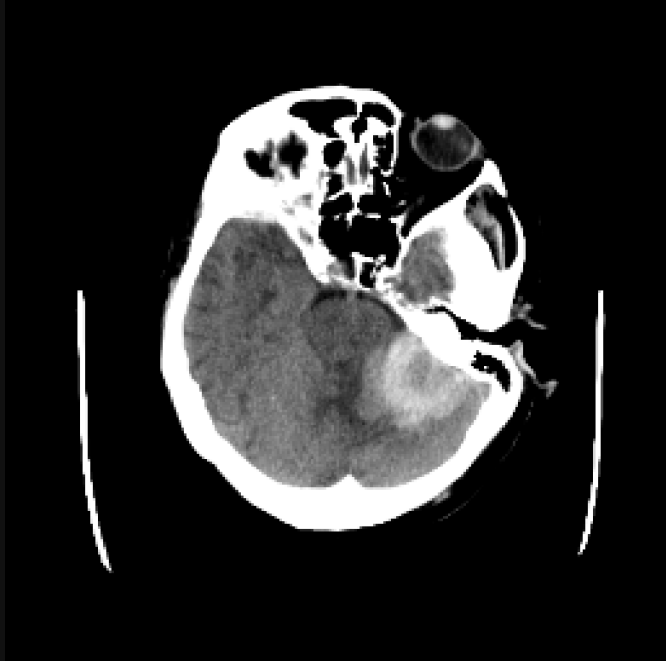

Axial (Center) Ground Truth



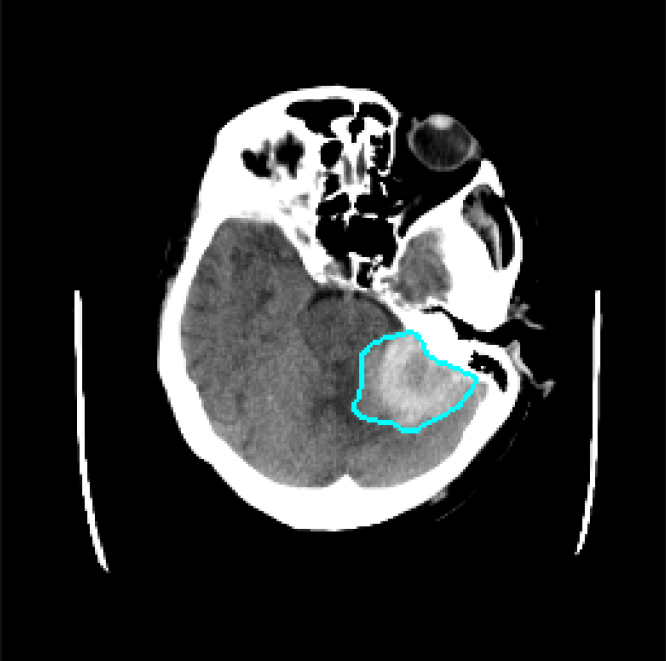

Axial (Center) Eval Composite



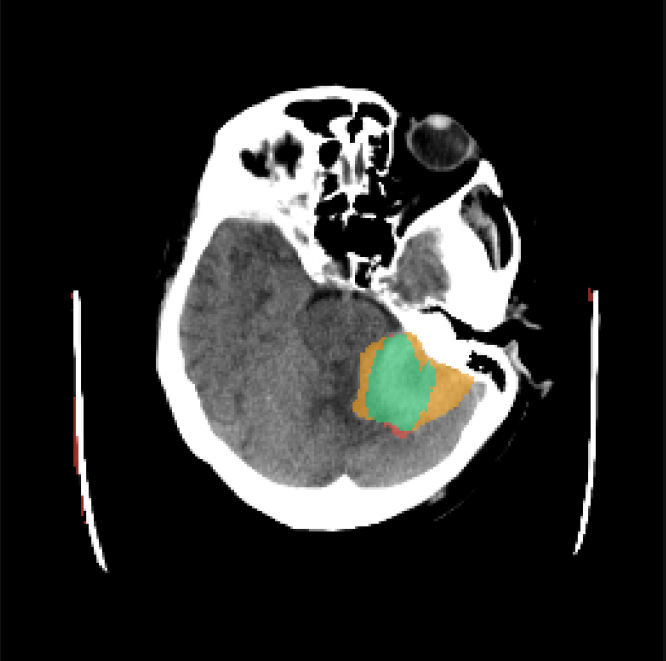

Axial (-3) Image



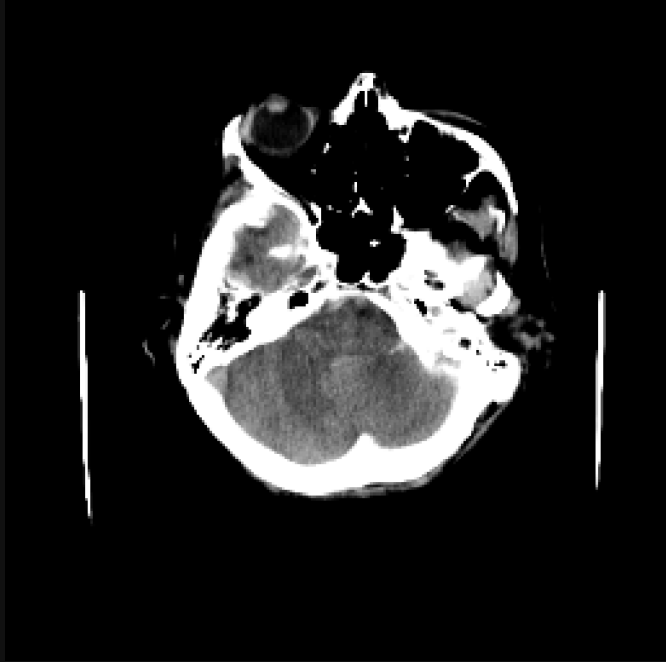

Axial (-3) Ground Truth



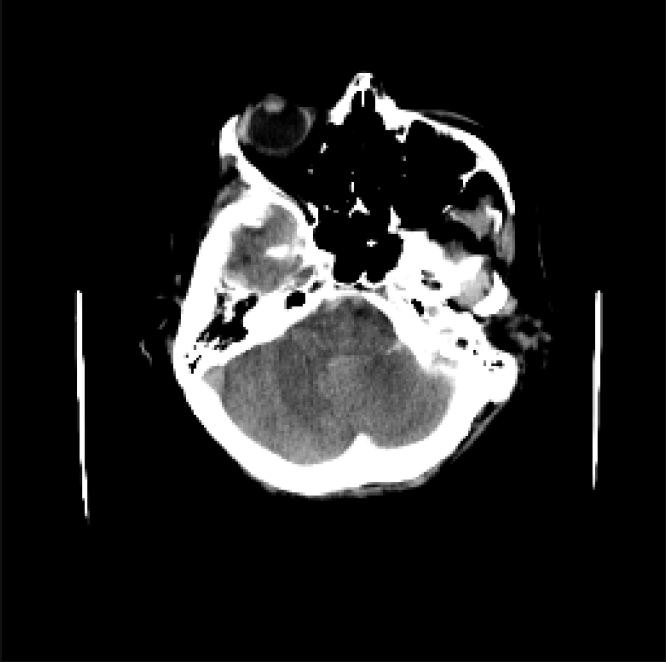

Axial (-3) Eval Composite

