

Axial (+3) Image



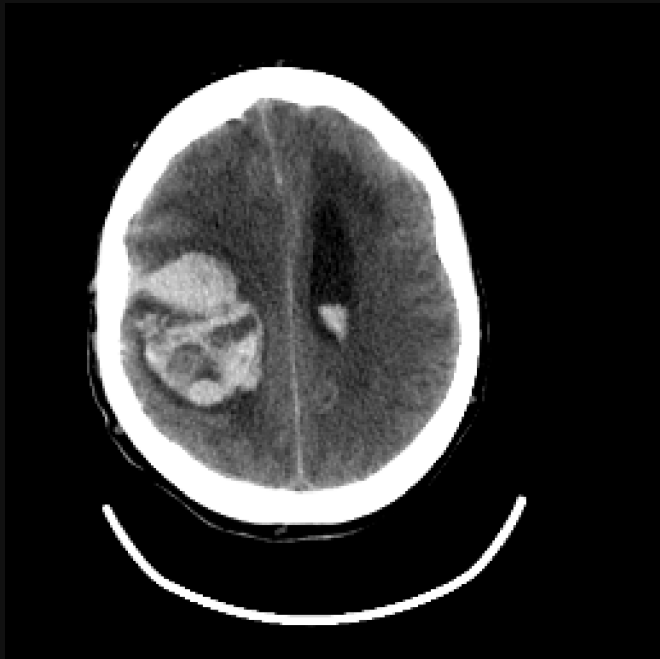

Axial (+3) Ground Truth



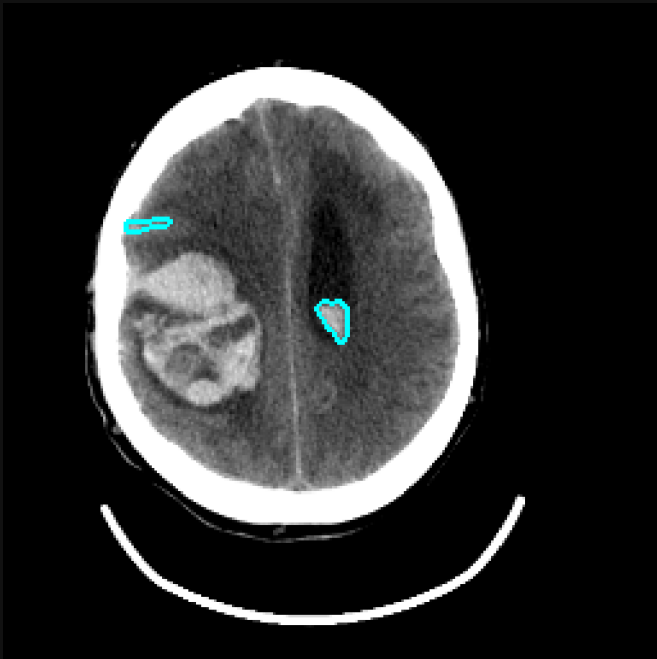

Axial (+3) Eval Composite



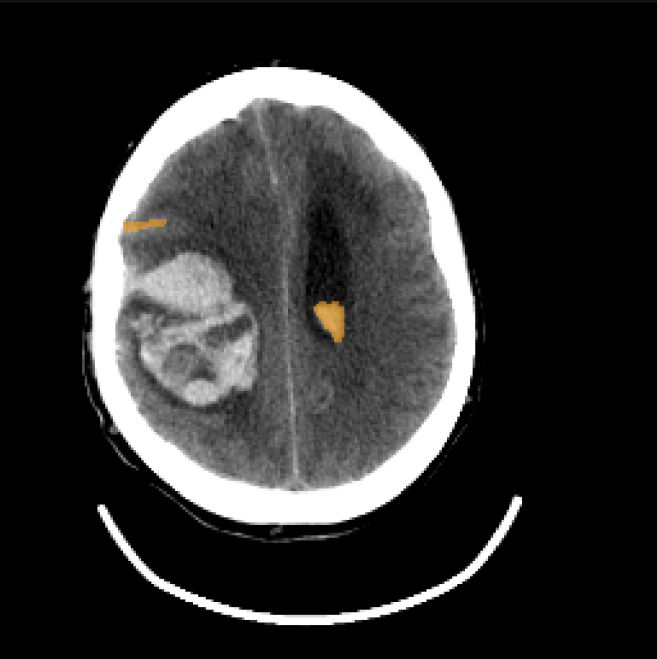

Patient: BHSD_0026
Dice: 0.0895 | IoU: 0.0468
Prec: 0.3300 | Rec: 0.0517 | Spec: 0.9997
TP:595 FP:1208 FN:10905 TN:4181596

GT Vol: 56.38 mL | Pred Vol: 8.84 mL
RVD: -84.3%
HD95: 58.40 mm | ASSD: 18.98 mm

Lesions GT/Pred: 6/12
Lesion Sens/Prec: 0.17/0.14

Optimal Thresh: 0.30 (Dice 0.1155)

Diagnosis:
Severe under-segmentation; missed significant hemorrhage volume.
Multi-focal case: missed 5 of 6 distinct hemorrhage foci entirely, despite
detrimental false overlap on the detected ones. Boundary distance is
large (HD95=58.4mm), indicating localized regions of substantial
disagreement even where bulk overlap looks fine.

Legend:
True Positive
False Positive
False Negative
Ground Truth

Axial (Center) Image



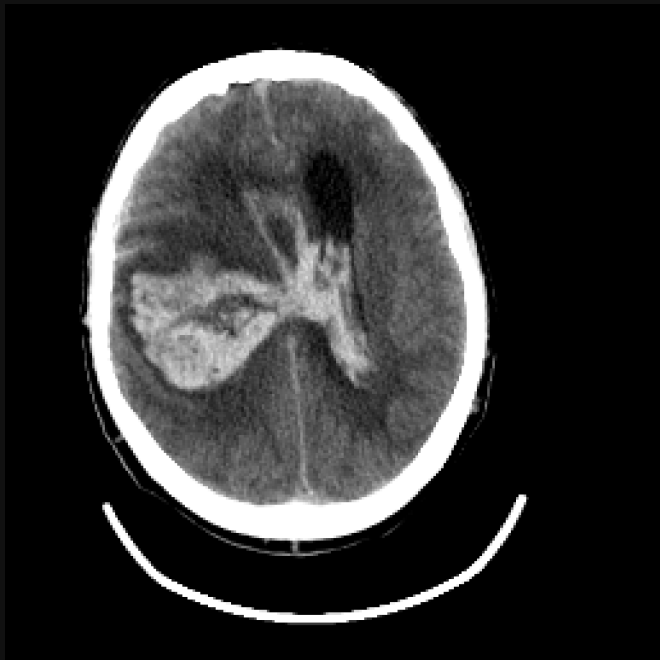

Axial (Center) Ground Truth



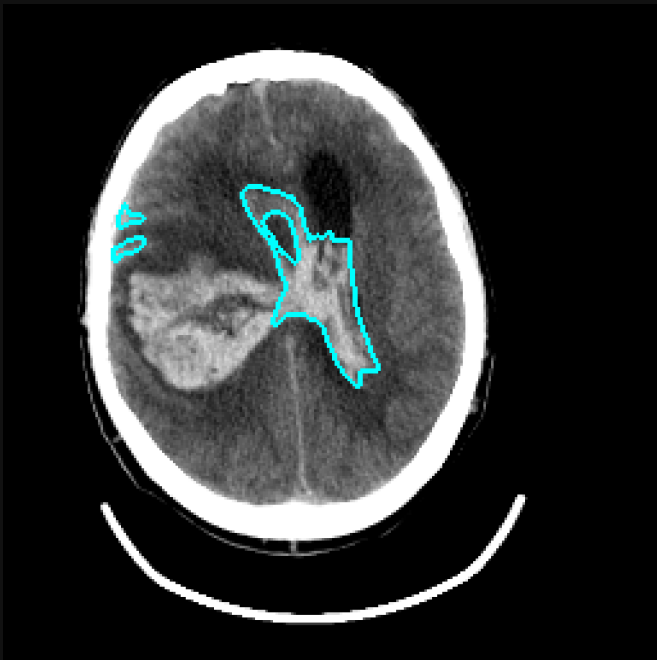

Axial (Center) Eval Composite



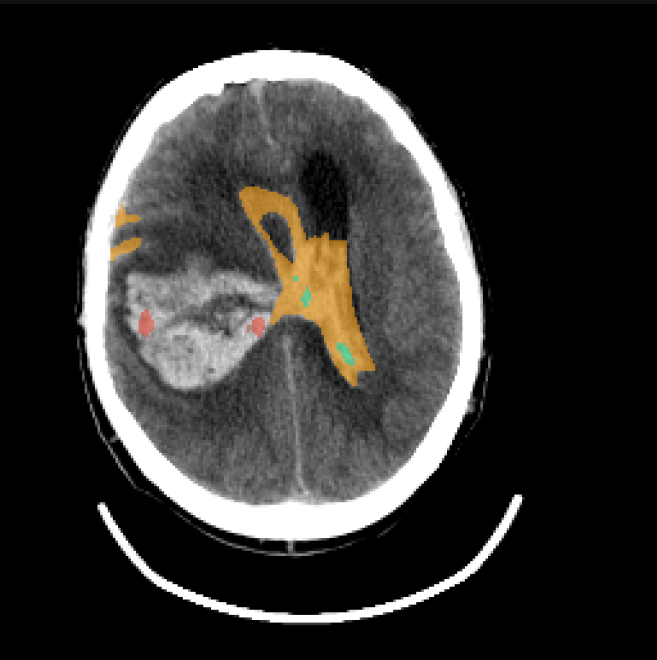

Axial (-3) Image



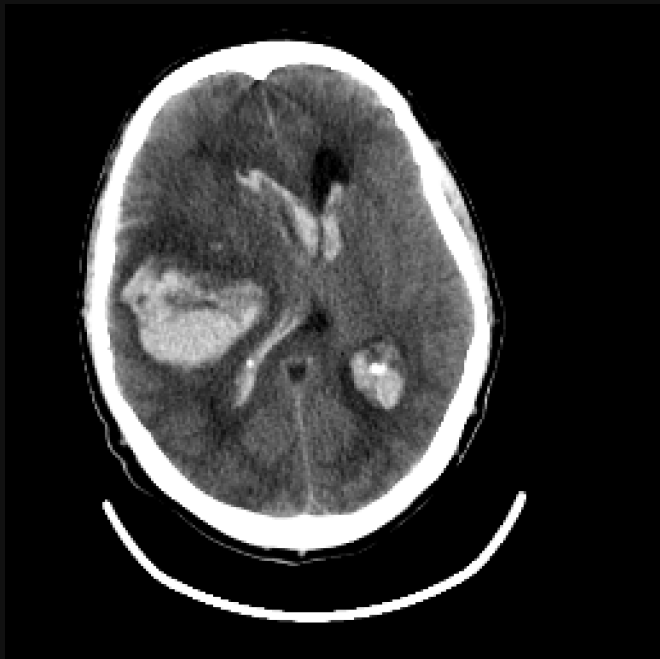

Axial (-3) Ground Truth



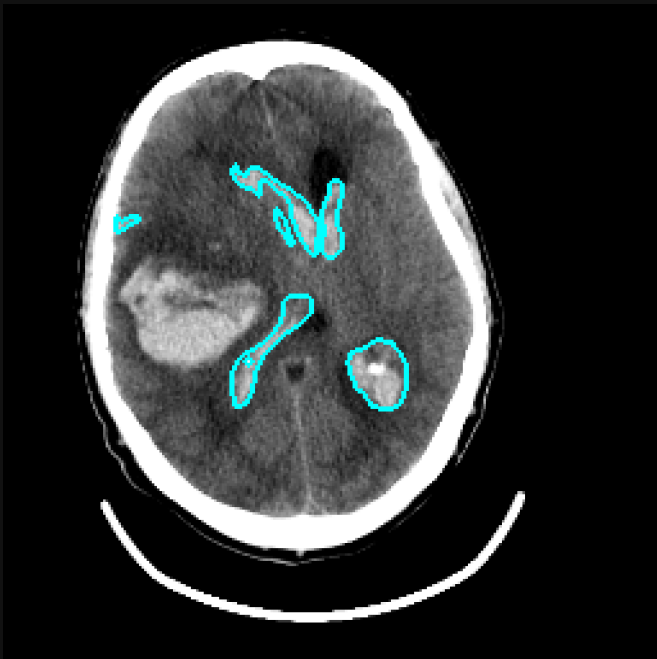

Axial (-3) Eval Composite

