Axial (+3) Image



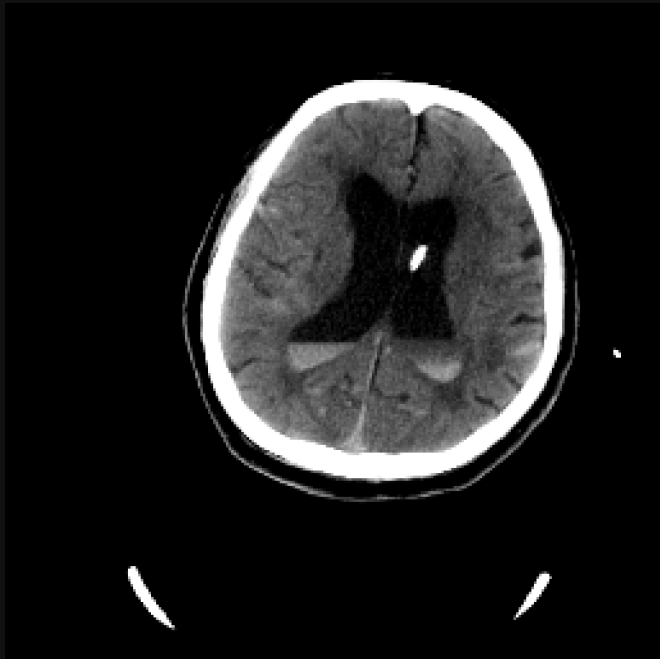

Axial (+3) Ground Truth



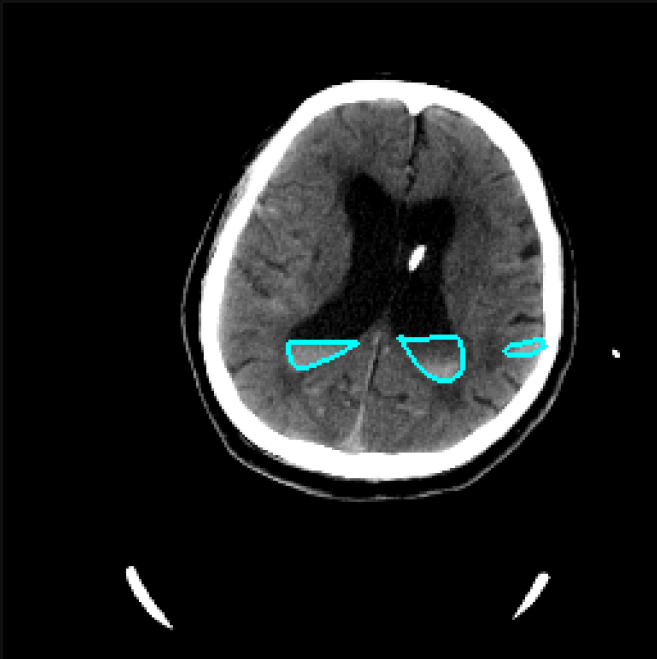

Axial (+3) Eval Composite



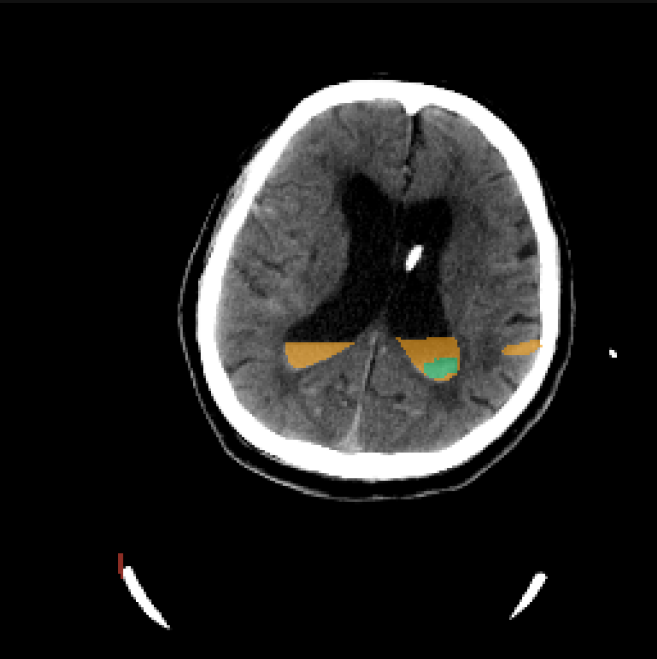

Patient: BHSD_0027
Dice: 0.2649 | IoU: 0.1527
Prec: 0.3115 | Rec: 0.2304 | Spec: 0.9993
TP:1253 FP:2769 FN:4185 TN:4186097

GT Vol: 26.66 mL | Pred Vol: 19.72 mL
RVD: -26.0%
HD95: 93.87 mm | ASSD: 24.77 mm

Lesions GT/Pred: 8/6
Lesion Sens/Prec: 0.25/0.33

Optimal Thresh: 0.30 (Dice 0.2693)

Diagnosis:
Severe under-segmentation; missed significant hemorrhage volume.
Multi-focal case: missed 6 of 8 distinct hemorrhage foci entirely, despite
detrimental false overlap on the detected ones. Boundary distance is
large (HD95=93.9mm), indicating localized regions of substantial
disagreement even where bulk overlap looks fine.

Legend:
True Positive
False Positive
False Negative
Ground Truth

Axial (Center) Image



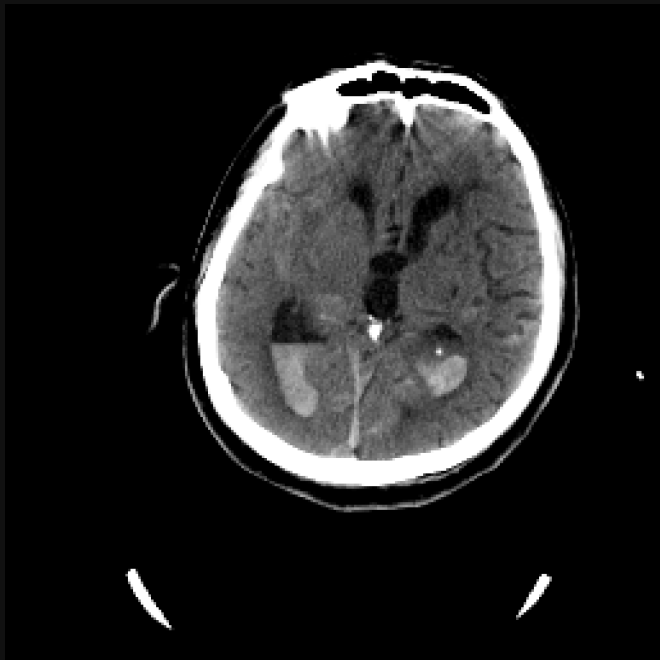

Axial (Center) Ground Truth



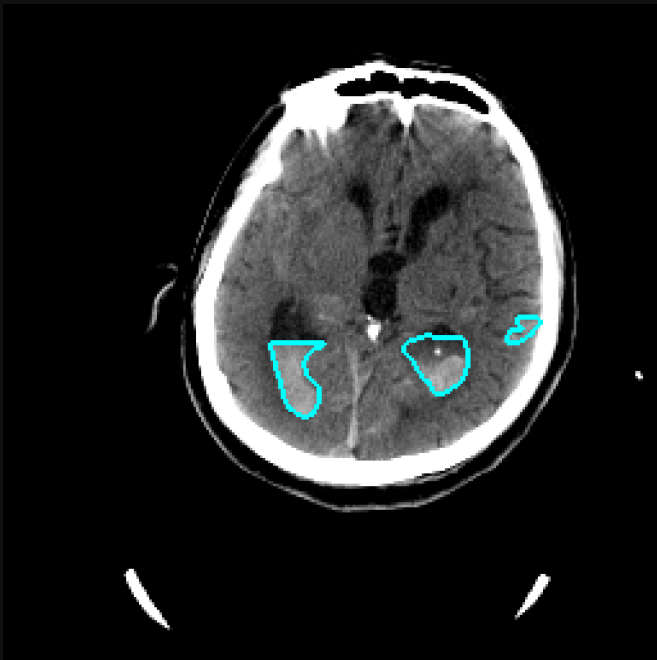

Axial (Center) Eval Composite



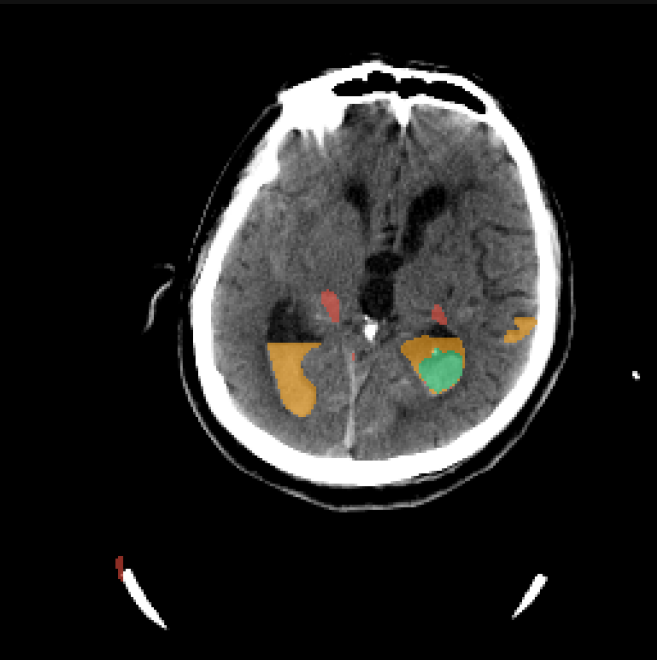

Axial (-3) Image



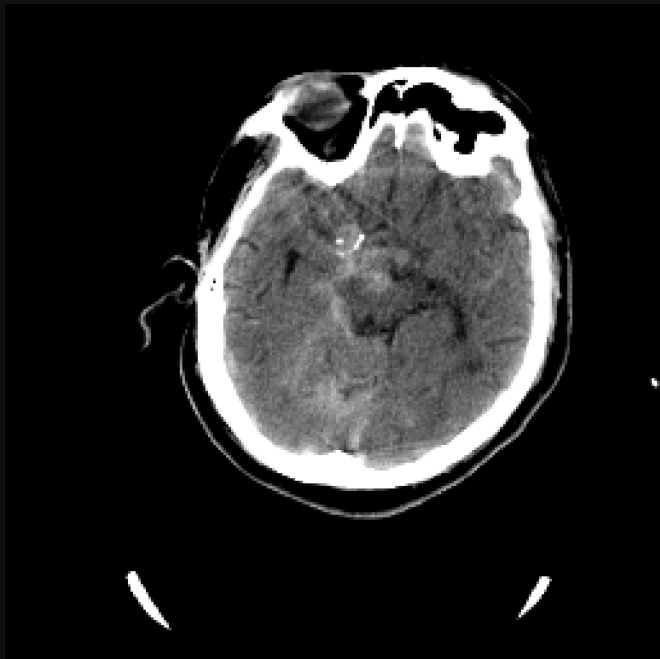

Axial (-3) Ground Truth



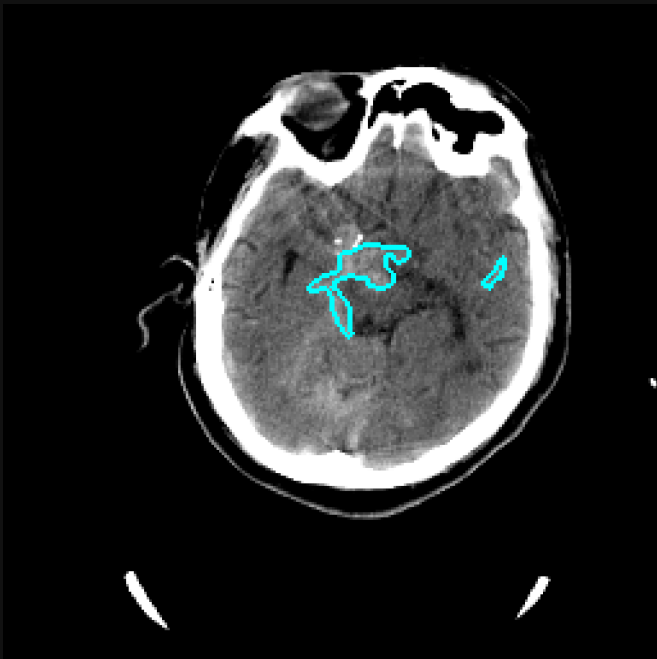

Axial (-3) Eval Composite

