Axial (+3) Image



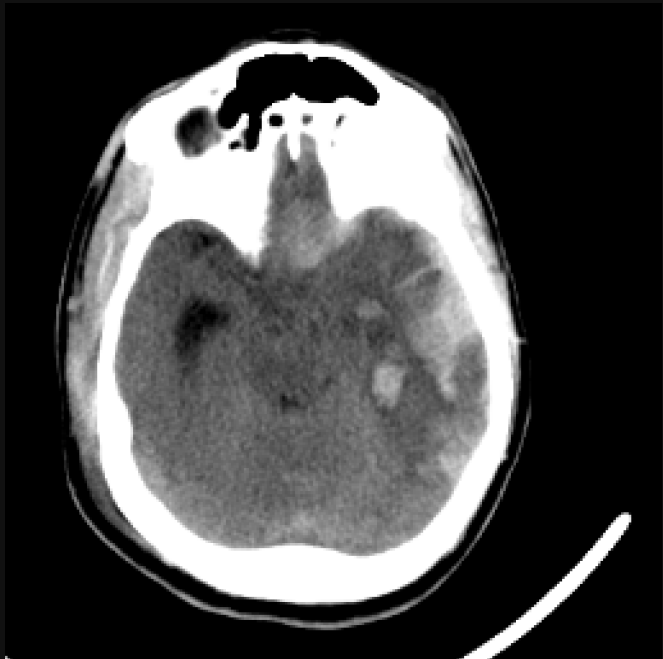

Axial (+3) Ground Truth



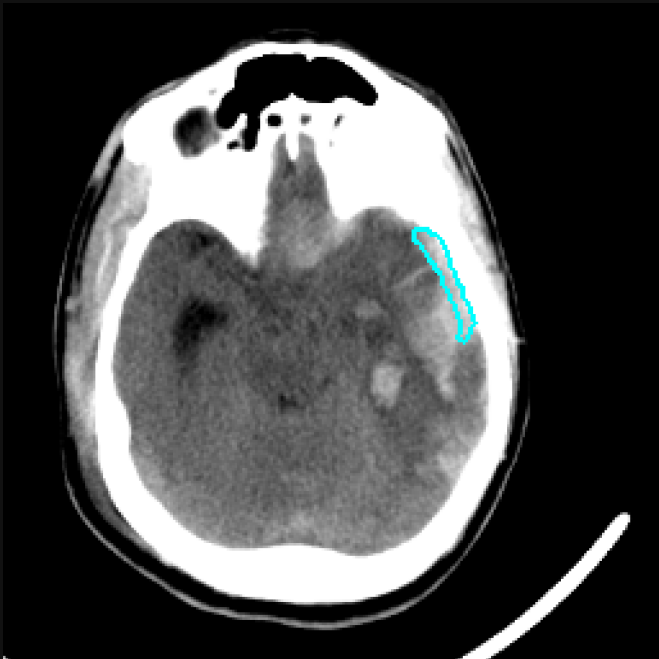

Axial (+3) Eval Composite



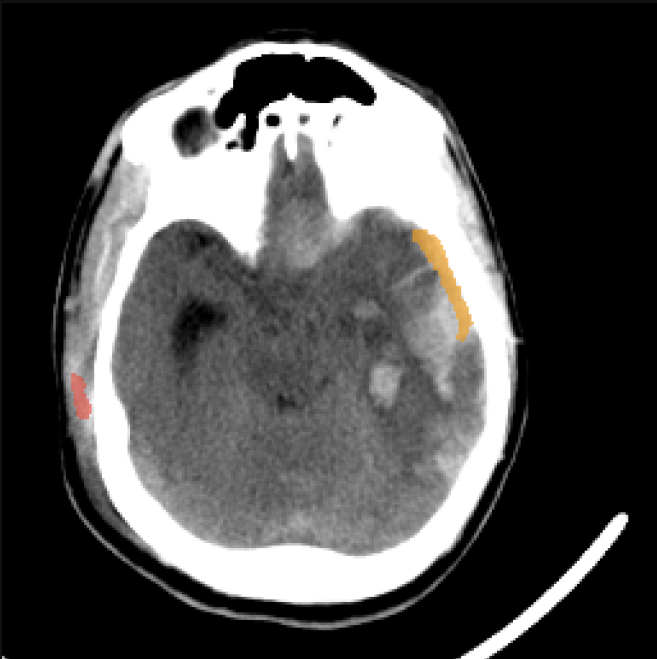

Patient: BHSD\_0028  
Dice: 0.0000 | IoU: 0.0000  
Prec: 0.0000 | Rec: 0.0000 | Spec: 0.9998  
TP:0 FP:967 FN:4907 TN:4188430

GT Vol: 16.35 mL | Pred Vol: 3.22 mL  
RVD: -80.3%  
HD95: 59.51 mm | ASSD: 34.99 mm

Lesions GT/Pred: 21/6  
Lesion Sens/Prec: 0.00/0.00

Optimal Thresh: 0.30 (Dice 0.0000)

Diagnosis:  
Severe under-segmentation; missed significant hemorrhage volume.  
Multi-focal case: missed 21 of 21 distinct hemorrhage foci entirely, despite  
countable pixel overlap on the detected ones. Boundary distance is large  
(HD95=59.5mm), indicating localized regions of substantial disagreement  
even where bulk overlap looks fine.

Legend:  
True Positive  
False Negative  
Ground Truth

Axial (Center) Image



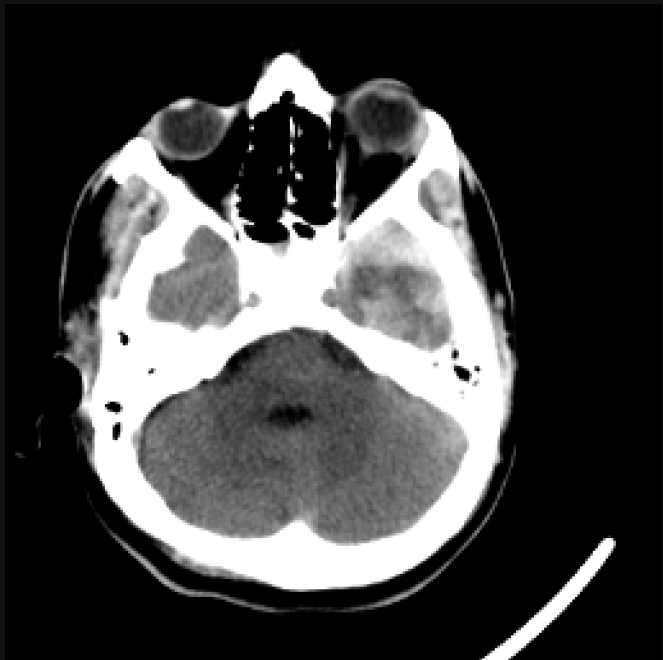

Axial (Center) Ground Truth



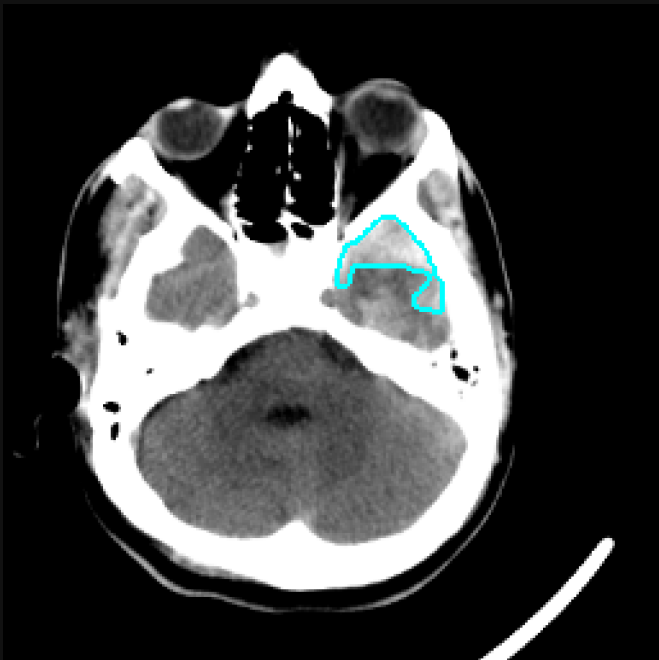

Axial (Center) Eval Composite



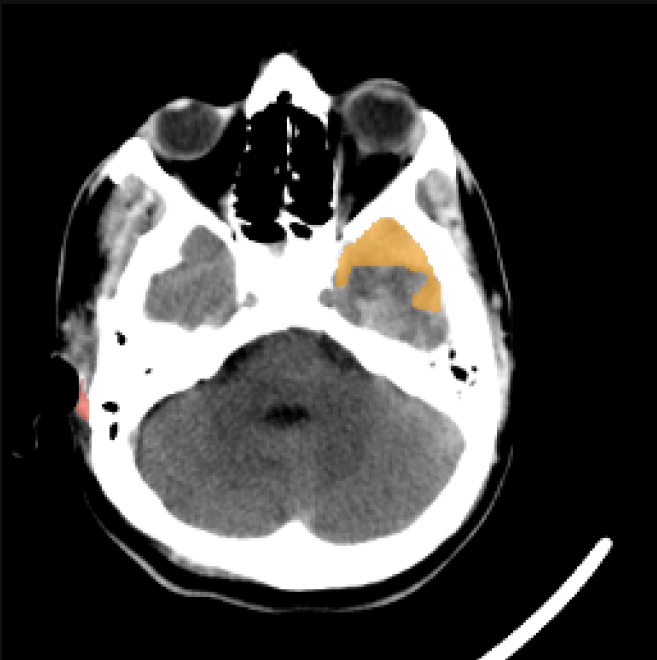

Axial (-3) Image



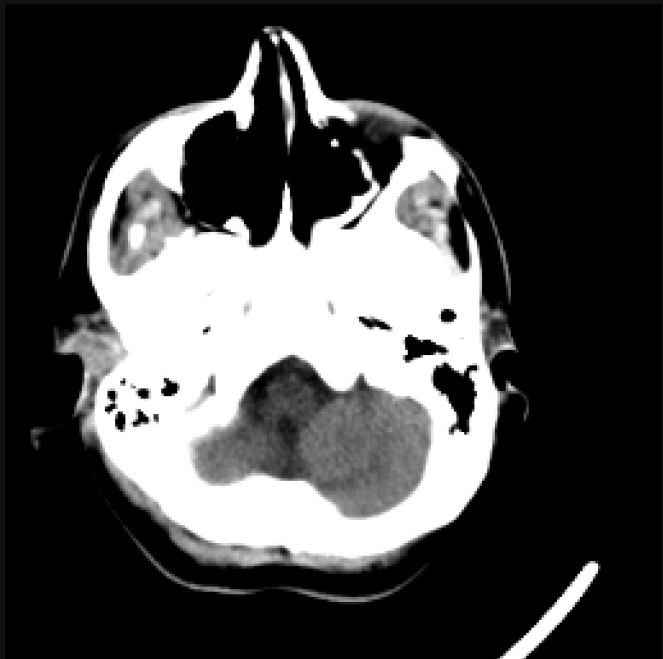

Axial (-3) Ground Truth



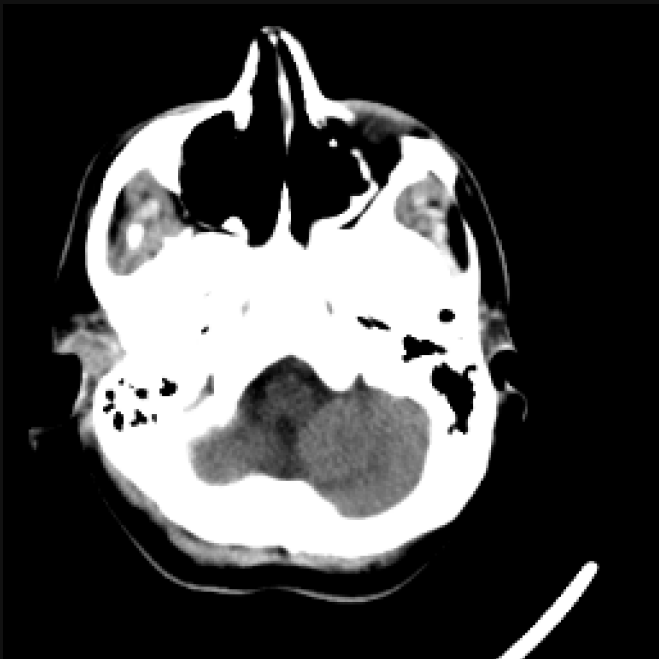

Axial (-3) Eval Composite

