Axial (+3) Image



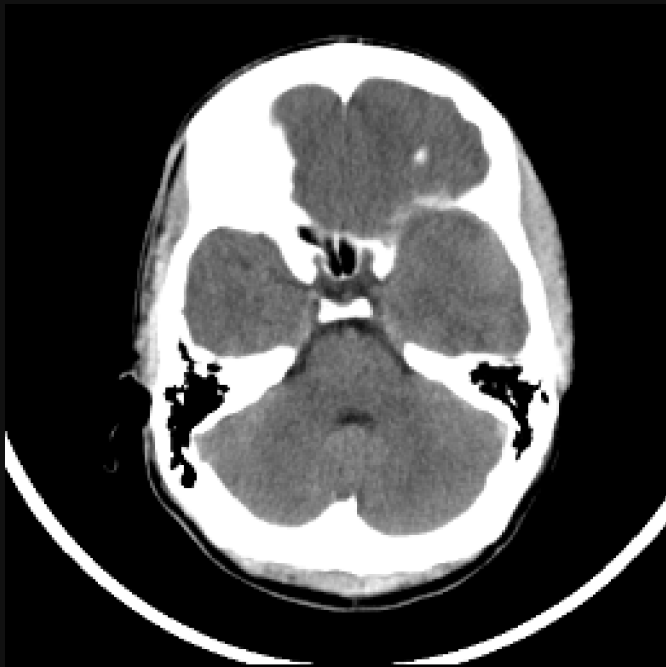

Axial (+3) Ground Truth



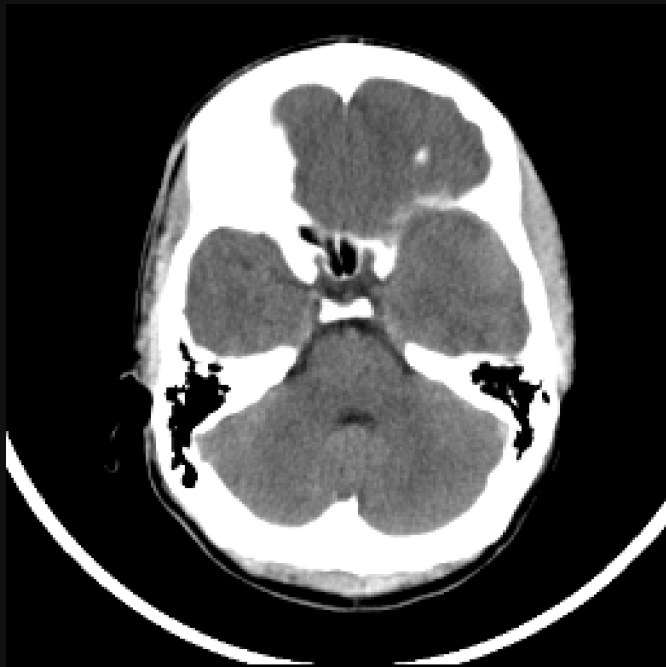

Axial (+3) Eval Composite



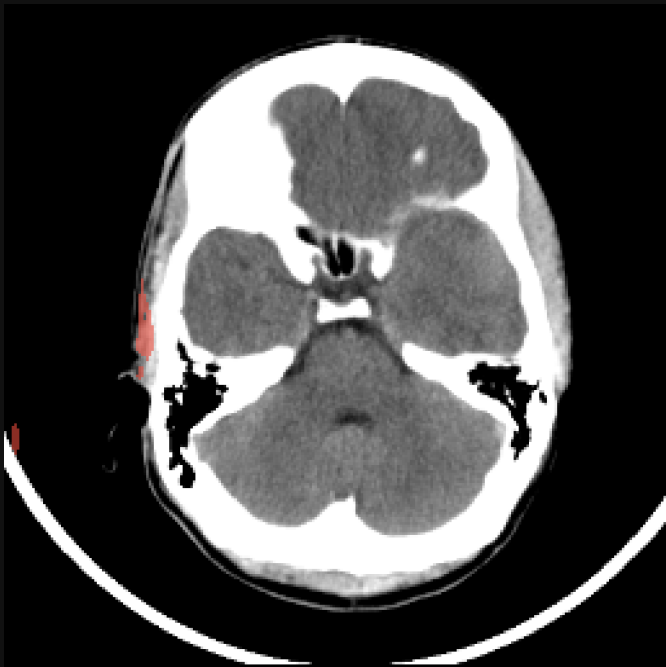

Patient: BHSD_0029
Dice: 0.0000 | IoU: 0.0000
Prec: 0.0000 | Rec: 0.0000 | Spec: 0.9992
TP:0 FP:3159 FN:2782 TN:4188363

GT Vol: 10.94 mL | Pred Vol: 12.42 mL
RVD: +13.6%
HD95: 179.38 mm | ASSD: 128.09 mm

Lesions GT/Pred: 1/2
Lesion Sens/Prec: 0.00/0.00

Optimal Thresh: 0.30 (Dice 0.0000)

Diagnosis:
Severe over-segmentation; spurious false-positive clusters present.
Boundary distance is large (HD95=179.4mm), indicating localized regions of poor boundary agreement even where bulk overlap looks fine.

False Positive

False Negative

Ground Truth

Axial (Center) Image



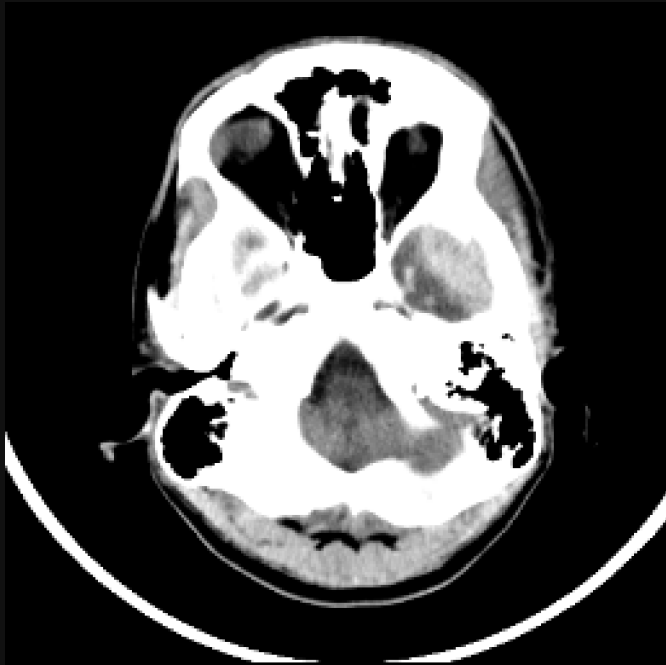

Axial (Center) Ground Truth



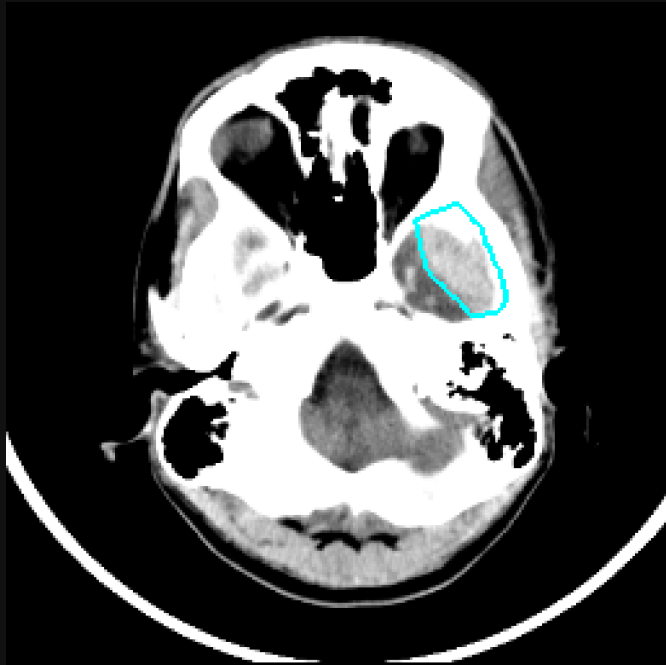

Axial (Center) Eval Composite



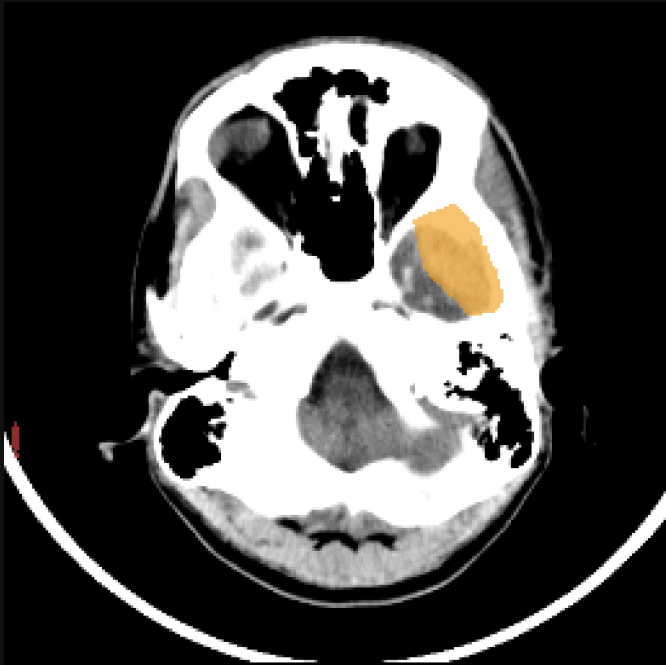

Axial (-3) Image



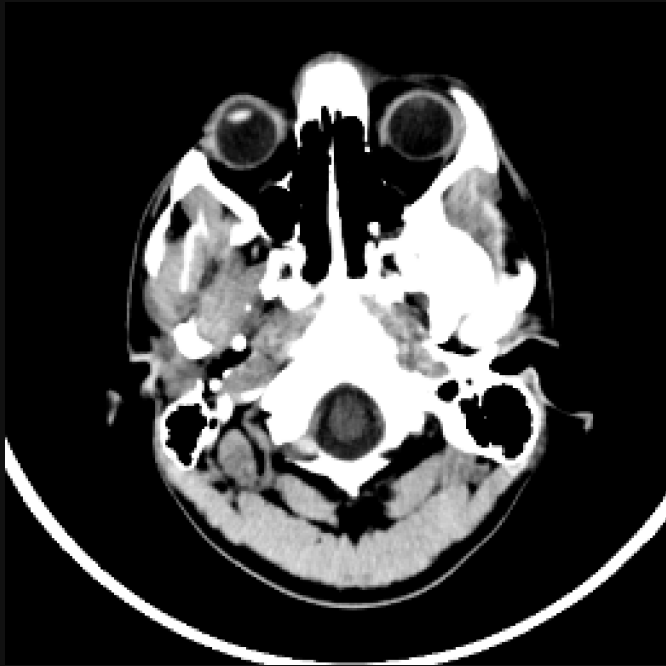

Axial (-3) Ground Truth



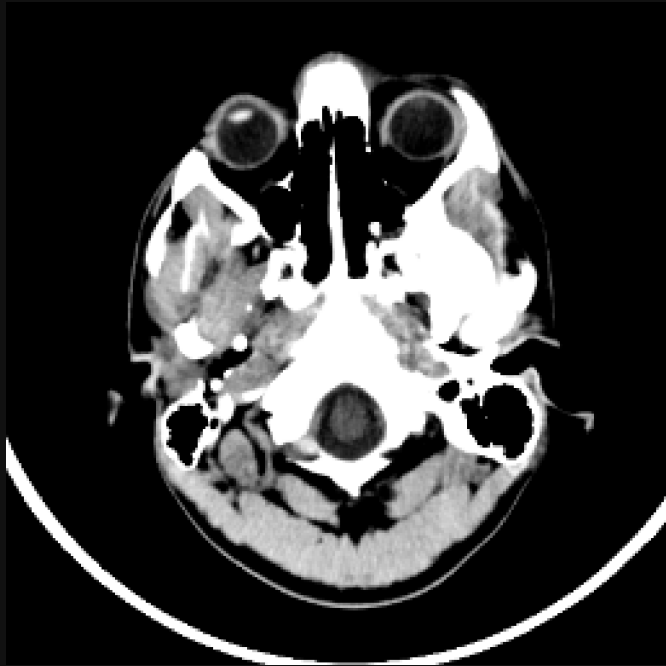

Axial (-3) Eval Composite

